Original Article Long-lasting complete response to imatinib in a patient with systemic mastocytosis exhibiting wild type *KIT*

Peter Valent^{1,2}, Sabine Cerny-Reiterer^{1,2}, Gregor Hoermann³, Wolfgang R Sperr^{1,2}, Leonhard Müllauer⁴, Christine Mannhalter³, Hubert Pehamberger^{2,5}

¹Department of Internal Medicine I, Division of Hematology & Hemostaseology, Medical University of Vienna, Austria; ²Ludwig Boltzmann Cluster Oncology, Medical University of Vienna, Austria; ³Department of Laboratory Medicine, Medical University of Vienna, Austria; ⁴Department of Clinical Pathology, Medical University of Vienna, Austria; ⁵Department of Dermatology, Medical University of Vienna, Austria

Received August 18, 2014; Accepted October 10, 2014; Epub December 15, 2014; Published December 30, 2014

Abstract: Systemic mastocytosis (SM) is a hematopoietic disorder characterized by abnormal expansion of mast cells (MCs) in visceral organs. The skin is involved in most cases. In adult patients the transforming *KIT* mutation D816V is usually present and confers resistance against imatinib. Therefore, imatinib is not recommended for patients with *KIT* D816V+ SM. Nonetheless, imatinib may work in patients with SM lacking *KIT* D816V. However, little is known about long-term efficacy and safety of this drug in SM. We report on a 62-year-old female patient with indolent SM (ISM) who suffered from severe debilitating skin involvement despite therapy with anti-mediator-type drugs, psoralen and ultraviolet-A-radiation. Although multifocal MC infiltrates were detected in the bone marrow by immunohistochemistry, no *KIT* mutation was found by sequencing analysis. In 2003, treatment with imatinib (induction, 400 mg/day; maintenance, 200 mg/day) was initiated. During therapy, skin lesions have disappeared and the tryptase level is within normal range. This case-study confirms the long-term efficacy and safety of imatinib in patients with SM lacking activating *KIT* mutations. Imatinib should be considered in select cases of SM in whom MCs exhibit wild-type *KIT*.

Keywords: Mastocytosis, tryptase, KIT D816V, imatinib, long-term efficacy, drug safety

Introduction

Systemic mastocytosis (SM) is a heterogeneous group of hematopoietic disorders characterized by uncontrolled growth and expansion of neoplastic mast cells (MCs) in various organ systems, including the bone marrow (BM), skin, liver, spleen, and the gastrointestinal tract [1-4]. Based on the clinical course, organ involvement and signs of SM-related organ damage, indolent and advanced forms of the disease can be differentiated [1-4]. The consensus classification of the World Health Organization (WHO) discriminates between indolent SM (ISM), smouldering SM (SSM), aggressive SM (ASM), SM with an associated clonal hematologic non-MC-lineage disease (SM-AHNMD) and MC leukemia (MCL) [5-8]. In most adult patients with ISM, skin involvement is found and neoplastic cells display the transforming *KIT* mutation D816V [1-8]. Despite the presence of this oncogenic mutation, patients with ISM exhibit a normal or 'near-normal' life expectancy [9-11].

However, patients with ISM often suffer from severe mediator-related symptoms, a co-existing allergy or osteopathy [12-17]. In addition, patients with ISM experience cosmetic problems; and they may also suffer from the overwhelming skin involvement that may cause secondary problems such as local infections, blistering or even systemic adverse reactions [18-20]. In most patients, the trunk and the extremities are affected, whereas facial involvement is less frequently seen.

Treatment of ISM is usually based on 'antimediator-type' drugs and 'MC-stabilizing' agents [2-4, 12, 14, 19]. In patients with recurrent

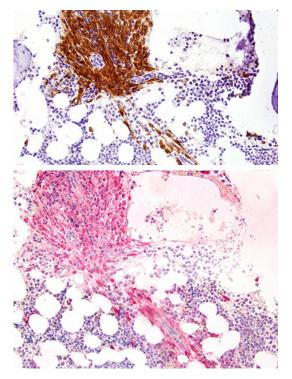

Figure 1. Immunohistochemical detection of neoplastic mast cells in the patient's bone marrow (BM). BM sections were examined by indirect immunohistochemistry using an antibody against KIT (upper panel) and against tryptase (lower panel). Original magnification x 60. Note the presence of multifocal, perivascular accumulations of mast cells which is a pathognomonic feature and major criterion of systemic mastocytosis (SM).

extensive, mediator-related symptoms, glucocorticosteroids, immunotherapy or interferonalpha may be considered [2-4, 12, 21-24]. Unfortunately, most of these therapies have substantial side effects. More recently, patients with ISM have also been treated with KITtargeting tyrosine kinase inhibitors (TKIs). However, the KIT mutation D816V confers resistance against imatinib [25, 26]. Therefore, imatinib is not recommended for the treatment of ISM patients in whom a KIT mutation at codon 816 has been detected. Nevertheless. several reports have described that imatinib can induce clinical and even hematologic responses in SM patients in whom no KIT mutation at codon 816 is detectable. In several of these 'imatinib-responsive' patients, neoplastic MCs exhibit a mutation in another codon of KIT [27-30], and in some of these patients, major responses to imatinib have been described. Currently, however, little is known about long-term efficacy and safety of imatinib in these patients.

In the present study, we report on an ISM patient who suffered from severe treatmentresistant skin involvement, including debilitating facial lesions. In this unusual form of SM, no *KIT* mutation was found and the disease responded well to imatinib. After 10 years of treatment, the patient is free from any symptoms or side effects and exhibits a continuous complete regression of skin lesions and a normal tryptase level.

Case report and methods

Case report

A 62-year old female patient was referred in May 2003 because of mastocytosis with progressive skin lesions. She had been suffering from a generalized, maculopapular pigmentexanthema since 1980. Unlike in other patients with mastocytosis, the exanthema did not spare the facial skin. In 1991, a skin biopsy (histology) confirmed the diagnosis of mastocytosis (in the skin). In 1993, a BM examination was performed. However, no definitive signs of SM were detected and the final diagnosis of cutaneous mastocytosis, subtype urticaria pigmentosa (UP), was established. Because of skin symptoms (pruritus, erythema, edema) she was treated with psoralen and UVA radiation (PUVA) in 1986. PUVA therapy was repeated several times during the following years. In 1992 and 1993, she received interferon-alpha and glucocorticosteroids. In addition, she received anti-mediator-type drugs, including histamine receptor blockers. However, despite therapy, skin symptoms persisted and the skin lesions progressed in size and number. At admission in 2003, more than 80% of the total skin surface was affected, including not only the trunk, extremities and abdomen, but also the head and face (Figure 1). Unexpectedly, she did not suffer from systemic mediator-related symptoms. In addition, no lymphadenopathy or splenomegaly was found. Also, no allergy and no other relevant comorbidities were detected. In May 2003 BM examinations were repeated and revealed the diagnosis SM. The serum tryptase level amounted to 25.6 ng/ml. Blood counts and differential counts were normal. The sedimentation rate and the C reactive protein (CRP) were slightly elevated. All other laboratory parameters were normal. Based on physical examination, staging and laboratory parameters, the diagnosis ISM was established.

 Table 1. Specification of monoclonal antibodies (mAb) used for immunohistochemistry

	-					
CD/Ag	Clone	Source	Isotype	mAb-Dilution	Retrieval	Provider
CD25/IL-2RA	IL-2R.1	mouse	lgG1	1:50	MW	Santa Cruz
CD30/Ki-1	Ber-H2	mouse	lgG1	1:20	MW	Dako
CD117/KIT	5F306	mouse	lgG1	1:100	MW	Dako
Tryptase	G3	mouse	lgG1	1:100	MW	Cellmarque
Chymase	B7	mouse	lgG1	1:100	Proteinase	Millipore

Abbreviations: CD, cluster of differantiation; IL-2RA, interleukin-2R-alpha; MW, microwave. Providers: Santa Cruz, Santa Cruz (CA, USA); Dako, Glostrup, Denmark; Cellmarque, Rocklin (CA, USA); Millipore, Temecula (CA, USA).

Treatment with imatinib and follow-up examinations

In November 2003, treatment with imatinib, 400 mg/day, was started. In April 2004, the dose of imatinib was reduced to 200 mg/day in order to minimize side effects and long-term risks. The patient was also treated with histamine receptor (HR) blockers, including the HR1 blocker desloratadine and the HR2 blocker ranitidine. Follow-up examinations included physical examination, a detailed inspection and photography of the skin, serum tryptase levels, complete blood counts and serum chemistry.

Immunohistochemistry

Immunohistochemistry was performed on paraffin-embedded and formalin-fixed BM sections obtained from the iliac crest in May 2003 following published protocols [31, 32]. Sections were stained with monoclonal antibodies (mAbs) directed against tryptase, chymase, *KIT*, CD25 and CD30 by indirect immunohistochemistry as reported [31, 32]. A specification of these mAbs is shown in **Table 1**.

Molecular studies

BM and peripheral blood cells were examined for the presence of the *KIT* point mutation D816V by PCR analysis essentially as described [33-36]. In addition, the sequences of all exons of the *KIT* gene were analysed in BM-derived DNA by Sanger sequencing.

Results

Morphologic and histologic findings

The BM smear showed a normocellular marrow with regular distribution of white blood cells and precursor cells, no increase in blast cells, no signs of dysplasia and a MC count of 2%. These MCs exhibited an atypical, spindle-shaped, morphology with oval nuclei and a hypogranulated cytoplasm. The BM histology confirmed the presence of atypical MCs. These MCs were found to form small clusters and aggregates in tryptasestained BM sections, fulfilling the major diagnostic cri-

terion of SM (**Figure 2**). MCs stained positive for tryptase, KIT and CD25 but did not react with an antibody against CD30 (**Table 2**). The infiltration grade with neoplastic MCs was 5%. No signs of an additional myeloproliferative or myelodysplastic BM disorder were found. The serum tryptase in May 2003 was elevated (25.6 ng/ml), confirming the presence of SM. No signs of organomegaly or organ damage caused by the MC infiltrates were found. Based on these findings, the final diagnosis ISM was established.

Molecular findings and sequencing results

As assessed by mutation-specific clamping PCR, BM cells did not express *KIT* mutations in codon 816. We therefore extended our investigations to Sanger sequencing of all *KIT* exons. However, again, no *KIT* mutation was found. We were also unable to detect any other molecular lesions by PCR, including *JAK2* V617F.

Clinical and hematologic response to imatinib

The patient responded well to imatinib. Within the first 6 months, skin lesions decreased in size, and the symptoms (itching, flushing) also improved substantially. In May 2003 the dose of imatinib was reduced to 200 mg/day. After one year, the response was classified as good partial response. At that time, a partial regression of skin lesions was seen (Figure 1). Over the next few years, the patient's condition further improved, and the number of skin lesions further decreased. In addition, the serum tryptase level decreased to normal range (< 15 ng/ml). The patient did not suffer from any side effects. After 10 years of observation, skin lesions have disappeared and the response was classified as major response (MR) with complete regression of skin lesions. Unfor-

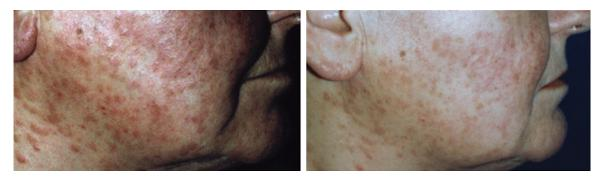

Figure 2. Facial skin lesions in patient with mastocytosis. Facial skin was examined and photographed before treatment with imatinib (left panel) and one year after therapy with imatinib (right panel). The loading dose of imatinib (5 months) was 400 mg/day, and maintenance dose 200 mg/day.

Table 2. Immunophenotype of neoplastic mast						
cells in the patient's bone marrow sections						

		Antigen expression identified in				
Austinaus		The patient's	MCs in patients with			
Antigen	CD	BM MCs	ISM*	ASM*		
IL-2RA	CD25	+	+	+		
Ki-1	CD30	-	-/+	+		
KIT	CD117	+	+	+		
Tryptase	n.c.	+	+	+		
Chymase	n.c.	+/-	+/-	-		

Data were obtained by indirect immunohistochemistry using antibodies directed against various leukocyte (differentiation) antigens. BM, bone marrow; MCs, mast cells; ISM, indolent SM; ASM, aggressive SM; IL-2RA, interleukin-2 receptor alpha chain; n.c., not yet clustered. *Data refer to the published literature.

tunately, however, we were unable to re-examine the BM to confirm a complete hematologic remission (CR).

Discussion

Treatment of mastocytosis usually has to be adjusted to a number of disease-specific and patient-related variables, including the KIT mutation status, presence of signs and symptoms of organ damage, and comorbidities [1-4, 7, 12]. In many cases, prophylactic and symptomatic treatment with anti-mediator-type drugs are sufficient to keep SM-related symptoms under control [3, 12, 19]. In other patients, additional therapy may be required. In those with advanced SM, cytoreductive therapy is often recommended [1-4, 37]. More recently, treatment with KIT-targeting TKI has been proposed [28-30]. However, the KIT mutation D816V confers resistance against imatinib [25, 26]. Thus, imatinib cannot be recommended

for most patients with SM as these patients usually exhibit *KIT* D816V. In this study, we present a case of ISM in whom treatment with imatinib induced a complete disappearance of skin lesions, a complete resolution of all symptoms as well as a decrease in serum tryptase levels to normal range. Sequencing of *KIT* confirmed that in this patient, neoplastic MCs did not exhibit *KIT* D816V. After 10 years of observation, the patient still has a major response without any drug-related side effects. This case confirms the remarkable efficacy and long-term safety of imatinib in such patients.

The diagnosis of SM is based on major and minor SM criteria. The major criterion relates to the multifocal cluster-formation of MCs in BM sections [5-8, 38]. Minor SM criteria include morphologic atypias of MCs, expression of CD2 and CD25, and expression of an activating KIT mutation in codon 816 [5-9]. In our patient, the major SM criterion as well as all minor SM criteria were met, and no signs of advanced SM were found, so that the final diagnosis of ISM was established. In this regard it is noteworthy that the massive local infiltration of the skin by atypical MCs does not qualify as criterion of advanced SM. Rather the skin lesions are more frequently detectable in ISM whereas in patients with advanced SM, such as ASM or MCL, skin lesions are often absent [5-8].

Skin involvement in SM can manifest in various clinical and morphologic patterns, ranging from small-sized flat lesions without any symptoms to nodular or plaque forms, accompanied by massive clinical symptoms, such as flushing, itching or blistering [18-20, 38, 39]. In most SM patients, the exanthema spreads over the trunk and extremities, but (typically) spares the face. In our patient, massive skin involvement with accompanying clinical symptoms was recorded. Despite therapy with anti-mediator-type drugs and interferon-alpha, skin lesions not only persisted but increased in number and size over time and caused progressive symptoms. A remarkable aspect was that the mastocytosis lesions were even detectable and prominent in the facial skin. Whether this unusual distribution is related to a certain molecular pattern or mutation in critical target genes remains unknown.

In most patients with SM, the activating KIT mutation D816V is detected in neoplastic cells [4-6, 33-36, 40]. Even in patients with a low burden of MCs, these cells usually display KIT D816V. In our patient, we were not able to detect a KIT mutation at codon 816 by using a highly sensitive PCR (detection level: 1 mutated cell out of 1,000 normal cells) [36]. Therefore, sequencing of the entire exon-sequence of KIT was performed using cells derived from BM sections. However, again, no activating mutation in KIT was detected which fits well with the very good response to imatinib seen in this patient. In fact, it has been described that wild type KIT and a few known KIT mutant-forms are sensitive to imatinib [4, 25, 27]. An alternative explanation for the good response would be that neoplastic cells exhibited an imatinibresponsive KIT mutant that was not detected in the BM samples because of the small size of the clone and the relatively low sensitivity of the Sanger sequencing method.

Besides imatinib, a number of different KIT inhibitors have been developed, including dasatinib and midostaurin (PKC412). The disadvantage of imatinib is that the recurrent KIT mutation D816V confers resistance [25, 26]. The advantage of imatinib is its well-documented long-term safety recorded in patients with chronic myeloid leukemia (CML). The advantage of midostaurin and dasatinib is that the D816V-mutated form of KIT is sensitive against both drugs [26, 41, 42]. However, both drugs have side effects, and only limited data concerning the long-term safety of these agents are available. Especially dasatinib may cause problems, such as recurrent pleural effusion. Therefore, it seems clear that for patients in whom the disease is aggressive and no mutation in codon 816 of KIT is found, imatinib is the preferred kinase blocker. By contrast, in patients with advanced SM exhibiting *KIT* D816V, midostaurin is a preferred agent as cells are resistant against imatinib.

So far, only a very few reports on SM patients treated with imatinib have been presented [28-30]. In most of these cases, no long-term observational data were reported. Therefore, it remains unknown whether imatinib can be regarded as an effective and safe drug in all patients with SM, especially when administered on a life-long basis. The long-term efficacy of imatinib was nicely demonstrated in our patient with ISM which can be explained by the absence of resistance-mediating KIT mutations. However, it was also very important to learn that imatinib did not produce any clinically relevant side effects after an observation period of 10 years. These observations support the use of imatinib in these patients.

As mentioned above imatinib was found to exert major clinical effects in our patient with SM. Based on established response-criteria [42] the response in our patient was classified as a major clinical response with complete regression of all SM-related findings and symptoms. In addition, we found that the serum tryptase level returned to normal range and the skin lesions regressed. Therefore, it seems likely that the drug also produced a complete hematologic remission (CR) in our patient. However, unfortunately, we were unable to proof a CR because we were unable to take a second BM biopsy. From serum tryptase levels it seems even likely that most neoplastic and also many normal MCs were depleted by the long-term treatment with imatinib.

In summary, we show that long-term treatment with imatinib in SM patients with wild type *KIT* is an effective and probably safe approach that can be recommended for certain cases with otherwise resistant disease requiring anti-SM therapy.

Acknowledgements

This study was supported by the Austrian National Science Fund (FWF), grant #SFB-F4704-B20.

Disclosure of conflict of interest

P.V. is a consultant in a global Novartis trial examining the effects of PKC412 (midostaurin) in advanced mastocytosis. P.V. received a

research grant from Novartis and a research grant from The Mastocytosis Society.

Abbreviations

AHNMD, associated hematologic non-mast cell lineage disease; ASM, aggressive systemic mastocytosis; CM, cutaneous mastocytosis; ISM, indolent systemic mastocytosis; MC, mast cell; SM, systemic mastocytosis; SSM, smoldering systemic mastocytosis; TKI, tyrosine kinase inhibitor; WHO, World Health Organization.

Address correspondence to: Dr. Peter Valent, Department of Medicine I, Division of Hematology & Hemostaseology, Medical University of Vienna, Währinger Gürtel 18-20, A-1090 Vienna, Austria. Tel: 43 1 40400 60850; Fax: 43 1 40400 40300; E-mail: peter.valent@meduniwien.ac.at

References

- [1] Valent P, Akin C, Sperr WR, Horny HP, Arock M, Lechner K, Bennett JM, Metcalfe DD. Diagnosis and treatment of systemic mastocytosis: state of the art. Br J Haematol 2003; 122: 695-717.
- [2] Akin C and Metcalfe DD. Systemic mastocytosis. Annu Rev Med 2004; 55: 419-432.
- [3] Valent P, Sperr WR, Schwartz LB and Horny HP. Diagnosis and classification of mast cell proliferative disorders: delineation from immunologic diseases and non-mast cell hematopoietic neoplasms. J Allergy Clin Immunol 2004; 114: 3-11.
- [4] Arock M and Valent P. Pathogenesis, classification and treatment of mastocytosis: state of the art in 2010 and future perspectives. Expert Rev Hematol 2010; 3: 497-516.
- [5] Valent P, Horny HP, Escribano L, Longley BJ, Li CY, Schwartz LB, Marone G, Nuñez R, Akin C, Sotlar K, Sperr WR, Wolff K, Brunning RD, Parwaresch RM, Austen KF, Lennert K, Metcalfe DD, Vardiman JW and Bennett JM. Diagnostic criteria and classification of mastocytosis: a consensus proposal. Leuk Res 2001; 25: 603-625.
- [6] Valent P, Horny HP, Li CY, Longley JB, Metcalfe DD, Parwaresch RM, Bennett JM. Mastocytosis. World Health Organization (WHO) Classification of Tumours of Haematopoietic and Lymphoid Tissues. eds: Jaffe ES, Harris NL, Stein H, Vardiman JW. Lyon, France: IARC Press; 2001. pp. 291-302.
- [7] Valent P, Akin C, Sperr WR, Horny HP and Metcalfe DD. Mast cell proliferative disorders: current view on variants recognized by the World Health Organization. Hematol Oncol Clin North Am 2003; 17: 1227-1241.
- [8] Horny HP, Akin C, Metcalfe DD, Bain BJ, Akin C, Escribano L, Valent P, Bain B. Mastocytosis

(mast cell disease). In: World Health Organization (WHO) Classification of Tumours. Pathology & Genetics. Tumours of Haematopoietic and Lymphoid Tissues. eds: Swerdlow SH, Campo E, Harris NL, Jaffe ES, Pileri SA, Stein H, Thiele J, Vardiman JW. Lyon, France: IARC Press; 2008. pp. 54-63.

- [9] Sperr WR, Escribano L, Jordan JH, Schernthaner GH, Kundi M, Horny HP and Valent P. Morphologic properties of neoplastic mast cells: delineation of stages of maturation and implication for cytological grading of mastocytosis. Leuk Res 2001; 25: 529-536.
- [10] Lim KH, Tefferi A, Lasho TL, Finke C, Patnaik M, Butterfield JH, McClure RF, Li CY and Pardanani A. Systemic mastocytosis in 342 consecutive adults: survival studies and prognostic factors. Blood 2009; 113: 5727-5736.
- [11] Pardanani A, Lim KH, Lasho TL, Finke CM, McClure RF, Li CY, McClure RF, Li CY and Tefferi A. WHO subvariants of indolent mastocytosis: clinical details and prognostic evaluation in 159 consecutive adults. Blood 2010; 115: 150-151.
- [12] Escribano L, Akin C, Castells M, Orfao A and Metcalfe DD. Mastocytosis: current concepts in diagnosis and treatment. Ann Hematol 2002; 81: 677-690.
- [13] Akin C, Valent P and Metcalfe DD. Mast cell activation syndrome: Proposed diagnostic criteria. J Allergy Clin Immunol 2010; 126: 1099-1104, e4.
- [14] Bonadonna P, Zanotti R, Müller U. Mastocytosis and insect venom allergy. Curr Opin Allergy Clin Immunol 2010; 10: 347-353.
- [15] Brockow K, Metcalfe DD. Mastocytosis. Chem Immunol Allergy 2010; 95: 110-124.
- [16] Barete S, Assous N, de Gennes C, Grandpeix C, Feger F, Palmerini F, Dubreuil P, Arock M, Roux C, Launay JM, Fraitag S, Canioni D, Billemont B, Suarez F, Lanternier F, Lortholary O, Hermine O, Francès C. Systemic mastocytosis and bone involvement in a cohort of 75 patients. Ann Rheum Dis 2010; 69: 1838-1841.
- [17] van der Veer E, van der Goot W, de Monchy JG, Kluin-Nelemans HC, van Doormaal JJ. High prevalence of fractures and osteoporosis in patients with indolent systemic mastocytosis. Allergy 2012; 67: 431-438.
- [18] Hartmann K, Henz BM. Cutaneous mastocytosis - clinical heterogeneity. Int Arch Allergy Immunol 2002; 127: 143-146.
- [19] Castells M, Metcalfe DD, Escribano L. Diagnosis and treatment of cutaneous mastocytosis in children: practical recommendations. Am J Clin Dermatol 2011; 12: 259-270.
- [20] Barnes M, Van L, DeLong L, Lawley LP. Severity of cutaneous findings predict the presence of systemic symptoms in pediatric maculopapular cutaneous mastocytosis. Pediatr Dermatol 2014; 31: 271-275.

- [21] Casassus P, Caillat-Vigneron N, Martin A, Simon J, Gallais V, Beaudry P, Eclache V, Laroche L, Lortholary P, Raphaël M, Guillevin L, Lortholary O. Treatment of adult systemic mastocytosis with interferon-alpha: results of a multicentre phase II trial on 20 patients. Br J Haematol 2002; 119: 1090-1097.
- [22] Niedoszytko M, de Monchy J, van Doormaal JJ, Jassem E, Oude Elberink JN. Mastocytosis and insect venom allergy: diagnosis, safety and efficacy of venom immunotherapy. Allergy 2009; 64: 1237-1245.
- [23] González-de-Olano D, Alvarez-Twose I, Vega A, Orfao A, Escribano L. Venom immunotherapy in patients with mastocytosis and hymenoptera venom anaphylaxis. Immunotherapy 2011; 3: 637-651.
- [24] Ruëff F, Vos B, Oude Elberink J, Bender A, Chatelain R, Dugas-Breit S, Horny HP, Küchenhoff H, Linhardt A, Mastnik S, Sotlar K, Stretz E, Vollrath R, Przybilla B, Flaig M. Predictors of clinical effectiveness of Hymenoptera venom immunotherapy. Clin Exp Allergy 2014; 44: 736-746.
- [25] Akin C, Brockow K, D'Ambrosio C, Kirshenbaum AS, Ma Y, Longley BJ, Metcalfe DD. Effects of tyrosine kinase inhibitor STI571 on human mast cells bearing wild-type or mutated c-kit. Exp Hematol 2003; 31: 686-692.
- [26] Gleixner KV, Mayerhofer M, Aichberger KJ, Derdak S, Sonneck K, Böhm A, Gruze A, Samorapoompichit P, Manley PW, Fabbro D, Pickl WF, Sillaber C, Valent P. PKC412 inhibits in vitro growth of neoplastic human mast cells expressing the D816V-mutated variant of *KIT*: comparison with AMN107, imatinib, and cladribine (2CdA) and evaluation of cooperative drug effects. Blood 2006; 107: 752-759.
- [27] Akin C, Fumo G, Yavuz AS, Lipsky PE, Neckers L, Metcalfe DD. A novel form of mastocytosis associated with a transmembrane c-kit mutation and response to imatinib. Blood 2004; 103: 3222-3225.
- [28] Mital A, Piskorz A, Lewandowski K, Wasąg B, Limon J, Hellmann A. A case of mast cell leukaemia with exon 9 *KIT* mutation and good response to imatinib. Eur J Haematol 2011; 86: 531-535.
- [29] Alvarez-Twose I, González P, Morgado JM, Jara-Acevedo M, Sánchez-Muñoz L, Matito A, Mollejo M, Orfao A, Escribano L. Complete response after imatinib mesylate therapy in a patient with well-differentiated systemic mastocytosis. J Clin Oncol 2012; 30: e126-e129.
- [30] Agarwala MK, George R, Mathews V, Balasubramanian P, Thomas M, Nair S. Role of imatinib in the treatment of pediatric onset in-

dolent systemic mastocytosis: a case report. J Dermatolog Treat 2013; 24: 481-483.

- [31] Horny HP, Sillaber C, Menke D, Kaiserling E, Wehrmann M, Stehberger B, Chott A, Lechner K, Lennert K, Valent P. Diagnostic value of immunostaining for tryptase in patients with mastocytosis. Am J Surg Pathol 1998; 22: 1132-1140.
- [32] Jordan JH, Walchshofer S, Jurecka W, Mosberger I, Sperr WR, Wolff K, Chott A, Bühring HJ, Lechner K, Horny HP, Valent P. Immunohistochemical properties of bone marrow mast cells in systemic mastocytosis: evidence for expression of CD2, CD117/*Kit*, and bcl-x(L). Hum Pathol 2001; 32: 545-552.
- [33] Sotlar K, Escribano L, Landt O, Möhrle S, Herrero S, Torrelo A, Lass U, Horny HP, Bültmann B. One-step detection of c-kit point mutations using peptide nucleic acid-mediated polymerase chain reaction clamping and hybridization probes. Am J Pathol 2003; 162: 737-746.
- [34] Fritsche-Polanz R, Jordan JH, Feix A, Sperr WR, Sunder-Plassmann G, Valent P, Födinger M. Mutation analysis of C-KIT in patients with myelodysplastic syndromes without mastocytosis and cases of systemic mastocytosis. Br J Haematol 2001; 113: 357-364.
- [35] Sotlar K. c-kit mutational analysis in paraffin material. Methods Mol Biol 2013; 999: 59-78.
- [36] Hoermann G, Gleixner KV, Dinu GE, Kundi M, Greiner G, Wimazal F, Hadzijusufovic E, Mitterbauer G, Mannhalter C, Valent P, Sperr WR. The *KIT* D816V allele burden predicts survival in patients with mastocytosis and correlates with the WHO type of the disease. Allergy 2014; 69: 810-813.
- [37] Valent P, Akin C, Sperr WR, Escribano L, Arock M, Horny HP, Bennett JM, Metcalfe DD. Aggressive systemic mastocytosis and related mast cell disorders: current treatment options and proposed response criteria. Leuk Res 2003; 27: 635-641.
- [38] Wolff K, Komar M, Petzelbauer P. Clinical and histopathological aspects of cutaneous mastocytosis. Leuk Res 2001; 25: 519-528.
- [39] Brockow K. Urticaria pigmentosa. Immunol Allergy Clin North Am 2004; 24: 287-316.
- [40] Nagata H, Worobec AS, Oh CK, Chowdhury BA, Tannenbaum S, Suzuki Y, Metcalfe DD. Identification of a point mutation in the catalytic domain of the protooncogene c-kit in peripheral blood mononuclear cells of patients who have mastocytosis with an associated hematologic disorder. Proc Natl Acad Sci U S A 1995; 92: 10560-10564.
- [41] Longley BJ, Tyrrell L, Lu SZ, Ma YS, Langley K, Ding TG, Duffy T, Jacobs P, Tang LH, Modlin I.

Somatic c-KIT activating mutation in urticaria pigmentosa and aggressive mastocytosis: establishment of clonality in a human mast cell neoplasm. Nat Genet 1996; 12: 312-314.

[42] Valent P, Akin C, Escribano L, Födinger M, Hartmann K, Brockow K, Castells M, Sperr WR, Kluin-Nelemans HC, Hamdy NA, Lortholary O, Robyn J, van Doormaal J, Sotlar K, Hauswirth AW, Arock M, Hermine O, Hellmann A, Triggiani M, Niedoszytko M, Schwartz LB, Orfao A, Horny HP and Metcalfe DD. Standards and standardization in mastocytosis: consensus statements on diagnostics, treatment recommendations and response criteria. Eur J Clin Invest 2007; 37: 435-453.