# Case Report Clinical remission of myopathy with MYH2 deficiency after precision medicine-developed rehabilitation: a case report

Nan Chen<sup>1,2,3</sup>, Nan Shen<sup>1</sup>, Yongguo Yu<sup>4</sup>, Chen Chen<sup>5</sup>, Xin Li<sup>1</sup>, Juping Liang<sup>1</sup>, Yuqi Yang<sup>6</sup>, Qing Du<sup>1</sup>

<sup>1</sup>Department of Rehabilitation Medicine, Xinhua Hospital, School of Medicine, Shanghai Jiao Tong University, Shanghai 200092, China; <sup>2</sup>Department of Rehabilitation Medicine, Chongming Branch of Xinhua Hospital, School of Medicine, Shanghai Jiao Tong University, Shanghai 202150, China; <sup>3</sup>Key Laboratory of Exercise and Health Sciences, Ministry of Education, Shanghai University of Sport, Shanghai 200438, China; <sup>4</sup>Department of Pediatric Endocrinology and Genetic Metabolism, Shanghai Institute for Pediatric Research, Xinhua Hospital, School of Medicine, Shanghai Jiao Tong University, Shanghai 200092, China; <sup>5</sup>Shanghai University of Sport, Shanghai 200438, China; <sup>6</sup>School of Nursing and Health Management, Shanghai University of Medicine and Health Sciences, Shanghai 201318, China

Received May 17, 2018; Accepted October 21, 2018; Epub November 15, 2018; Published November 30, 2018

**Abstract:** Here, we describe the case of a motor developmental disorder associated with intellectual disability accompanied by *MYH2* mutations (c.2266G>A and c.4258C>T) in a female child in China. Her initial detailed functional rehabilitation evaluation gauged motor skills, balance, verbal language, and daily living skills. A general therapy plan was then established to enhance balance, muscle strength in the lower extremities, walking, gross and fine motor function, and family education. Clinicians and therapists later modified her rehabilitation regimen after her *MYH2* mutations were identified by adding specific mobility and endurance exercise to the original plan. The clinical remission of myopathy with *MYH2* missense mutations was observed in the patient after this targeted rehabilitation, indicating that precision therapy is very effective for developing a suitable rehabilitation program for patients with unexplained myopathies.

Keywords: MYH2, myopathy, rehabilitation treatment, precision medicine

#### Introduction

The diagnosis and treatment of myopathy has been challenging for clinicians, although recent molecular biological techniques has enabled early and clear diagnosis of myopathy caused by inherited genetic or metabolic factors [1, 2]. However, the effective treatment of this condition remains difficult. Gene therapy and stem cell transplantation have produced breakthroughs in myopathy research, but risks associated with the adeno-associated virus vector and stem cell tumorigenicity have limited the successful applications of these therapeutic approaches in clinical contexts [3, 4]. Presently, rehabilitation therapy is the major option for patients diagnosed with myopathy [5].

Precision medicine is a newly emerging method for treating myopathy that accounts for individ-

ual differences in genes and the environment of each patient. Patients with similar symptoms but different disease etiologies benefit from precision rehabilitation medicine. For example, although muscle intolerance to fatigue is a clinical manifestation of both mitochondrial and muscular dystrophy, the treatment program for each differs because of their distinct genetic causes.

Rare variants in certain genes are associated with myopathy, such as the myosin heavy chain 2 (*MYH2*) gene, which is responsible for myopathy and ophthalmoplegia (OMIM #160740). The gene is expressed in fast-twitch 2A muscle fibers and encodes a myosin heavy chain isoform. *MYH2* mutations can cause varying levels of muscle weakness in different parts of the body and lead to abnormal numbers or size of 2A muscle fibers [6]. *MYH2* mutations can

Rehabilitation Evaluation Content		Rehab	rst ilitation Jation	Pha	er 1 <sup>st</sup> se of ilitation	After Phas Rehabil (Optim	e of litation
Peabody Developmental Motor Scales-2 (PDMS-2)		RS	AE	RS	AE	RS	AE
Gross Motor Quotient (GMQ)	Stationary	36	11	37	14	39	21
	Locomotion	60	10	68	12	93	19
	Object Manipulation	4	12	9	15	19	23
Fine Motor Quotient (FMQ)	Grasping	42	20	43	28	46	40
	Visual-motor Integration	86	20	90	22	101	28
Gross Motor Function Measure (GMFM-66)		Perce	entage	Percentage		Percentage	
	Lying and Rolling	1	00	1	00	10	0
	Sitting	1	00	1	00	10	0
	Crawling and Kneeling	69	.25	Not	test	Not 1	test
	Standing	61	.54	Not	test	Not 1	test
	Walking, Running, and Jumping	52	.78	Not	test	Not 1	test
The Functional Independence Measure for Children (WeeFIM)							
	Self-care Ability	1	.3	-	15	22	2
	Motor Ability		8	-	1	25	5
	Cognitive Ability	1	.1	-	13	18	3
	Total	3	32	3	39	65	5
Huang Zhoming-Han Zhijuan Test (HHT)			0	5	.4	16	.2
Vocabulary Comprehension Test for Children-Revised (VCTC-R)		1	.5		25	50	C

Table 1. Detailed	evaluations of the	natient's initial 1s	<sup>t</sup> phase and 2 <sup>nd</sup>	phase functional status

RS: Raw Score, AE: Age Equivalent.

exhibit either dominant and recessive inheritance and cannot be accurately predicted based solely on a patient's family medical history [7]. Morphological and molecular genetic analysis are required to accurately diagnose this disease. To date, only a few studies have focused on the treatment strategy for abnormal symptoms in patients with MYH2 mutations, and no guidelines are available to clinicians for specifically addressing different mutations. In the current study, we report the successful use of precision rehabilitation medicine in a patient with two MYH2 missense mutations. Individualized comprehensive rehabilitation training approaches can significantly help patients in various ways, including alleviating symptoms, increasing independent living capacity, and improving quality of life.

#### Case report

#### Case description

A 35-month-old Chinese female who presented with gross and fine motor developmental disorders associated with intellectual disability was admitted to our rehabilitation department at Xin Hua Hospital Affiliated to Shanghai Jiao Tong University School of Medicine. Further investigation of her medical history revealed that the patient's mother had developed diabetes during the pregnancy and that the patient exhibited intrauterine growth retardation at 30 weeks gestation. The patient showed no evidence of disease prior to the above clinical observations. After presentation, she was initially diagnosed with developmental retardation with suspicion of cerebral palsy and was advised to undergo further rehabilitation evaluation. In addition, there was no family history of neurodevelopmental disorders and motor developmental disorders.

# Rehabilitation evaluation

On admission, a physical examination of this patient revealed decreased muscle strength (grade IV) and muscle tone for the lower limbs and facial muscles, grade III sitting balance, grade II standing balance, poor one-legged standing balance, and unstable walking. The Gesell intelligence developmental test showed intellectual disability. In addition, a detailed functional rehabilitation evaluation of the patient revealed that her gross and fine motor skills, balance, verbal language, and daily living

Type of Training	Approaches
Endurance Exercise (Optimized)	Exercise on a stationary bicycle for 15 minutes at moderate intensity, twice per day, 3 days/week. The training time can be gradually increased to 30 minutes per session.
Eye Movement Exercise (Optimized)	Move eyes in different directions to track a moving ball in the therapist's hand.
Ambulation Exercise (Optimized)	Sit-to-stand training; stand-to-sit training; squat-to-stand training; walking activities, such as walking forward and backward and turning around an obstacle; and stair activity training, such as climbing stairs with various step heights.
Balance Exercise (Original)	Weight shifting; single-leg supporting training; and balance plate training, such as playing ball with a therapist with both legs standing on a balance plate or during single-leg standing.
Motor Skill Training (Original)	Jumping forward and upward; kicking large and light balls; and throwing a ball at different targets.
Strength Training (Original)	Strengthening the masseter muscle, the hip, knee and ankle extensors and flexors, and muscles of the shoulder girdle via resistance training against the patient's own gravity and neuromuscular electrical stimulation once daily.

Table 2. Modified rehabilitation strategy based on genetic etiology of the patient's myopathy

Original: Activities included in the first therapy plan developed after the patient's initial evaluation. Optimized: Activities added to the first therapy plan after the patient's genetic diagnosis.

skills were delayed through Peabody Developmental Motor Scales-2 (PDMS-2) [8], Gross Motor Function Measure (GMFM-66) [9], The Functional Independence Measure for Children (WeeFIM) [10], Huang Zhoming-Han Zhijuan Test (HHT) [11] and Vocabulary Comprehension Test for Children-Revised (VCTC-R) [12] (**Table 1**).

#### Initial rehabilitation interventions

Based on the patient's comprehensive assessment described above, a general rehabilitation plan was established that involved training in balance, muscle strength in the lower extremities, walking, gross and fine motor function, and family education (**Table 2**). This intervention program consisted of 45-min sessions 3 days per week for 4 weeks (total of 12 sessions). After this first phase of training, her gross and fine motor skills and balance had only mildly improved (**Table 1**).

# Precision rehabilitation interventions

During the initial therapy phase, genetic testing was performed to determine an accurate diagnosis and improve the patient's rehabilitation strategy. As described above, this patient had no known relevant disease history but did not respond well to general rehabilitation. This presentation strongly suggested that genetic defects related to myopathy or motor developmental retardation should be considered. Whole-exome sequencing was performed, and novel heterozygous mutations (c.2266G>A and c.4258C>T; p.Leu1420Phe and p.Asp756Asn) were identified in the *MYH2* gene (**Figure 1**) predicting to be pathogenic and to potentially

lead to proximal myopathy and extraocular muscle paralysis mainly due to impairment of type 2A muscle fibers [13]. The physician suggested muscle biopsy for the patient, but her parents declined the procedure. Thus, clinicians and therapists modified her treatment strategy based on existing research on MYH2 mutations, which reported that endurance training in patients with myosin myopathy may be an important way to improve their motor function. Functional mobility and endurance exercises were added to the initial rehabilitation training program to shift expression of the myosin heavy chain isoform from fast to slow (Table 2). The modified training program (the second phase of rehabilitation) consisted of 45-min sessions 3 days a week for 12 weeks.

# Results

After optimized precision rehabilitation, the patient's gross and fine motor function notably improved as indicated by stationary, locomotion, object manipulation, grasping, and visualmotor integration tests. In addition, her ability to stand, walk, and jump was markedly enhanced compared to her progress after the initial therapy phase (**Table 1**), which did not consider the genetic etiology of her myopathy.

# Discussion

Here, we report a case involving the successful physical rehabilitation of a child with motor developmental delay caused by *MYH2* gene mutations. Clinical rehabilitation strategies were optimized after a precision diagnosis and etiology had been determined. After a modified 12-week rehabilitation program, the patient's

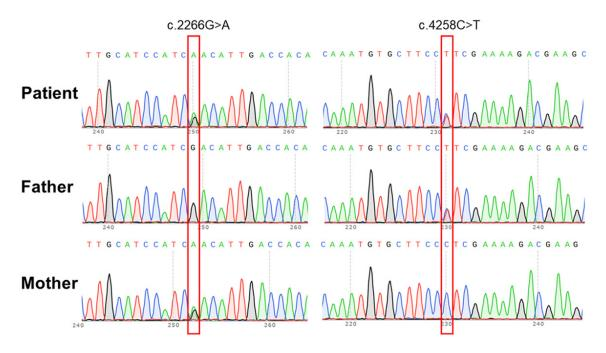

Figure 1. Electropherograms of the patient and her immediate family. Whole-exome sequencing revealed two heterozygous missense mutations in the patient's MHY2 gene resulting in Leu1420Phe and Asp756Asn substitutions. Red boxes indicate mutation sites.

Table 3. Comparative clinical presentation of MYH2 mutations

Inductions	
Clinical characteristics of MYH2 mutation(s)	This case
Appearance	
Myopathic facies [14, 18, 19]	Mild
Ptosis [18]	Ν
High-arched palate [19]	Ν
Scapular winging [19]	Ν
Musculoskeletal	
External ophthalmoplegia [13, 14, 18-20]	Mild
Proximal muscle weakness [13, 19, 20]	Mild
Neck muscle weakness [13, 19]	Mild
Effects on upper and lower limbs [13]	Mild-moderate
Distal muscle weakness [13, 19]	Mild
Generalized muscle weakness [14]	Mild
Inclusion body myositis [15, 21]	Y
Congenital joint contracture [20]	Ν
Scoliosis [18, 19]	Ν
Neurologic	
Waddling gait [18]	Mild
Muscle biopsy findings	
Predominance of type 1 fibers [13, 18, 19]	NI
Loss of type 2A fibers [13, 18, 19]	NI
Fiber size variability [13, 14]	NI
Others	
Eye movement disorders [19, 22, 23]	Ν
Y, yes; N, no; NI, not investigated.	

balance and motor function markedly improved compared to the initial therapy plan that did not account for her MYH2 deficiency.

The MYH2 gene encodes the myosin heavy chain isoform expressed in fasttype 2A muscle fibers, which are mainly used during sustained power activities. MYH2 mutations can lead to autosomal dominant or recessive diseases [7], although most patients with recessive MYH2 mutations can gain independent living ability after appropriate treatment [13, 14]. In 2000, Martinsson et al. first reported a family with joint contractures, proximal muscular weakness, and extraocular muscle paralysis caused by a missense mutation in MYH2 (c.2116G>A; p.Glu706Lys) [15]. Subsequently, several studies reported various novel mutations in the MYH2 gene (Table 3), which can produce many similar symptoms, such as disease-specific myopathy and extraocular paralysis. However, different mutations can also lead to distinct clinical features, including joint contracture, muscular dystrophy, myalgia, oculomotor disorders, and abnormal gait. Interestingly, the onset time for clinical signs and symp-

toms caused by MYH2 mutations does not consistently correlate with severity. In the patient's case reported here, the presence of novel heterozygous missense MYH2 mutations was determined after her clinical presentation and lack of relevant medical history raised concerns. She showed generalized muscular weakness and delayed motor development at infancy, and her signs and symptoms worsened with age. Although the patient's parents did not consent to a muscle biopsy, several previous studies have indicated that various pathological muscle changes occur in patients with MYH2 mutations, especially small or absent type 2A muscle fibers [13, 14, 16]. From this present case report, reduced expression of MYH2 or presence of abnormal type 2A muscle fibers can be overcome by tailored exercise that target potential disease-specific symptoms and signs in order to promote the growth and development of normal muscle fibers, resulting in improved motor function. Therefore, clinicians and therapists promptly adjusted the patient's rehabilitation regimen after her genetic diagnosis had been determined.

Certain conditions, such as endurance training, can induce a shift from fast to slow myosin heavy chain isoform expression [17]. Although various types of endurance training may be effective, given the patient's young age and low muscle strength, a lower limb power bicycle was adopted as a training device. Time, workload, and distance can be quantified using the power bicycle, so progress was easy to observe. Similarly, in cases involving adult patients with MYH2 mutations, cycling endurance training significantly improved work efficiency and walking speed [16]. Furthermore, childhood is an important period for neuromuscular system development, although children with MYH2 mutations cannot complete certain daily functional activities due to muscle weakness, resulting in their reduced willingness to perform them. Thus, many training exercises to promote spontaneous movements were added to our patient's rehabilitation program. Through interactive games in the present study, we tried to encourage her to complete age-appropriate daily life activities, thereby reducing her dependence on her parents. In addition, given the characteristics of muscle physiology in children, we did not aim to increase muscle volume but instead sought to improve her neuromuscular coordination via various forms with respect to muscle coordination via various forms of anti-gravity training, such as overhead claps, standing vertical jumps, and sit-ups. For functional weakness in muscles of the inner thighs, hip girdle, and shoulder girdle, we used functional electrical stimulation to avoid muscle atrophy.

Patients with myopathy may present with motor retardation that can be severe and disabling, but the disease has no uniform treatment. Therefore, early and accurate genetic diagnosis that indicates potential disease-specific symptoms and signs, and consequently informs an effective rehabilitation is critical for a positive outcome. In our case, the patient's neurodevelopmental problems were initially more concerning than her other clinical signs, so we first focused on promoting normal development of her neurological system. However, per detection of her MYH2 mutations, we developed an optimized treatment strategy based on an extensive literature review of MYH2 gene that led to marked improvement in the patient's overall motor function.

# Conclusion

This report provides the first description of the clinical remission of myopathy associated with *MYH2* missense mutations after rehabilitation optimized based on genetic diagnosis. We conclude that precision therapy is critical for treating patients with unexplained myopathies with a targeted and effective therapy program. This is a single case report. Conclusion here is only indicative, but not generalizable.

#### Acknowledgements

We thank the patient and her parents for allowing us to publish her case details.

# Disclosure of conflict of interest

None.

Address correspondence to: Dr. Qing Du, Department of Rehabilitation Medicine, Xinhua Hospital, School of Medicine, Shanghai Jiao Tong University, No. 1665 Kongjiang Road, Yangpu District, Shanghai 200092, China. Tel: +86 21 25078603; Fax: +86 21 25078603; E-mail: duqing@xinhuamed.com.cn

#### References

 Nigro V and Piluso G. Next generation sequencing (NGS) strategies for the genetic testing of myopathies. Acta Myol 2012; 31: 196-200.

- [2] Chae JH, Vasta V, Cho A, Lim BC, Zhang Q, Eun SH and Hahn SH. Utility of next generation sequencing in genetic diagnosis of early onset neuromuscular disorders. J Med Genet 2015; 52: 208-216.
- [3] Childers MK, Joubert R, Poulard K, Moal C, Grange RW, Doering JA, Lawlor MW, Rider BE, Jamet T, Daniele N, Martin S, Riviere C, Soker T, Hammer C, Van Wittenberghe L, Lockard M, Guan X, Goddard M, Mitchell E, Barber J, Williams JK, Mack DL, Furth ME, Vignaud A, Masurier C, Mavilio F, Moullier P, Beggs AH and Buj-Bello A. Gene therapy prolongs survival and restores function in murine and canine models of myotubular myopathy. Sci Transl Med 2014; 6: 220ra210.
- [4] Tabebordbar M, Zhu K, Cheng JKW, Chew WL, Widrick JJ, Yan WX, Maesner C, Wu EY, Xiao R, Ran FA, Cong L, Zhang F, Vandenberghe LH, Church GM and Wagers AJ. In vivo gene editing in dystrophic mouse muscle and muscle stem cells. Science 2016; 351: 407-411.
- [5] Mehrholz J, Pohl M, Kugler J, Burridge J, Muckel S and Elsner B. Physical rehabilitation for critical illness myopathy and neuropathy. Cochrane Database Syst Rev 2015; CD010942.
- [6] Oldfors A, Tajsharghi H, Darin N and Lindberg
  C. Myopathies associated with myosin heavy chain mutations. Acta Myol 2004; 23: 90-96.
- [7] Tajsharghi H and Oldfors A. Myosinopathies: pathology and mechanisms. Acta Neuropathol 2013; 125: 3-18.
- [8] Tavasoli A, Azimi P and Montazari A. Reliability and validity of the peabody developmental motor scales-second edition for assessing motor development of low birth weight preterm infants. Pediatr Neurol 2014; 51: 522-526.
- [9] Pham HP, Eidem A, Hansen G, Nyquist A, Vik T and Saether R. Validity and responsiveness of the trunk impairment scale and trunk control measurement scale in young individuals with cerebral palsy. Phys Occup Ther Pediatr 2016; 36: 440-452.
- [10] Ottenbacher KJ, Msall ME, Lyon NR, Duffy LC, Granger CV and Braun S. Interrater agreement and stability of the Functional Independence Measure for Children (WeeFIM): use in children with developmental disabilities. Arch Phys Med Rehabil 1997; 78: 1309-1315.
- [11] Zhou X, Du Q, Chen P, Li J, Deng W, Chen N, Zhang S and Liang J. The articulation clarity in spastic cerebral palsy patients of 3-5 years. Chinese Scientific Journal of Hearing and Speech Rehabilitation 2014; 4: 293-297.
- [12] Li X, Du Q, Wan P, Wan L, Yang X, Zhou X, Tao Q and Huang S. The compiling of vocabulary comprehension test for children and the research of reliability and validity. Chinese Journal of Rehabilitation Medicine 2011; 26: 319-322.

- [13] Tajsharghi H, Hammans S, Lindberg C, Lossos A, Clarke NF, Mazanti I, Waddell LB, Fellig Y, Foulds N, Katifi H, Webster R, Raheem O, Udd B, Argov Z and Oldfors A. Recessive myosin myopathy with external ophthalmoplegia associated with MYH2 mutations. Eur J Hum Genet 2014; 22: 801-808.
- [14] Tajsharghi H, Hilton-Jones D, Raheem O, Saukkonen AM, Oldfors A and Udd B. Human disease caused by loss of fast IIa myosin heavy chain due to recessive MYH2 mutations. Brain 2010; 133: 1451-1459.
- [15] Martinsson T, Oldfors A, Darin N, Berg K, Tajsharghi H, Kyllerman M and Wahlstrom J. Autosomal dominant myopathy: missense mutation (Glu-706 --> Lys) in the myosin heavy chain Ila gene. Proc Natl Acad Sci U S A 2000; 97: 14614-14619.
- [16] Tajsharghi H, Sunnerhagen KS, Darin N, Kyllerman M and Oldfors A. Induced shift in myosin heavy chain expression in myosin myopathy by endurance training. J Neurol 2004; 251: 179-183.
- [17] Pette D and Staron RS. Myosin isoforms, muscle fiber types, and transitions. Microsc Res Tech 2000; 50: 500-509.
- [18] D'Amico A, Fattori F, Bellacchio E, Catteruccia M, Servidei S and Bertini E. A new de novo missense mutation in MYH2 expands clinical and genetic findings in hereditary myosin myopathies. Neuromuscul Disord 2013; 23: 437-440.
- [19] Lossos A, Baala L, Soffer D, Averbuch-Heller L, Dotan S, Munnich A, Lyonnet S, Gomori JM, Genem A, Neufeld M, Abramsky O, Zlotogora J and Argov Z. A novel autosomal recessive myopathy with external ophthalmoplegia linked to chromosome 17p13.1-p12. Brain 2005; 128: 42-51.
- [20] Darin N, Kyllerman M, Wahlstrom J, Martinsson T and Oldfors A. Autosomal dominant myopathy with congenital joint contractures, ophthalmoplegia, and rimmed vacuoles. Ann Neurol 1998; 44: 242-248.
- [21] Tajsharghi H, Thornell LE, Darin N, Martinsson T, Kyllerman M, Wahlstrom J and Oldfors A. Myosin heavy chain IIa gene mutation E706K is pathogenic and its expression increases with age. Neurology 2002; 58: 780-786.
- [22] Willis T, Hedberg-Oldfors C, Alhaswani Z, Kulshrestha R, Sewry C and Oldfors A. A novel MYH2 mutation in family members presenting with congenital myopathy, ophthalmoplegia and facial weakness. J Neurol 2016; 263: 1427-1433.
- [23] Hernandez-Lain A, Esteban-Perez J, Montenegro DC and Dominguez-Gonzalez C. Myosin myopathy with external ophthalmoplegia associated with a novel homozygous mutation in MYH2. Muscle Nerve 2017; 55: E8-E10.