Case Report Nodular fasciitis of the face: a case report and review of the literature

Yuncheng Li^{1*}, Yongguang Fei^{2*}, Lijun Zhu³, Guojun Li^{4,5}, Huihui Li⁶

¹Department of Otorhinolaryngology, ⁶Center of Physical Examination, Union Hospital, Tongji Medical College, Huazhong University of Science and Technology, Wuhan, China; ²Department of Otorhinolaryngology, Renmin Hospital of Chibi, China; ³Department of Oral and Maxillofacial Surgery, Guangdong General Hospital and Guangdong Academy of Medical Sciences, Guangzhou, China; Departments of ⁴Head and Neck Surgery, ⁵Epidemiology, The University of Texas MD Anderson Cancer Center, Houston, Texas, United States. *Equal contributors and co-first authors.

Received July 6, 2016; Accepted October 20, 2016; Epub January 15, 2017; Published January 30, 2017

Abstract: Objective: To Report a case on facial nodular fasciitis and review the published literatures. Methods: A 12-year old girl presented with a progressively enlarging subcutaneous nodule on the left cheek. Results: The nodule was surgically excised. Histologic examination revealed that the result was nodular fasciitis, a kind of pseudoneoplastic spindle cell tumor. Conclusions: Our current report is consistent with ones in literatures. Surgical excision may be likely the most appropriate treatment option.

Keywords: Nodular fasciitis, surgical excision

Introduction

Nodular fasciitis (NF) is characterized by self-limited, pseudosarcomatous reactive process composed of proliferating fibroblasts and myo-fibroblasts, and it occurs preferentially in the up extremities and trunk [1]. It is probably of a reactive nature and occurs typically in the third to fifth decades of life without sexual predilection [2]. It usually forms a mass that could be confused with myofibromatosis due to their rapid growth. NF of the head and neck region israrely found, particularly in children. In this study, we reported a case of a 12-year old girl with nodular fasciitis of the face.

Case report

A 12-year old Chinese girl was referred to us with a 20-day history of a progressively enlarging subcutaneous nodule on her left cheek. Physical examination found a non-tender, firm, immobile, and about 2 cm subcutaneous mass; and the surface was smooth without ulceration or vessels (**Figure 1A**). Ultrasound bio-microscopy indicated an oval hypoecho mass, at approximately 1.92×0.99×1.59 cm. Computed

tomography (CT) revealed a well-defined, solid, and cystic mass on her left cheek. Differential diagnosis included atypical conjunctive intraepithelial neoplasia and fibrous histiocytoma. Intraoperatively, the mass seemed to arise from the posterior periostea which was firmly adherent (Figure 1B). Because of the anatomic position of the lesion and its volume, it occupied the entire thickness of the muscle. The lesion was entirely removed with full recovery without any complication and residual scar (Figure 1C). The facial nerve was not involved and the tumor was completely excised. One year later, there was no evidence of recurrence.

Histopathology

An excisional biopsy of the mass was performed with about 0.5 mm surgical margins of excision. Histopathologic report indicated that the plump spindle cells of proliferation with pale-staining oval nuclei and prominent nucleoli arranged in short and irregular fascicles and embedded within a pale myxoid stroma (Figure 2). Scattered extravasation red blood cells were visible. Additionally, we could observe the brisk mitotic activity of cells with no sign of necrosis.

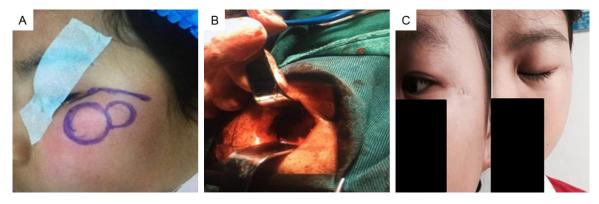

Figure 1. A: Preoperative: The surface of the lesion with smooth without ulceration or vessels. B: Intraoperative: The mass arising from the posterior periostea which is firmly adherent. C: Postoperative: Full recovery without any residual scar and complications.

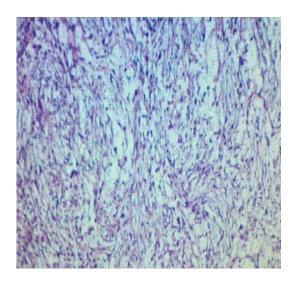

Figure 2. Proliferation of plump spindle cells with pale-staining oval nuclei and prominent nucleoli (HE dyeing 100× Histopathologic slide).

Discussion and literatures review

Konwaler et al. first reported NF was a pseudosarcomatous fibromatosis and designated it as stressed that the condition was benign in 1955 [3]. It has been reported that NF mostly occurs on the upper extremities (43%), followed by the trunk (25%) and lower extremities (22%), whereas about 10% of NF occurs on the face or neck [4]. Additionally, there have been only 9 cases of facial nodular fasciitis published in the literatures (Table 1) [5-8]. Although the exact etiology is still obscure, NF is postulated to be a reactive process in joint tissue exposed to repeated trauma or inflammation. It usually grows rapidly with or without inflammatory response. In the current case, we reported that the patient was first noticed with a nodule on her face (left cheek); and it progressively increased in size during the previous 1 month, with no episodes of pain and redness. Additionally, it has been indicated that trauma is one of causative factors, but there has been no report on any significant trauma for the majority of cases (including our patient).

Regarding histopathology, NF is a mass that forms proliferation of fibroblasts and mitotic activity, which may be easily misdiagnosed as malignant tumors of the same species soft tissue sarcomas such as leiomyosarcoma, fibrosarcoma, rhabdomyosarcoma and sarcomatoid [9, 10].

Although CT would contribute to determine the spread of the lesion, the results of images are non-specific, and some tumors might not be ruled out [11]. Ultrasonography may be considered, but the findings are also non-specific [8]. Berry et al. indicated that fine-needle aspiration biopsy (FNAB) could be used for accurate diagnosis of NF, refraining from surgical excision in the cases with a typical clinical feature [12]. Thus, a biopsy is necessary for the alternative methods of diagnosis. Meanwhile, surgical excision remains the optimal standard treatment for majority lesions. McClintic et al. reported that treatment of ocular nodular fasciitis was surgical excision [13]. Celentano et al. described that after a mandatory incisional biopsy, a 4 to 6-week period of follow-up could be considered because of the possibility of spontaneous regression of the lesion [14]. In addition, Grobmyer et al. investigated that once the diagnosis is confirmed, local excision or observation without operation could be appropriate [15].

A case report on nodular fasciitis

Table 1. Reported Cases of Facial Nodular Fasciitis in the literatures

Reports	Trauma history	Locations	Tissue Structures	Sex	Age (yr)	Duration
Kim [5]	No	Zygomatic	Spindle cell	F	18	3 months
Kim [5]	No	Zygomatic	Spindle cell	M	35	1 month
Ren and Zhang [6]	Yes	Zygomatic	Spindle cell	М	26	3 months
Ren and Zhang [6]	No	Cheek	Plump cell	M	11	12 months
Oh and Kim [7]	No	Zygomatic	Spindle cell	M	58	3 weeks
Oh and Kim [7]	Yes	Infraorbital	Spindle cell	F	44	10 months
Oh and Kim [7]	No	Infraorbital	Spindle cell	M	34	5 months
Oh and Kim [7]	Yes	Cheek	Epithelioid cell	M	49	6 months
Shibata and Yanaba [8]	Yes	Cheek	Spindle cell	M	30	2 months
Current Study	No	Cheek	Spindle cell	F	12	3 weeks

In the present case, after the surgical excision, our patient had full recovery without any complications with more than one year of follow-up. NF of the head and neck region rarely occurs, particularly in the face of children. In conclusion, we present the case of a 12-year old girl with a facial nodular fasciitis. Our current case highlights a rare entity after complete excision and needs no any repair for sufficient complete recovery of the face.

Disclosure of conflict of interest

None.

Abbreviations

NF, nodular fasciitis.

Address correspondence to: Huihui Li, The Center of Physical Examination, Union Hospital, Tongji Medical College, Huazhong University of Science and Technology, No. 1277 Jiefang Ave., Wuhan 430022, Hubei, China. Tel: 027-85726237; Fax: 02785726-237; E-mail: 11032248@qq.com

References

- Montgomery EA, Meis JM. Nodular fasciitis. Its morphologic spectrumand immunohistochemical profile. Am J Surg Pathol 1991; 15: 942-948.
- [2] Price EB Jr, Silliphant WM, Shuman R. Nodular fasciitis: a clinicopathologic analysis of 65 cases. Am J Clin Pathol 1961; 35: 122-136.
- [3] Konwaler BE, Keasbey L, Kaplan L. Subcutaneous pseudosarcomatous fibromatosis (fasciitis). Am J Clin Pathol 1955; 25: 241-252.
- [4] Gelfand JM, Mirza N, Kantor J, Yu G, Reale D, Bondi E, Junkins-Hopkins JM. Nodular fasciitis. Arch Dermatol 2001; 137: 719-721.

- [5] Kim ST, Kim HJ, Park SW, Baek CH, Byun HS, Kim YM. Nodular Fasciitis in the Head and Neck: CT and MR Imaging Findings. AJNR Am J Neuroradiol 2005; 26: 2617-2623.
- [6] Ren SX, Zhang Y. Nodular fasciitis in the orofacial region: a report of three cases. Chin J Dent Res 2012; 15: 55-59.
- [7] Oh BH, Kim J, Zheng Z, Roh MR, Chung KY. Treatment of Nodular Fasciitis Occurring on the Face. Ann Dermatol 2015; 27: 694-701.
- [8] Shibata Y, Yanaba K, Ito K, Nishimura R, Miyawaki T, Nakagawa H. Nodular fasciitis on the face. J Dermatol 2016; 43: 1235-1236.
- [9] Martínez-Blanco M, Bagán JV, Alba JR, Basterra J. Maxillofacial nodular fasciitis: a report of 3 cases. J Oral Maxillofac Surg 2002; 60: 1211-1214.
- [10] Naidu A, Lerman MA. Clinical pathologic conference case 3: nodular fasciitis. Head Neck Pathol 2011; 5: 276-280.
- [11] Kim ST, Kim HJ, Park SW, Baek CH, Byun HS, Kim YM. Nodular fasciitis in the head and neck: CT and MR imaging findings. AJNR Am J Neuroradiol 2005; 26: 2617-2623.
- [12] Berry AB, Jaffee I, Greenberg M, Eisele DW, Ljung BM. Nodular fasciitis: definitive diagnosis by fine needle aspiration. Acta Cytol 2016; 60: 19-24.
- [13] McClintic J, Plesec T, Billings S, Singh AD. Nodular fasciitis involving the cornea: a case report and review of the literature. Cornea 2015; 34: 1168-1169.
- [14] Celentano A, Mascolo M, De Rosa G, Mignogna MD. Nodular fasciitis of the tongue. Head Neck 2016; 38: E29-31.
- [15] Grobmyer SR, Knapik JA, Foss RM, Copeland EM, Hochwald SN. Nodular fasciitis: differential considerations and current management strategies. Am Surg 2009; 75: 610-614.