Original Article Molecular subtypes of male breast cancer by immunohistochemistry

Huiling Li^{1*}, Yumei Yang^{2*}, Dapeng Wang³, Zhengtian Li⁴, Dan Zhang⁵, Fengjuan Xu¹

Departments of ¹Medical Records and Statistics Room, ⁴General Surgery, ⁵Ultrasound, The First Affiliated Hospital of Harbin Medical University, 23 Youzheng Road, Harbin, China; ²Department of Operation Room, The Second Affiliated Hospital of Harbin Medical University, 246 Xuefu Road, Harbin, China; ³Department of Human Resources, The Third Affiliated Hospital of Harbin Medical University, 150 Haping Road, Harbin, China. *Co-first authors.

Received August 11, 2016; Accepted November 20, 2016; Epub January 15, 2017; Published January 30, 2017

Abstract: Male breast cancer is a rare disease, accounting for less than 1% of all breast cancer cases worldwide. Compared to female breast cancer, the incidence of male breast cancer has risen in recent years, and the relationship between molecular subtype and clinical behavior has rarely been studied. In this study, we examined the molecular subtypes of male breast cancers based on the expression profile of immunomarkers and their association with clinicopathological features. A total of 98 male breast carcinoma patients were investigated retrospectively using immunostaining for estrogen receptor (ER), progesterone receptor (PR), HER2, Ki-67, and P53. Results were interpreted based on the molecular subtype classification of the 13th St Gallen International Expert Consensus (2013). HER2 expression that was 2+ or 3+ was also evaluated by fluorescent in situ hybridization (FISH) for further validation. The luminal subtype A was the most common in all patients (83.7%, 82/98), followed by the luminal subtype B (16.3%, 16/98). HER-2 subtype and basal-like subtype were not detected. Male breast cancers were classified into luminal subtype A and luminal subtype B, and the HER-2 over-expressing and basal-like subtypes were not found in this study.

Keywords: Molecular subtype, male breast cancer, immunohistochemistry

Introduction

Male breast cancer (MBC) is an uncommon disease, accounting for approximately 1% of all breast cancer cases and less than 1% of all malignancies in men [1, 2]. MBC is a specific subgroup of breast cancer due to its rarity, different therapy strategy, and the poor prognosis if the diagnosis is delayed due to lack of awareness as compared with female breast cancer [3-6]. Different from female breast cancer (FBC), MBC occurs later in life and resembles postmenopausal breast cancer in females [7]. In cases of familial breast cancer, BRCA2 carriers are more common in men that in women. Lesions may be easier to find in men due to the smaller breast size. Furthermore, large and randomized clinical trials for individual therapy of male breast cancer are lacking.

Immunohistochemistry (IHC) is used for breast cancer classification because the routine appli-

cation of microarray gene expression analysis is not feasible. Based on gene expression studies, updated IHC subtype definitions as luminal subtype A (estrogen receptor [ER]+ and/or progesterone receptor [PR]+, human epidermal growth factor receptor 2 [HER2]-), luminal subtype B (ER+ and/or PR+, HER2+), HER2+/ERsubtype (ER-, PR-, HER2+), and basal-like subtype (ER-, PR-, HER2-, CK5/6+) [8]. In 2013, the 13th St. Gallen International Expert Consensus revised the subtypes as follows: luminal subtype A (ER+/HER2-/Ki-67+, \leq 14% and PR+, \geq 20%), luminal subtype B (HER2-) (ER+/HER2-/ Ki-67 +, > 14% or PR+, < 20%), luminal subtype B (HER2+) (ER+/HER2+/Ki-67± and PR±), HER2 over-expressing subtype (ER-/HER2+ and PR-), basal-like subtype (ER-/HER2- and PR-) [9, 10]. This change in classification allowed different breast cancer subtypes to reflect specific genetic alterations in the process of carcinogenesis and progression.

Despite great achievement in the prevention, diagnosis, and treatment of FBC, strategies for MBC are limited and the principles of management are largely derived from randomized trials performed in women. The relationship between molecular subtypes of MBC and clinical behaviors has rarely well studied [11, 12]. In current study, we evaluated the molecular subtypes of 98 cases of MBC by immunohistochemistry and examined the correlation with clinicopathological features.

Materials and methods

Patients

A total of 106 MBC patients treated at the Harbin Medical University Cancer Hospital from January 1, 1993 to July 31, 2013 were identified in the hospital database. Clinical data including age, stage of breast cancer at diagnosis according to TNM Classification of Malignant tumors defined by the Sixth Edition of the American Joint Committee on Cancer (AJCC), and vital status were available for 98 patients, and thus 98 patients were included in the analysis. The study protocol was carried out with approval by the Ethics Committee of Harbin Medical University.

Specimens

All samples were surgical specimens collected between January 1, 1993 and July 31, 2013 at the Department of Pathology of the Third Hospital of Harbin Medical University (Harbin, China). Each sample was subjected to immunohistochemistry for determination of ER, PR, Ki-67, P53, and HER2 status according to established clinical guidelines. HER2 was scored by using the current American Society of Clinical Oncology (ASCO)/College of American Pathologists (CAP) guidelines [13].

Immunohistochemistry

Tissue sections were dried at 70°C for 3 h. After de-paraffinization and hydration, sections were washed in phosphate-buffered saline (PBS) three times, 3 min each time. The washed sections were treated with 3% H₂O₂ in the dark for 5-20 min. After washing in distilled water, sections were washed in PBS three times, 5 min each time. Antigen retrieval was performed in citrate buffer (pH 6.0). Each section was then treated with 300-500 ml of rabbit monoclonal antibody solution at a suitable dilution according to the manufacturer's instructions (Abcam, Hong Kong) at 4°C overnight. After washing in PBS three times, 3 min each time, each section was incubated with 300-500 ml secondary antibody at room temperature for 30 min. After washing in PBS three times, 5 min each time, each section was treated with 300-500 ml of a diaminobenzidine working solution at room temperature for 3-10 min, and then washed in distilled water.

Immunohistochemistry evaluation

The staining patterns and intensities of each of the markers were interpreted by two pathologists independently who were unaware of other tumor characteristics or staining results. For ER and PR, nuclear staining in more than 10% of tumor cells was classified as positive staining. Staining intensity was divided into four grades, with grades 0 and 1 considered as negative, grade 2 as indeterminate, and grade 3 as positive. Positive HER2 staining of tumor cells based on the conventional three-tier grading criteria. All cases with \geq 2+ HER2 immunostaining were further confirmed by fluorescence in situ hybridization (FISH).

New IHC molecular subtype criteria

The immunohistochemistry-based definition of breast cancer subtypes used in this study was the molecular subtype classification scheme proposed by the 13th St. Gallen International Expert Consensus in 2013: luminal subtype A (ER+/HER2-/Ki-67+, \leq 14% and PR+, \geq 20%), luminal subtype B (HER2-) (ER+/HER2-/Ki-67 +, > 14% or PR+, < 20%), luminal subtype B (HER2+) (ER+/HER2+/Ki-67± and PR±), HER2 over-expressing subtype (ER-/HER2+ and PR-), basal-like subtype (ER-/HER2- and PR-) [9, 10].

Statistical analysis

The associations between categorical variables were assessed by χ^2 test or Fisher's exact test. All analyses were performed using SPSS 13.0 statistical software (SPSS Inc., Chicago, IL, USA). Two-sided values of P < 0.05 were considered to indicate statistical significance.

Results

The clinicopathological characteristics of the 98 cases of MBC are summarized in **Table 1**.

patients					
Variables	No. of		Luminal	X ²	P value
A	case (%)	A (%)	B (%)	0.00	
Age				0.09	0.768
< 60	40 (40.8)	34 (34.7)	6 (6.1)		
≥ 60	58 (59.2)	48 (49.0)	10 (10.2)		
Tumor size				4.84	0.089
pT1	22 (22.4)	20 (20.4)	2 (2.0)		
pT2	62 (63.3)	53 (54.1)	9 (9.2)		
pT3/pT4	14 (14.3)	9 (9.2)	5 (5.1)		
Histology Grade				21.22	0.000
G1	45 (45.9)	42 (42.9)	3 (3.0)		
G2	42 (42.9)	36 (36.7)	6(6.2)		
G3	11 (11.2)	4 (4.1)	7 (7.1)		
Histologic type				1.42	0.491
Invasive ductal carcinoma	85 (86.7)	72 (73.5)	13 (13.2)		
Invasive lobular carcinoma	11 (11.2)	8 (8.2)	3 (3.0)		
Mixed (ductal/lobular)	2 (2.1)	2 (2.1)	0 (0.0)		
Lymph node status				5.85	0.054
pNO	34 (34.7)	30 (30.6)	4 (4.1)		
pN1	55 (56.1)	47 (47.9)	8 (8.2)		
pN2/pN3	9 (9.2)	5 (5.1)	4 (4.1)		

 Table 1. Clinicopathologic characteristics of 98 male breast cancer

 patients

and intermediate nuclear grade (modified Black's nuclear grade 1 and 2) and the remaining (4.9%, 4/82) had a high nuclear grade (grade 3). In comparison, high nuclear grade (grade 3) tumors were more frequent in luminal subtype B tumors (43.8%, 7/16, Figure 1A) than in luminal subtype A tumors (P = 0.000, Table 1). Patients with luminal subtype B tumors had a trend towards pT2 and pT3/pT4 tumor size (88.5%, 14/16) as compared with those with luminal subtype A tumors (75.6%, 62/82) (P = 0.089). With respected to lymph node metastasis, luminal subtype B tumors also had a trend towards more lymph node involvement (75.0%, 12/16) as

The mean patient age was 63 years (range, 48 to 86 years). No statistically significant difference in age was found between patients with luminal subtype B tumors and luminal subtype A tumors (P = 0.25). Most of the patients were diagnosed with stage I to II disease (81.6%, 80/98), and they were treated surgically (94.9%, 93/98) either by lumpectomy or mastectomy. Many patients also received other treatments including hormonal therapy (87.8%, 86/98), chemotherapy (64.3%, 63/98), and radiation therapy (19.4%, 19/98).

Histologic characteristics

Of the 98 MBC cases, 85 (86.7%) were invasive ductal carcinomas, 11 (11.2%) were invasive lobular carcinomas, and 2 (2.0%) were mixed (ductal/lobular) type based on IHC analysis. Invasive ductal carcinoma was more often found in luminal subtype A breast cancer as compared to luminal subtype B (P = 0.491, **Table 1**). Invasive lobular carcinomas were seen both in luminal subtype A and subtype B, while the mixed type tumor was detected in luminal subtype A only (**Table 1**). With respect to nuclear grade, the majority part of the luminal subtype A tumors (95.1%, 78/82) had a low compared with patients with luminal subtype A tumors (63.4%, 52/82) (P = 0.054).

IHC expression profiles

The pathological expression profiles of the MBCs are shown in Table 2. The luminal A subtype was the most common subtype in this study (83.7%, 82/98), followed by the luminal B subtype (16.3%, 16/98). The IHC staining pictures of luminal A subtype tumor and luminal B subtype tumor are shown in Figure 1. There were no cases of the HER2 over-expressing subtype or the basal-like subtype. ER expression was noted in 95.9% (94/98) of the specimens, and PR expression in 60.2% (59/98) of the specimens. Luminal subtype A tumors had a higher frequency of PR expression (64.6%, 53/82) than luminal subtype B tumors (37.5%, 6/16) (P = 0.043). High Ki-67 expression was seen in 24 cases, while low expression was seen in 74. There was a trend towards high Ki-67 expression in luminal subtype A as compared to luminal subtype B tumors (P = 0.106). No significant difference in P53 expression was noted between luminal subtype A and B tumors (P = 0.373).

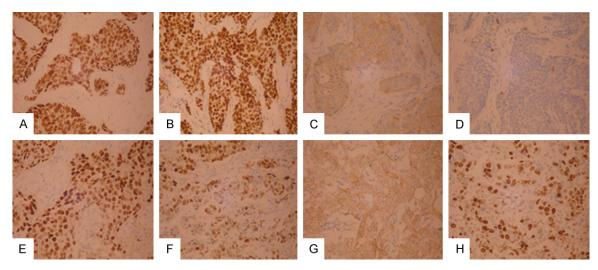

Figure 1. Representative pictures of MBC specimen with Immunohistochemistry. The upper four pictures from luminal (A) subtype tumors show the expression of ER (A), PR (B), Her-2 (C), Ki-67 (D), respectively. The lower four pictures from luminal (B) subtype tumors show the expression of ER (E), PR (F), Her-2 (G), Ki-67 (H), respectively. Top panel, magnification×200; bottom panel, magnification×200.

Of the 98 breast cancer specimens, expression of HER2 in eight and 11 subjects was regarded as 2+ and 1+, respectively. FISH was performed on the eight 2+ cases; results showed that no specimen was the HER2 over-expressing subtype.

Discussion

Due to its rarity, MBC is a specific subgroup of breast cancer and the principles of management are largely derived from the experiences of treatment of FBC. Molecular subtypes of FBC have been well studied while few studies, especially in China, have examined molecular subtypes in MBC.

According to IHC subtype definitions, luminal subtype A (83.7%) and subtype B (16.3%) were observed in this study, while basal-like subtype and HER2 over-expressing subtype were not observed. This result is different than that of other studies of MBC which reported much higher frequencies of luminal subtype B [14, 15]. ER expression was seen in 95.9% of the samples in our study, which is consistent with previous studies that have shown MBCs exhibit a higher percentage of ER positivity (81% to 100%) than FBCs [16-18]. The variations of results between studied may be due to different races examined and different IHC definitions [19-22].

The basal-like subtype is associated with highgrade tumors, younger age, and an overall

worse prognosis, and is seen in approximately 16% of FBCs [23, 24]. While the current study showed no basal-like breast cancer in men, it is in agreement with other published researches by immunohistochemistry assay [25-27]. HER2 over-expression is associated with poor survival in patients with FBC, and approximately 25-30% of invasive FBCs exhibit HER2 overexpression [28]. However, studies of HER2 over-expression are conflicting and inconsistent. HER2 over-expression was reported to be similar or higher in men than women in several studies [29-35]. A study reported that 11% of 99 MBC patients were HER2+ by FISH assay [36]. In our study of 98 cases, eight MBC patients were HER2 2+ and 11 were 1+ by IHC analysis but none were HER2+ by FISH validation. Differences in race, cancer heterogeneity. pathological scoring systems, and cut-off values for positive immunostaining and FISH analysis may be the reasons for inconsistence in these studies.

In this study, invasive lobular carcinomas were seen both in luminal subtype A and subtype B tumors, followed by the mixed invasive lobular carcinoma (ductal/lobular) type. Other pathological subtypes were not detected in the 98 MBC patients. Luminal subtype B carcinomas exhibited a larger size than luminal subtype A tumors, and high nuclear grade (grade 3) tumors were more frequent in luminal subtype B than in luminal subtype A lesions (P = 0.000) while the majority of luminal subtype A tumors

male breast cancer patients								
Variables	No. of case (%)	Luminal A (%)	Luminal B (%)	<i>X</i> ²	P value			
ER status				0.81	0.367			
Positive	94 (95.9)	78 (79.6)	16 (16.3)					
Negative	4 (4.1)	4 (4.1)	0 (0.0)					
PR status				4.11	0.043			
Positive	59 (60.2)	53 (54.0)	6 (6.2)					
Negative	39 (39.8)	29 (29.6)	10 (10.2)					
Ki67 status				3.84	0.050			
\leq 14%	74 (75.5)	65 (66.3)	9 (9.2)					
> 14%	24 (24.4)	17 (17.3)	7 (7.1)					
P53 status				0.79	0.373			
Positive	64 (65.3)	52 (53.1)	12 (12.2)					
Negative	34 (34.7)	30 (30.6)	4 (4.1)					
Her-2 status				-	-			
Positive	0 (0.0)	0 (0.0)	0 (0.0)					
Negative	98 (100.0)	82 (83.7)	16 (16.3)					

Table 2. Immunohistochemistry characteristics of 98male breast cancer patients

had low and intermediate nuclear grade (modified Black's nuclear grade 1 and 2). With respected to lymph node metastasis, luminal subtype B tumors were associated with greater lymph node involvement that luminal subtype A tumors. Our results are in line with a prior study that reported luminal subtype B tumors were more frequently associated with high nuclear grade in both women and men [37]. High Ki-67 expression tumors might be more common in luminal subtype B than in luminal subtype A lesions, though we found no statistically significant difference in this study (P = 0.106). These results may explain why luminal subtype B tumors are associated with a poorer prognosis as compared with luminal subtype A tumors.

Due to high rates of lost-to-follow-up of MBC patients in this study, we cannot obtain the effective data that associated with MBC patient survival. A study indicated that AJCC stage, tumor size, lymph node state, molecular sub-types and adjuvant chemotherapy treatment were related to poor overall survival in MBC [38]. The outcome of MBC patients in terms of disease free survival or overall survival was inferior to FBC patients in previous study [39-41]. Researchers also demonstrated superior survival for FBC patients than MBC patients via population-based comparison of SEER data [42]. There are two main reasons for this phenomenon. The difference of molecular biology

and the response to chemotherapy management in MBC patients may lead to the survival disparities [7, 43]. Furthermore, MBC patients were more likely to die of second primary cancers included colon, prostate, lung than the FBC patients [42]. Thus, prevention and treatment of comorbid tumor may be an effective strategy for improving survival of MBC patients.

The characteristic subtypes of FBC which have provided new insights into future study of the diagnosis, drug sensitivity and resistance, clinical management, and prognosis cannot be applied to MBC patients directly [44-46]. This current research cannot meet the needs for MBC patients due to two limitations of our study. First, as the incidence of MBC is low, the size of our study cohort is small. The number of cases collected in this study may affect the statistical power of the analysis and thus the results. Second,

the current study was unable to provide a relationship between the subtype and survival due to a short period of follow-up and high lost rate of follow-up.

Luminal subtype A and luminal subtype B are the major subtypes of MBC in Chinese patients. In MBC patients, most tumors express hormone receptors. Luminal subtype B tumors tend to have a high nuclear grade and larger tumor size than luminal subtype A tumors. Despite being limited by a small number of patients, our study provides valuable information on the distribution of the molecular subtypes of MBC.

Disclosure of conflict of interest

None.

Address correspondence to: Fengjuan Xu, Department of Medical Record, The First Affiliated Hospital of Harbin Medical University, Youzheng Road, Harbin, China. Tel: 86 (0451) 85552528; Fax: 86 (0451) 85552528; E-mail: lihuiling19810309@163. com

References

 Korde LA, Zujewski JA, Kamin L, Giordano S, Domchek S, Anderson WF, Bartlett JM, Gelmon K, Nahleh Z, Bergh J, Cutuli B, Pruneri G, Mc-Caskill-Stevens W, Gralow J, Hortobagyi G and Cardoso F. Multidisciplinary meeting on male breast cancer: summary and research recommendations. J Clin Oncol 2010; 28: 2114-2122.

- [2] DeSantis CE, Fedewa SA, Goding Sauer A, Kramer JL, Smith RA and Jemal A. Breast cancer statistics, 2015: Convergence of incidence rates between black and white women. CA Cancer J Clin 2016; 66: 31-42.
- [3] Adams SJ and Kanthan R. Paget's disease of the male breast in the 21st century: A systematic review. Breast 2016; 29: 14-23.
- [4] Bystricky B, Kohutek F and Rosik A. Male breast cancer - a single center experience. Oncol Lett 2016; 12: 1615-1619.
- [5] Grundy A, Harris SA, Demers PA, Johnson KC, Agnew DA; Canadian Cancer Registries Epidemiology Research Group, Villeneuve PJ. Occupational exposure to magnetic fields and breast cancer among Canadian men. Cancer Med 2016; 5: 586-596.
- [6] Park KJ, Choi HJ, Suh SP, Ki CS and Kim JW. Germline TP53 mutation and clinical characteristics of Korean patients with Li-Fraumeni syndrome. Ann Lab Med 2016; 36: 463-468.
- [7] Anderson WF, Jatoi I, Tse J and Rosenberg PS. Male breast cancer: a population-based comparison with female breast cancer. J Clin Oncol 2010; 28: 232-239.
- [8] Carey LA, Perou CM, Livasy CA, Dressler LG, Cowan D, Conway K, Karaca G, Troester MA, Tse CK, Edmiston S, Deming SL, Geradts J, Cheang MC, Nielsen TO, Moorman PG, Earp HS and Millikan RC. Race, breast cancer subtypes, and survival in the Carolina Breast Cancer Study. JAMA 2006; 295: 2492-2502.
- [9] Goldhirsch A, Winer EP, Coates AS, Gelber RD, Piccart-Gebhart M, Thurlimann B, Senn HJ and Panel M. Personalizing the treatment of women with early breast cancer: highlights of the St Gallen International Expert consensus on the primary therapy of early breast cancer 2013. Ann Oncol 2013; 24: 2206-2223.
- [10] Prat A, Cheang MC, Martin M, Parker JS, Carrasco E, Caballero R, Tyldesley S, Gelmon K, Bernard PS, Nielsen TO and Perou CM. Prognostic significance of progesterone receptorpositive tumor cells within immunohistochemically defined luminal A breast cancer. J Clin Oncol 2013; 31: 203-209.
- [11] Abreu MH, Afonso N, Abreu PH, Menezes F, Lopes P, Henrique R, Pereira D and Lopes C. Male breast cancer: Looking for better prognostic subgroups. Breast 2016; 26: 18-24.
- [12] Melo Abreu E, Pereira P, Marques JC and Esteves G. Invasive lobular carcinoma: a rare presentation in the male breast. BMJ Case Rep 2016; 2016.

- [13] Wolff AC, Hammond ME, Hicks DG, Dowsett M, McShane LM, Allison KH, Allred DC, Bartlett JM, Bilous M, Fitzgibbons P, Hanna W, Jenkins RB, Mangu PB, Paik S, Perez EA, Press MF, Spears PA, Vance GH, Viale G, Hayes DF; American Society of Clinical Oncology; College of American Pathologists. Recommendations for human epidermal growth factor receptor 2 testing in breast cancer: American Society of Clinical Oncology/College of American Pathologists clinical practice guideline update. Arch Pathol Lab Med 2014; 138: 241-256.
- [14] Yang XR, Sherman ME, Rimm DL, Lissowska J, Brinton LA, Peplonska B, Hewitt SM, Anderson WF, Szeszenia-Dabrowska N, Bardin-Mikolajczak A, Zatonski W, Cartun R, Mandich D, Rymkiewicz G, Ligaj M, Lukaszek S, Kordek R and Garcia-Closas M. Differences in risk factors for breast cancer molecular subtypes in a population-based study. Cancer Epidemiol Biomarkers Prev 2007; 16: 439-443.
- [15] Nielsen TO, Hsu FD, Jensen K, Cheang M, Karaca G, Hu Z, Hernandez-Boussard T, Livasy C, Cowan D, Dressler L, Akslen LA, Ragaz J, Gown AM, Gilks CB, van de Rijn M and Perou CM. Immunohistochemical and clinical characterization of the basal-like subtype of invasive breast carcinoma. Clin Cancer Res 2004; 10: 5367-5374.
- [16] Giordano SH, Cohen DS, Buzdar AU, Perkins G and Hortobagyi GN. Breast carcinoma in men: a population-based study. Cancer 2004; 101: 51-57.
- [17] Ihemelandu CU, Leffall LD Jr, Dewitty RL, Naab TJ, Mezghebe HM, Makambi KH, Adams-Campbell L and Frederick WA. Molecular breast cancer subtypes in premenopausal and postmenopausal African-American women: age-specific prevalence and survival. J Surg Res 2007; 143: 109-118.
- [18] Singh S, Shi Q, Bailey ST, Palczewski MJ, Pardee AB, Iglehart JD and Biswas DK. Nuclear factor-kappaB activation: a molecular therapeutic target for estrogen receptor-negative and epidermal growth factor receptor family receptor-positive human breast cancer. Mol Cancer Ther 2007; 6: 1973-1982.
- [19] Zhou R, Yu L, Zhou S, Bi R, Shui R, Yu B, Lu H, Cai X and Yang W. Male breast carcinoma: a clinicopathological and immunohistochemical characterization study. Int J Clin Exp Pathol 2014; 7: 6852-6861.
- [20] Milias S, Kalekou H, Bobos M, Karayannopoulou G, Gerasimidou D, Nenopoulou H, Panoussi E and Kostopoulos I. Immunohistochemical investigation of CD34 antigen in male breast carcinoma. Clin Exp Med 2007; 7: 122-126.
- [21] Wick MR, Sayadi H, Ritter JH, Hill DA, Reddy VB and Gattuso P. Low-stage carcinoma of the

male breast. A histologic, immunohistochemical, and flow cytometric comparison with localized female breast carcinoma. Am J Clin Pathol 1999; 111: 59-69.

- [22] De Rosa G, Giordano G, Boscaino A, Terracciano L, Donofrio V and De Dominicis G. Intracystic papillary carcinoma of the male breast. A case report (histochemical, immunohistochemical and ultrastructural study). Tumori 1992; 78: 37-42.
- [23] Ciocca V, Bombonati A, Gatalica Z, Di Pasquale M, Milos A, Ruiz-Orrico A, Dreher D, Folch N, Monzon F, Santeusanio G, Perou CM, Bernard PS and Palazzo JP. Cytokeratin profiles of male breast cancers. Histopathology 2006; 49: 365-370.
- [24] Calza S, Hall P, Auer G, Bjohle J, Klaar S, Kronenwett U, Liu ET, Miller L, Ploner A, Smeds J, Bergh J and Pawitan Y. Intrinsic molecular signature of breast cancer in a population-based cohort of 412 patients. Breast Cancer Res 2006; 8: R34.
- [25] Pau Ni IB, Zakaria Z, Muhammad R, Abdullah N, Ibrahim N, Aina Emran N, Hisham Abdullah N and Syed Hussain SN. Gene expression patterns distinguish breast carcinomas from normal breast tissues: the Malaysian context. Pathol Res Pract 2010; 206: 223-228.
- [26] Zhao H, Langerod A, Ji Y, Nowels KW, Nesland JM, Tibshirani R, Bukholm IK, Karesen R, Botstein D, Borresen-Dale AL and Jeffrey SS. Different gene expression patterns in invasive lobular and ductal carcinomas of the breast. Mol Biol Cell 2004; 15: 2523-2536.
- [27] Sorlie T, Perou CM, Tibshirani R, Aas T, Geisler S, Johnsen H, Hastie T, Eisen MB, van de Rijn M, Jeffrey SS, Thorsen T, Quist H, Matese JC, Brown PO, Botstein D, Lonning PE and Borresen-Dale AL. Gene expression patterns of breast carcinomas distinguish tumor subclasses with clinical implications. Proc Natl Acad Sci U S A 2001; 98: 10869-10874.
- [28] Slamon DJ, Clark GM, Wong SG, Levin WJ, Ullrich A and McGuire WL. Human breast cancer: correlation of relapse and survival with amplification of the HER-2/neu oncogene. Science 1987; 235: 177-182.
- [29] Chavez-MacGregor M, Zhao H, Kroll M, Fang S, Zhang N, Hortobagyi GN, Buchholz TA, Shih YC and Giordano SH. Risk factors and incidence of thromboembolic events (TEEs) in older men and women with breast cancer. Ann Oncol 2011; 22: 2394-2402.
- [30] Giordano SH, Buzdar AU and Hortobagyi GN. Breast cancer in men. Ann Intern Med 2002; 137: 678-687.
- [31] Joshi MG, Lee AK, Loda M, Camus MG, Pedersen C, Heatley GJ and Hughes KS. Male breast carcinoma: an evaluation of prognostic factors

contributing to a poorer outcome. Cancer 1996; 77: 490-498.

- [32] Leach IH, Ellis IO and Elston CW. c-erb-B-2 expression in male breast carcinoma. J Clin Pathol 1992; 45: 942.
- [33] Luque EH and Munoz de Toro M. [Male breast carcinoma: prognostic and predictive factors related to biological behavior]. Medicina (B Aires) 1998; 58: 95-105.
- [34] Ouriel K, Lotze MT and Hinshaw JR. Prognostic factors of carcinoma of the male breast. Surg Gynecol Obstet 1984; 159: 373-376.
- [35] Rao G, Giordano SH, Liu J and McCutcheon IE. The association of breast cancer and meningioma in men and women. Neurosurgery 2009; 65: 483-489; discussion 489.
- [36] Rudlowski C, Friedrichs N, Faridi A, Fuzesi L, Moll R, Bastert G, Rath W and Buttner R. Her-2/neu gene amplification and protein expression in primary male breast cancer. Breast Cancer Res Treat 2004; 84: 215-223.
- [37] Willsher PC, Leach IH, Ellis IO, Bell JA, Elston CW, Bourke JB, Blamey RW and Robertson JF. Male breast cancer: pathological and immunohistochemical features. Anticancer Res 1997; 17: 2335-2338.
- [38] Chen X, Liu X, Zhang L, Li S, Shi Y and Tong Z. Poorer survival of male breast cancer compared with female breast cancer patients may be due to biological differences. Jpn J Clin Oncol 2013; 43: 954-963.
- [39] Adekolujo OS, Tadisina S, Koduru U, Gernand J, Smith SJ and Kakarala RR. Impact of marital status on tumor stage at diagnosis and on survival in Male Breast Cancer. Am J Mens Health 2016; [Epub ahead of print].
- [40] Gnerlich JL, Deshpande AD, Jeffe DB, Seelam S, Kimbuende E and Margenthaler JA. Poorer survival outcomes for male breast cancer compared with female breast cancer may be attributable to in-stage migration. Ann Surg Oncol 2011; 18: 1837-1844.
- [41] Hill TD, Khamis HJ, Tyczynski JE and Berkel HJ. Comparison of male and female breast cancer incidence trends, tumor characteristics, and survival. Ann Epidemiol 2005; 15: 773-780.
- [42] Jemal A, Tiwari RC, Murray T, Ghafoor A, Samuels A, Ward E, Feuer EJ, Thun MJ; American Cancer Society. Cancer statistics, 2004. CA Cancer J Clin 2004; 54: 8-29.
- [43] Nahleh ZA. Hormonal therapy for male breast cancer: A different approach for a different disease. Cancer Treat Rev 2006; 32: 101-105.
- [44] Braunstein LZ, Taghian AG, Niemierko A, Salama LW, Capuco A, Wong JS, Punglia RS, Bellon JR, MacDonald S and Harris JR. Breast Cancer Subtype, Lymph Node Involvement, and Age As Predictors of Isolated Local-Regional Recur-

rence following breast-conserving therapy. Int J Radiat Oncol Biol Phys 2016; 96: E37.

- [45] Wilkinson JB, Shah C, Amin M, Nadeau L, Shaitelman SF, Chen PY, Grills IS, Martinez AA, Mitchell CK, Wallace MF and Vicini FA. Outcomes according to breast cancer subtype in patients treated with accelerated partial breast irradiation. Clin Breast Cancer 2016; [Epub ahead of print].
- [46] Wu Q, Li J, Zhu S, Wu J, Li X, Liu Q, Wei W and Sun S. Poorer breast cancer survival outcomes in males than females might be attributable to tumor subtype. Oncotarget 2016; [Epub ahead of print].