# Case Report

# Gingival extramedullary plasmacytoma converted to multiple myeloma: a case report and systematic review of the literature

Minghao Li<sup>1\*</sup>, Cuihua Yi<sup>2\*</sup>, Xiaofang Zhang<sup>3</sup>, Xuemei Qin<sup>4</sup>, Limei Sun<sup>2</sup>, Aijun Wang<sup>2</sup>, Wendong Zhang<sup>2</sup>, Jisheng Li<sup>2</sup>

<sup>1</sup>School of Medicine, Shandong University, Jinan, PR China; Departments of <sup>2</sup>Medical Oncology, <sup>4</sup>Hematology, Cancer Center, Qilu Hospital of Shandong University, Jinan, PR China; <sup>3</sup>Department of Pathology, Qilu Hospital, Institute of Pathology, School of Medicine, Shandong University, Jinan, PR China. \*Equal contributors.

Received September 11, 2017; Accepted January 4, 2018; Epub March 15, 2018; Published March 30, 2018

Abstract: Plasma cell tumors are lymphoid malignancies characterized by uncontrolled proliferation of B cells. Localized forms of this tumor are defined as extramedullary plasmacytoma and solitary bone plasmacytoma while multiple myeloma is defined as the disseminated type. A 70-year-old female presented with a swelling on the left cheek for more than 3 years. Physical examinations revealed a mass in intraoral gingiva on the left upper mandible. Computed tomography displayed pleural effusion, abnormal soft tissue density masses around spine and ribs, behind sternum and above adrenal glands as well as an osteolytic lesion in the body of several vertebrae. The biopsy in the gingival and post-sternal masses revealed plasmacytoma and bone marrow aspiration confirmed plasma cell infiltration (>10%). A diagnosis of multiple myeloma (Stagel) converted from an initial gingival extramedullary plasmacytoma was established. The patient subsequently received 2 cycles of VAD regimen chemotherapy and the symptoms were temporarily relieved. We performed systematic reviews of literature and provided a meta-analysis of the frequency of extramedullary plasmacytoma progression to multiple myeloma. Both primary gingival extramedullary plasmacytoma and multiple myeloma with the first presentation in gingival are extremely rare, and yet for this case, we diagnosed as a primary gingival extramedullary plasmacytoma that had progressed to multiple myeloma.

Keywords: Extramedullary plasmacytoma, multiple myeloma, gingiva, pleural effusion

# Introduction

As a lymphoid neoplasm of B cells, plasma cell myeloma presents as one of the three following types: multiple myeloma, solitary plasmacytoma of bone, and extramedullary plasmacytoma [1]. Extramedullary plasmacytoma and solitary bone plasmacytoma are localized forms of this neoplasm while multiple myeloma is the disseminated type [2]. According to the updated criteria by International Myeloma Working Group [3], the diagnosis of multiple myeloma requires clonal bone marrow plasma cells ≥10% or biopsy-proven bony or extramedullary plasmacytoma and any one or more of myeloma-related clinical signs. If clonal plasma cells are absent in bone marrow, it is classified as solitary plasmacytoma, while if the percentage of bone marrow plasma cells is less 10%, it is

called plasmacytoma with low marrow involvement. The common clinical complications attributed to myeloma include hypocalcaemia, renal insufficiency, anemia, and bone lesions while solitary plasmacytomas, present solely in bone or soft tissue mass and are often localized without systematic complications [4]. Compared with multiple myeloma, extramedullary plasmacytomas could be well controlled by surgery or (with) chemotherapy and promise a better survival period, nevertheless, some extramedullary plasmacytomas do progress to multiple myeloma.

Here, we report an extremely rare and interesting case, which presented multiple myeloma accompanied by abundant pleural effusion that was putatively converted from an initial gingival extramedullary plasmacytoma. The detailed

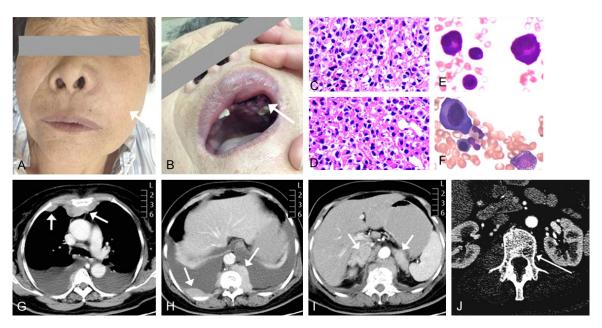

**Figure 1.** Clinical manifestations of the neoplasm. Patient pictures showing the left cheek swelling (A) and gingival mass (B). Pathology analysis revealed plasmacytoma in gingival mass (C) and post-sternal mass (D). Plasmacytoma cells were detected in pleural effusion (E) and bone marrow (F). CT scans showing pleural effusion (G, H) and abnormal soft tissue density mass (white arrow, G-I) and a typical osteolytic lesion in vertebra (J).

discussion of this case was based on systematic review of literature about this rare condition.

#### Case Presentation

A 70-year-old Chinese female was referred to our department with a swelling on the left cheek for more than 3 years (Figure 1A). The swelling dramatically enlarged in recent 3 weeks and became painful accompanied by dyspnea, right hip pain, and approximately 5 kilograms' loss in body weight. Physical examinations revealed a mass in the intraoral gingiva on the left upper mandible with tenderness (Figure 1B), and signs of abundant pleural effusion.

Computed tomography (CT) displayed: (1) a 3.5×3.0×2.0 soft tissue density mass in the gingiva on the left upper mandible; (2) pleural effusion (Figure 1G, 1H); (3) extensive abnormal soft tissue density mass around the spine and the ribs, behind the sternum and above the adrenal glands (Figure 1G-I); (4) a sporadic osteolytic lesion in the body of several vertebrae (Figure 1J). Results of blood cell counts, urine routine and erythrocyte sedimentation rates were all within normal ranges while comprehensive biochemistry showed slightly ele-

vated ALT (44 u/l) and AST (82 u/l) as well as dramatically elevated LDH (601 u/l). A tumor marker panel revealed elevated level of CA-125 (123.80 u/m), NSE (61.86 ng/ml), and SCC (1.8 ng/ml), while CEA, CYFRA21-1, and CA-199 level remained in the normal range.

A primary carcinoma or sarcoma in the gingiva with multiple metastases was initially suspected for this patient, however, biopsy and histopathology analysis both in the gingival mass and the post-sternal mass revealed plasmacytoma (**Figure 1C**, **1D**). Consistently, abundant abnormal plasma cells were found in the pleural fluid after thoracentesis (**Figure 1E**). Subsequent bone marrow aspiration confirmed bone marrow plasma cell infiltration for this patient (**Figure 1F**). Serum immunofixation electrophoresis showed a monoclonal protein [IgGtype] (2.16 g/I) with elevated  $\beta$ 2-microglobulin (2.89 mg/I) but Bence-Jones protein was negative in the urine.

Based on serum monoclonal protein, bone marrow monoclonal plasma cell infiltration (>10%) and typical osteolytic lesion in the vertebra, a diagnosis of multiple myeloma (Stage I) was established and the patient was then transferred to the Department of Hematology for further treatment. The symptom of dyspnea

Table 1. Reported cases of gingival primary plasmacytoma in literature

Publication year	Age	Gender	Primary manifestations	Treatment	Progression
1968 [32]	16	М	The gum grew gradually and constantly without pain along the lower canines for about one year and gingivitis involving both jaws	Gingivectomy	No bone lesion was found in radiographic examination.
1982 [33]	62	М	An asymptomatic red spongy lesion involved the labial gingiva and alveolar mucosa grew slowly for more than three years	Surgery excision	No evidence of multiple myeloma found
1995 [34]	28	М	CyA-induced gingival overgrowth was revealed one year after renal transplantation and the lesion had increased progressively in size one year later,	Stopping the use of CyA; & immunosuppressive treatment	Local control
2005 [35]	54	F	A painless swelling of right shoulder, and redness and swelling of gingiva six months later	Chemotherapy with vincristine, doxorubicin, and dexamethasone	No evidence of multiple myeloma found in repeat extensive workup
2007 [36]	54	F	A purplenodule in the vestibular area of left maxillary canine for more than two months	Radiotherapy	Local control for more than 11 months
2012 [37]	65	F	A swelling in the posterior triangle of the neck near the thoracic outlet for 4 months and a swelling in the lower left anterior gingival region below the upper maxillary canine for two months.	Refused to take any treatment.	No sign of multiple myeloma found initially. After one year, the patient developed into multiple myeloma and died 3 months later.
2012 [26]	52	М	A painless, gingival mass for three months.	Radiotherapy followed by conditioning chemo- therapy	Regression of the oral lesion
2014 [38]	65	F	A growth in lower jaw front teeth region for four months	Some naturotherapy treatments	The patient died one year later due to cardiac arrest without progression to multiple myeloma
2014 [39]	63	M	An evolving swelling in the maxilla with involvement of palate and gingiva for about six months	Chemotherapy with lenalidomide and dexamethasone	Recurrence of oral lesion two months later

was relieved after bilateral pleural effusion drainage and her left cheek swelling and right hip pain was dramatically relieved after 2 cycles of chemotherapy with VAD regimen. Six months later the patient died due to respiratory failure.

#### Discussion

To our knowledge, only 9 cases of primary plasmacytoma of the gingiva could be found in literature (**Table 2**) and 3 other cases presented the gingival manifestation as the first sign of multiple myeloma. These cases were rarely reported yet our case was unique among them. Thus we based our discussion on systematic review about gingival plasmacytoma and gingival presentation of multiple myeloma.

According to the data from the Surveillance, Epidemiology and End Results Program (1992-2004) [5], the incidence of multiple myeloma, solitary plasmacytoma of bone, and extramedullary plasmacytoma is 53.5, 1.5, and 1.0 per million respectively and men are predominant. Extramedullary plasmacytoma of soft tissue represents the rarest entity among plasmacytomas and it arises predominantly in the head and neck, particularly the upper aero-digestive

tract [6-8]. In retrospective research based on literature review, 82.2% of extramedullary plasmacytoma was found in the upper aero-digestive tract, among which the nasal cavity or paranasal sinus was mostly involved, and the rest were commonly in the gastrointestinal tract [9].

Primary extramedullary plasmacytomas involving gingiva are extremely rare and only presented in series of case reports (Table 1). Gingival extramedullary plasmacytomas in the literature date back to 1964. In an early comprehensive review about extramedullary plasmacytoma in the head and neck region, at least 150 cases had been reported prior to its publication and 9 of them presented in the maxilla or gingiva, but details were not provided [8]. The reported cases in Table 1 were summarized from a thorough search of the English literature. All of the listed 9 cases had presented a relatively long term history of oral manifestation and most of them had good local control by surgery or chemotherapy. However, it should be noted that the diagnostic criteria in the time of the early reports varied from our current system. In fact, with the development of new investigation technology, such as 18F-fluorodeoxyglucose positron emission tomography (FDG-PET) [10],

**Table 2.** Summary of the rate of conversion of extramedullary plasmacytoma to multiple myeloma in the literature

First Author	Publication year	Population	Number of extramedullary plasmacytoma cases	Progression to multiple myeloma
Wiltshaw, E. [40]	1976	British	44	18 (40.9%)
Corwin, J. [41]	1979	American	12	2 (16.7%)
Harwood, A. R. [42]	1981	Canadian	14	2 (14.3%)
Bush, S. E. [43]	1981	Mexican	10	2 (20%)
Kapadia, S. B. [44]	1982	American	16	4 (25.0%)
Knowling, M. A. [45]	1983	Canadian	25	2 (8%)
Mayr, N. A. [46]	1990	Canadian	13	3 (23%)
Brinch, L. [47]	1990	Norwegian	18	2 (11.1%)
Soesan, M. [48]	1992	Italian	35	1 (2.9%)
Holland, J. [49]	1992	American	14	5 (35.7%)
Galieni, P. [50]	1995	Italian	22	3 (13.6%)
Shih, L. Y. [51]	1995	Chinese	10	1 (10.0%)
Bolek, T. W. [52]	1996	American	9	3 (33%)
Susnerwala, S. S. [25]	1997	British	25	2 (8%)
Liebross, R. H. [53]	1999	American	22	7 (31.8%)
Alexiou, C. [9]	1999	Germany	7	0 (0%)
Galieni, P. [54]	2000	Italian	47	7 (14.9%)
Tsang, R. W. [55]	2001	Canadian	14	2 (14.3%)
Strojan, P. [24]	2002	Slovenia	26	2 (7.7%)
Kremer, M. [14]	2005	Germany	25	0 (0%)
Ozsahin, M. [31]	2006	Switzerland	52	18 (34.6%)
Kilciksiz, S. [30]	2008	Turkish	23	3 (13.4%)
Suh, Y. G. [56]	2012	South Korea	16	3 (18.8%)
Baghmar, S. [57]	2012	Switzerland	8	1 (12.5%)
Katodritou, E. [11]	2014	Greek	32	5 (15.6%)

the diagnosis of suspected solitary plasmacytoma might be modified to multiple myeloma after the sensitive assessment of systematic involvement.

Compared to solitary plasmacytoma of bone, the extramedullary plasmacytoma has a reduced chance to evolve to multiple myeloma [11, 12]. However, the precise proportion of tumor evolution was unclear, hence we provided a meta-analysis (Figure 2) based on the literature concerning the progression of extramedullary plasmacytoma using the extracted data in Table 1. The calculations and data plots were all conducted by package of "meta" written in R [13]. The rates of conversion to multiple myeloma varied from 0% to 40.9% in single study and showed great heterogeneity except in North America subgroup, which might be partly attributed to inconsistent criteria and various treatments. In the study of Kremer, M. et al. [14], none of 25 extramedullary plasmacytomas evolved to multiple myeloma and, based on immunohistochemical analysis, they found that extramedullary plasmacytoma and multiple myeloma had biological differences since the universal lack of cyclin D1 expression and the frequent absence of CD56 in extramedullary plasmacytoma. Collectively, the pooled proportion of progress was 15% in random effect model, higher in North America (18%) and lower in Europe (13% in random effect model).

One the other hand, multiple myeloma could present with extramedullary plasmacytoma, which could be achieved by local growth, hematogenous spread, or could be triggered by invasive surgical procedures [15]. In a longitudinal study including 1003 multiple myeloma patients, 13% of them had extramedullary plasmacytoma and this involvement confered a poorer prognosis [16]. In a study of 958 patients

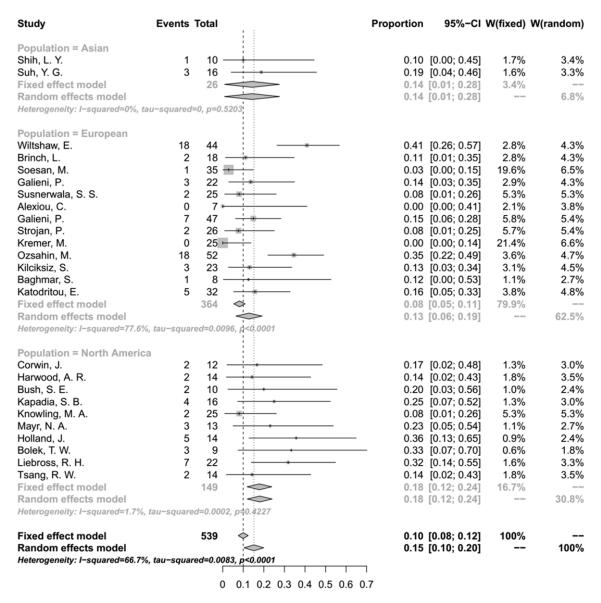

Figure 2. Meta-analysis of the chance of extramedullary plasmacytoma progression to multiple myeloma.

with multiple myeloma, 58 (6%) of them had pleural effusions [17]. Oral cavity involvement was more common in advanced multiple myeloma. In 1953 Bruce and Royer reviewed 59 patients with multiple myeloma and found 17 of them exhibited evidence of myeloma in the jaws, of which all but one were general skeletal involvement [18]. In 1984, Epstein et al. detected 14.1% of 783 cases of multiple myeloma presented maxillofacial manifestations [19]. Lambertenghi-Deliliers et al. evaluated a lower incidence (5.18% of 193 patients) of alterations of the maxilla and mandible in multiple myeloma [20]. The common features of the above series are that the mandible was

more frequently involved than the maxilla and most patients with oral manifestation had extensive skeletal involvement [18-20].

There are few case reports demonstrating gingival manifestation as the first sign of multiple myeloma [21-23]. In the report by Lee SH et al. the first case of a 55-year-old man had a painful and progressively enlarged mass in the left lower posterior edentulous area started approximately 2 months previously, and relapsed 10 months later; the second case of 53-year-old woman had a history of bone pain for 6 months and was hospitalized for gingival swelling and bleeding in the left lower premolar

and molar area for several days [21]. The case of a 52-year-old man reported by Shah, Ajaz et al. showed a chief complaint of right sided maxillary gingival mass with hypermobility of the adjacent teeth for 10 days [22]. Dabell M. et al. presented a unique case of multiple myeloma presenting as gingival swelling with the jaw being the only bone affected at diagnosis [23]. These reported cases above all showed osteolytic lesions around their gingival mass, indicating a local growth of the neoplasm from the jaw bone instead of hematogenous spread.

Compared with cases of gingival manifestation of multiple myeloma, however, our cases presented several distinct features: first, the gingival mass of our case was noticed more than two years before referral; second, no bone lesion around the gingival mass was detected in CT; finally, the biopsy results and other work-up were compatible with an early stage of multiple myeloma (Stage I). Thus, we tend to consider this case as a primary gingival extramedullary plasmacytoma which evolved to multiple myeloma.

In histology, the well-differentiated plasmacytoma is featured by a homogeneous population of differentiated plasma cells [14, 24, 25]. However, the poorly differentiated plasmacytoma presents a mixture of plasma blasts, immature binucleateplasma cells, and mature plasma cells, which might be confused with plasmablastic lymphoma and their complete overlap in immunohistochemistry [26, 27]. For extramedullary plasmacytoma of the head and neck region, radiotherapy could improve its overall survival [28, 29]. According to a retrospective study of 67 patients, the 5- and 10-year disease-free survival rates of extramedullary plasmacytoma of the head and neck were 56% and 54%, respectively [29]. However, the prognosis of progressed extramedullary plasmacytoma was as poor as multiple myeloma [11, 30, 31].

### Conclusion

To summarize, we presented an unusual case of multiple myeloma and due to the long history of her gingival mass and the fact of the low chance of gingival involvement of multiple myeloma, especially for early stage multiple myeloma, we diagnosed as a primary gingival extramedullary plasmacytoma that had pro-

gressed to multiple myeloma. Our systematic literature review also provided a comprehensive and meaningful review for this field.

## Acknowledgements

This work was supported by National Natural Science Foundation of China (81201934) and Shandong Province Young and Middle-Aged Scientists Research Awards Fund (BS2009YY-040).

Written informed consent was obtained from the son of the patient for publication of this Case report and any accompanying images. A copy of the written consent is available for review by the Editor of this journal.

#### Disclosure of conflict of interest

None.

Address correspondence to: Dr. Jisheng Li, Department of Medical Oncology, Cancer Center, Qilu Hospital of Shandong University, 107 Wenhua Xi Road, Jinan 250012, PR China. Tel: 86-531-82169841; E-mail: lijisheng@gmail.com

#### References

- [1] Harousseau JL, Dreyling M and Group EGW. Multiple myeloma: ESMO clinical practice guidelines for diagnosis, treatment and follow-up. Ann Oncol 2010; 21 Suppl 5: v155-157.
- [2] Palumbo A, Avet-Loiseau H, Oliva S, Lokhorst HM, Goldschmidt H, Rosinol L, Richardson P, Caltagirone S, Lahuerta JJ, Facon T, Bringhen S, Gay F, Attal M, Passera R, Spencer A, Offidani M, Kumar S, Musto P, Lonial S, Petrucci MT, Orlowski RZ, Zamagni E, Morgan G, Dimopoulos MA, Durie BG, Anderson KC, Sonneveld P, San Miguel J, Cavo M, Rajkumar SV and Moreau P. Revised international staging system for multiple myeloma: a report from International Myeloma Working Group. J Clin Oncol 2015; 33: 2863-2869.
- [3] Rajkumar SV, Dimopoulos MA, Palumbo A, Blade J, Merlini G, Mateos MV, Kumar S, Hillengass J, Kastritis E, Richardson P, Landgren O, Paiva B, Dispenzieri A, Weiss B, LeLeu X, Zweegman S, Lonial S, Rosinol L, Zamagni E, Jagannath S, Sezer O, Kristinsson SY, Caers J, Usmani SZ, Lahuerta JJ, Johnsen HE, Beksac M, Cavo M, Goldschmidt H, Terpos E, Kyle RA, Anderson KC, Durie BG and Miguel JF. International Myeloma Working Group updated criteria for the diagnosis of multiple myeloma. Lancet Oncol 2014; 15: e538-548.

- [4] Soutar R, Lucraft H, Jackson G, Reece A, Bird J, Low E, Samson D; Guidelines Working Group of the UK Myeloma Forum; British Committee for Standards in Haematology; British Society for Haematology. Guidelines on the diagnosis and management of solitary plasmacytoma of bone and solitary extramedullary plasmacytoma. Br J Haematol 2004; 124: 717-726.
- [5] Dores GM, Landgren O, McGlynn KA, Curtis RE, Linet MS and Devesa SS. Plasmacytoma of bone, extramedullary plasmacytoma, and multiple myeloma: incidence and survival in the United States, 1992-2004. Br J Haematol 2009; 144: 86-94.
- [6] Gerry D and Lentsch EJ. Epidemiologic evidence of superior outcomes for extramedullary plasmacytoma of the head and neck. Otolaryngol Head Neck Surg 2013; 148: 974-981.
- [7] Woodruff RK, Whittle JM and Malpas JS. Solitary plasmacytoma. I: extramedullary soft tissue plasmacytoma. Cancer 1979; 43: 2340-2343.
- [8] Helmus C. Extramedullary plasmacytoma of the head and neck. Laryngoscope 1964; 74: 553-559.
- [9] Alexiou C, Kau RJ, Dietzfelbinger H, Kremer M, Spiess JC, Schratzenstaller B and Arnold W. Extramedullary plasmacytoma: tumor occurrence and therapeutic concepts. Cancer 1999; 85: 2305-2314.
- [10] Kim PJ, Hicks RJ, Wirth A, Ryan G, Seymour JF, Prince HM and Mac Manus MP. Impact of 18F-fluorodeoxyglucose positron emission tomography before and after definitive radiation therapy in patients with apparently solitary plasmacytoma. Int J Radiat Oncol Biol Phys 2009; 74: 740-746.
- [11] Katodritou E, Terpos E, Symeonidis AS, Pouli A, Kelaidi C, Kyrtsonis MC, Kotsopoulou M, Delimpasi S, Christoforidou A, Giannakoulas N, Viniou NA, Stefanoudaki E, Hadjiaggelidou C, Christoulas D, Verrou E, Gastari V, Papadaki S, Polychronidou G, Papadopoulou A, Giannopoulou E, Kastritis E, Kouraklis A, Konstantinidou P, Anagnostopoulos A, Zervas K and Dimopoulos MA. Clinical features, outcome, and prognostic factors for survival and evolution to multiple myeloma of solitary plasmacytomas: a report of the Greek myeloma study group in 97 patients. Am J Hematol 2014; 89: 803-808.
- [12] Kilciksiz S, Karakoyun-Celik O, Agaoglu FY and Haydaroglu A. A review for solitary plasmacytoma of bone and extramedullary plasmacytoma. ScientificWorldJournal 2012; 2012: 895765.
- [13] R Core Team. R: A language and environment for statistical computing. R Foundation for Statistical Computing, Vienna, Austria. Journal 2012.

- [14] Kremer M, Ott G, Nathrath M, Specht K, Stecker K, Alexiou C, Quintanilla-Martinez L and Fend F. Primary extramedullary plasmacytoma and multiple myeloma: phenotypic differences revealed by immunohistochemical analysis. J Pathol 2005; 205: 92-101.
- [15] Blade J, Fernandez de Larrea C, Rosinol L, Cibeira MT, Jimenez R and Powles R. Soft-tissue plasmacytomas in multiple myeloma: incidence, mechanisms of extramedullary spread, and treatment approach. J Clin Oncol 2011; 29: 3805-3812.
- [16] Varettoni M, Corso A, Pica G, Mangiacavalli S, Pascutto C and Lazzarino M. Incidence, presenting features and outcome of extramedullary disease in multiple myeloma: a longitudinal study on 1003 consecutive patients. Ann Oncol 2010; 21: 325-330.
- [17] Kintzer JS Jr, Rosenow EC 3rd and Kyle RA. Thoracic and pulmonary abnormalities in multiple myeloma. A review of 958 cases. Arch Intern Med 1978; 138: 727-730.
- [18] Bruce KW and Royer RQ. Multiple myeloma occurring in the jaws; a study of 17 cases. Oral Surg Oral Med Oral Pathol 1953; 6: 729-744.
- [19] Epstein JB, Voss NJ and Stevenson-Moore P. Maxillofacial manifestations of multiple myeloma. An unusual case and review of the literature. Oral Surg Oral Med Oral Pathol 1984; 57: 267-271.
- [20] Lambertenghi-Deliliers G, Bruno E, Cortelezzi A, Fumagalli L and Morosini A. Incidence of jaw lesions in 193 patients with multiple myeloma. Oral Surg Oral Med Oral Pathol 1988; 65: 533-537.
- [21] Lee SH, Huang JJ, Pan WL and Chan CP. Gingival mass as the primary manifestation of multiple myeloma: report of two cases. Oral Surg Oral Med Oral Pathol Oral Radiol Endod 1996; 82: 75-79.
- [22] Shah A, Ali A, Latoo S and Ahmad I. Multiple myeloma presenting as gingival mass. J Maxillofac Oral Surg 2010; 9: 209-212.
- [23] Dabell M, Oda D and Thompson RE. Primary lesion of multiple myeloma presenting as gingival swelling. J Oral Maxillofac Pathol 2012; 16: 425-427.
- [24] Strojan P, Soba E, Lamovec J and Munda A. Extramedullary plasmacytoma: clinical and histopathologic study. Int J Radiat Oncol Biol Phys 2002; 53: 692-701.
- [25] Susnerwala SS, Shanks JH, Banerjee SS, Scarffe JH, Farrington WT and Slevin NJ. Extramedullary plasmacytoma of the head and neck region: clinicopathological correlation in 25 cases. Br J Cancer 1997; 75: 921-927.
- [26] Ponniah I and Rajan S. Plasmablastic extramedullary plasmacytoma. Indian J Pathol Microbiol 2012; 55: 104-106.

- [27] Kane S, Khurana A, Parulkar G, Shet T, Prabhash K, Nair R and Gujral S. Minimum diagnostic criteria for plasmablastic lymphoma of oral/sinonasal region encountered in a tertiary cancer hospital of a developing country. J Oral Pathol Med 2009; 38: 138-144.
- [28] Sasaki R, Yasuda K, Abe E, Uchida N, Kawashima M, Uno T, Fujiwara M, Shioyama Y, Kagami Y, Shibamoto Y, Nakata K, Takada Y, Kawabe T, Uehara K, Nibu K and Yamada S. Multi-institutional analysis of solitary extramedullary plasmacytoma of the head and neck treated with curative radiotherapy. Int J Radiat Oncol Biol Phys 2012; 82: 626-634.
- [29] Creach KM, Foote RL, Neben-Wittich MA and Kyle RA. Radiotherapy for extramedullary plasmacytoma of the head and neck. Int J Radiat Oncol Biol Phys 2009; 73: 789-794.
- [30] Kilciksiz S, Celik OK, Pak Y, Demiral AN, Pehlivan M, Orhan O, Tokatli F, Agaoglu F, Zincircioglu B, Atasoy BM, Ozseker N, Yersal O, Niang U, Haydaroglu A; Turkish Oncology Group-Sarcoma Working Party. Clinical and prognostic features of plasmacytomas: a multicenter study of Turkish Oncology Group-Sarcoma Working Party. Am J Hematol 2008; 83: 702-707.
- [31] Ozsahin M, Tsang RW, Poortmans P, Belkacemi Y, Bolla M, Dincbas FO, Landmann C, Castelain B, Buijsen J, Curschmann J, Kadish SP, Kowalczyk A, Anacak Y, Hammer J, Nguyen TD, Studer G, Cooper R, Sengoz M, Scandolaro L and Zouhair A. Outcomes and patterns of failure in solitary plasmacytoma: a multicenter Rare Cancer Network study of 258 patients. Int J Radiat Oncol Biol Phys 2006; 64: 210-217.
- [32] Martinelli C and Rulli MA. Primary plasmacytoma of soft tissue (gingiva). Report of a case. Oral Surg Oral Med Oral Pathol 1968; 25: 607-609.
- [33] Peison B, Benisch B and Coopersmith EG. Primary plasmacytoma of the gingiva. J Oral Maxillofac Surg 1982; 40: 588-589.
- [34] Pan WL, Chan CP, Huang CC, Lai MK, Ju YR and Hsueh C. Primary extramedullary plasmacytoma in cyclosporine-induced gingival overgrowth. A case report. J Periodontol 1995; 66: 804-807.
- [35] Lou Y, Jin J and Tong X. A patient of extramedullary cutaneous and gingival plasmacytomas. Eur J Haematol 2005; 75: 171.
- [36] Moshref M, Mashhadi-Abbass F, Sargolzaei S and Nafarzadeh S. Extramedullary plasmacytoma of the gingiva. Arch Iran Med 2007; 10: 91-93.
- [37] Kaler A, Shankar A and Jena M. Extramedullary plasmacytoma of soft tissues and gingiva. Online J Health Allied Sci 2012; 11.
- [38] Nair SK, Faizuddin M, D J, Malleshi SN and Venkatesh R. Extramedullary plasmacytoma of

- gingiva and soft tissue in neck. J Clin Diagn Res 2014; 8: ZD16-18.
- [39] Romano A, Marescalco MS, Liardo C, Villari L, Vetro C, Conticello C, Di Raimondo F, Ferlito S. Oral lesion as unusual first manifestation of multiple myeloma: case reports and review of the literature. Case Rep Hematol 2014; 2014: 529452.
- [40] Wiltshaw E. The natural history of extramedullary plasmacytoma and its relation to solitary myeloma of bone and myelomatosis. Medicine (Baltimore) 1976; 55: 217-238.
- [41] Corwin J and Lindberg RD. Solitary plasmacytoma of bone vs. extramedullary plasmacytoma and their relationship to multiple myeloma. Cancer 1979; 43: 1007-1013.
- [42] Harwood AR, Knowling MA and Bergsagel DE. Radiotherapy of extramedullary plasmacytoma of the head and neck. Clin Radiol 1981; 32: 31-36.
- [43] Bush SE, Goffinet DR and Bagshaw MA. Extramedullary plasmacytoma of the head and neck. Radiology 1981; 140: 801-805.
- [44] Kapadia SB, Desai U and Cheng VS. Extramedullary plasmacytoma of the head and neck. A clinicopathologic study of 20 cases. Medicine (Baltimore) 1982; 61: 317-329.
- [45] Knowling MA, Harwood AR and Bergsagel DE. Comparison of extramedullary plasmacytomas with solitary and multiple plasma cell tumors of bone. J Clin Oncol 1983; 1: 255-262.
- [46] Mayr NA, Wen BC, Hussey DH, Burns CP, Staples JJ, Doornbos JF and Vigliotti AP. The role of radiation therapy in the treatment of solitary plasmacytomas. Radiother Oncol 1990; 17: 293-303.
- [47] Brinch L, Hannisdal E, Abrahamsen AF, Kvaloy S and Langholm R. Extramedullary plasmacytomas and solitary plasma cell tumours of bone. Eur J Haematol 1990; 44: 132-135.
- [48] Soesan M, Paccagnella A, Chiarion-Sileni V, Salvagno L, Fornasiero A, Sotti G, Zorat PL, Favaretto A and Fiorentino M. Extramedullary plasmacytoma: clinical behaviour and response to treatment. Ann Oncol 1992; 3: 51-57.
- [49] Holland J, Trenkner DA, Wasserman TH and Fineberg B. Plasmacytoma. Treatment results and conversion to myeloma. Cancer 1992; 69: 1513-1517.
- [50] Galieni P, Cavo M, Avvisati G, Pulsoni A, Falbo R, Bonelli MA, Russo D, Petrucci MT, Bucalossi A and Tura S. Solitary plasmacytoma of bone and extramedullary plasmacytoma: two different entities? Ann Oncol 1995; 6: 687-691.
- [51] Shih LY, Dunn P, Leung WM, Chen WJ and Wang PN. Localised plasmacytomas in Taiwan: comparison between extramedullary plasmacytoma and solitary plasmacytoma of bone. Br J Cancer 1995; 71: 128-133.

# Gingival extramedullary plasmacytoma converted to multiple myeloma

- [52] Bolek TW, Marcus RB Jr. and Mendenhall NP. Solitary plasmacytoma of bone and soft tissue. Int J Radiat Oncol Biol Phys 1996; 36: 329-333.
- [53] Liebross RH, Ha CS, Cox JD, Weber D, Delasalle K and Alexanian R. Clinical course of solitary extramedullary plasmacytoma. Radiother Oncol 1999; 52: 245-249.
- [54] Galieni P, Cavo M, Pulsoni A, Avvisati G, Bigazzi C, Neri S, Caliceti U, Benni M, Ronconi S and Lauria F. Clinical outcome of extramedullary plasmacytoma. Haematologica 2000; 85: 47-51.
- [55] Tsang RW, Gospodarowicz MK, Pintilie M, Bezjak A, Wells W, Hodgson DC and Stewart AK. Solitary plasmacytoma treated with radiotherapy: impact of tumor size on outcome. Int J Radiat Oncol Biol Phys 2001; 50: 113-120.

- [56] Suh YG, Suh CO, Kim JS, Kim SJ, Pyun HO and Cho J. Radiotherapy for solitary plasmacytoma of bone and soft tissue: outcomes and prognostic factors. Ann Hematol 2012; 91: 1785-1793
- [57] Baghmar S, Mohanti BK, Sharma A, Kumar L, Prakash G, Kumar S, Gupta R, Kumar R and Raina V. Solitary plasmacytoma: 10 years' experience at All India Institute of Medical Sciences, New Delhi. Leuk Lymphoma 2013; 54: 1665-1670.