

Case Report

Early recognition and management of pulmonary embolism related to mycoplasma pneumoniae infections in children: two case reports and literature review

Xiling Wu^{1*}, Min Yang^{1,2*}, Lei Wu^{1*}, Beilei Cheng¹, Zhimin Chen¹

¹Department of Pulmonology, Children's Hospital, Zhejiang University School of Medicine, Hangzhou, P. R. China; ²Department of Pediatrics, Sanmen People's Hospital, Sanmen, P. R. China. *Equal contributors and co-first authors.

Received November 24, 2017; Accepted May 4, 2018; Epub July 15, 2018; Published July 30, 2018

Abstract: Objective: To explore the clinical characteristics and risk factors of mycoplasma pneumoniae (MP) infections complicated by pulmonary embolism in children. Methods: We report two cases of MP infections complicated by pulmonary embolism (PE). We also reviewed all reports of pulmonary emboli resulting from MP infections in the past fifteen years. Results: Two children with PE were enrolled: a 9-year-old girl presented with bloody effusion and hemoptysis and a 7-year-old boy with chest pain and hemoptysis. We found 7 case reports of MP infection with PE. Nine cases aged from 6 to 13 years were reported in the past 15 years, of which 7 cases were male and 2 female. Five patients had chest pain, three had hemoptysis, and two had bloody pleural effusions. Four patients had emboli in the veins of their lower limbs. The D-dimer levels were increased significantly in all patients. Anti-cardiolipin antibodies of seven cases were positive. Conclusion: MP infection may lead to a hyper-coagulative state and potential to thrombosis because of autoantibodies especially antiphospholipid antibodies. Early diagnosis with anti-coagulation and thrombolysis treatment actively is the key to a better prognosis.

Keywords: Mycoplasma, pneumonia, embolism, antiphospholipid antibodies, thrombolysis

For children, mycoplasma pneumonia (MP) is a common cause of community-acquired pneumonia but pulmonary embolism (PE) is uncommon. There are few case reports associating MP infection with the development of pulmonary embolism. Because of its vague symptoms and relative rarity, pediatric PE remains a clinical problem for clinicians [1]. In this article, we report two cases of MP infection complicated by pulmonary embolization diagnosed in our hospital. We also reviewed all reports of pulmonary emboli from MP infections in the past fifteen years. The aim is to explore the clinical characteristics and risk factors of PE associated with MP infection.

Case report

Case 1

A previously healthy 9-year-old girl presented with a history of 2 weeks of fever and cough.

Prior to admission, the chest radiograph revealed right middle and lower lobe consolidation with effusion. She received intravenous azithromycin for two courses of treatment but still had fever and cough. Upon admission she was in moderate respiratory distress with a respiratory rate of 42 breaths/minute. Pulse oximetry measurements were 95% under oxygenation by nasal catheter. Upon chest examination she had decreased bronchial breath sounds, crackles in the right lung field and dullness to percussion. Her initial laboratory tests showed the following: hemoglobin 10.4 g/dL, white cell count $15.35 \times 10^9/L$, platelet count $200 \times 10^9/L$, and CRP of 22 mg/L. MP-specific immunoglobulin (Ig) M and IgG levels were elevated by ELISA (anti-Mycoplasma pneumoniae antibody test kit, SERODIA-MYCO II). Sputum viral antigen detection and bacterial cultures were negative, and a tuberculin skin test (PPD) was non-reactive. The anti-nuclear antibodies

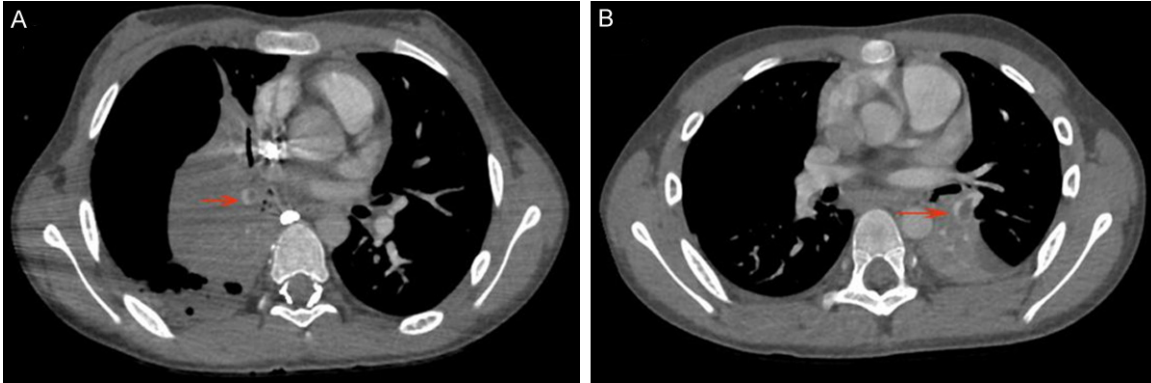

Figure 1. CTA of the two cases. A. Pulmonary emboli in branches of the right lower pulmonary artery (arrow) and an encapsulated hydro-pneumothorax; B. Pulmonary emboli in the distal branches of the left lower pulmonary artery (arrow) and left lower lobe consolidation.

test was negative. A chest ultrasound revealed a persisting pleural effusion. A thoracentesis was performed for three times. The pleural effusion was dark red with pH7.38; white cell count, $140000/\text{mm}^3$; glucose, 1.87 mmol/l ; protein, 30.4 g/l ; and lactate dehydrogenase, 2100 U/L . The patient received intravenous piperacillin and vancomycin for possible bacterial infection and methylprednisolone for anti-inflammation. On day 5 of her admission to our hospital, her temperature normalized but she presented with hemoptysis. On day 9, a bronchoscopy examination showed there was bloody fluid in the lumen of the right lower branch. On day 14 she had multi-detector CT pulmonary angiography (CTA). The CTA showed pulmonary emboli in branches of the right lower pulmonary artery and an encapsulated hydro-pneumothorax (**Figure 1A**). D-dimer levels were elevated to 9.96 mg/L . She was given intravenous heparin to maintain activated partial thromboplastin time twice that of the control; this subsequently was changed to warfarin to maintain the international normalized ratio (INR) between 2 and 3 for 3 months. CTA showed that the thrombus resolved within three months.

Case 2

A 7-year-old boy was admitted to our hospital with a history of fever and cough for 18 days and hemorrhage for 1 day. Upon admission his respiratory rate was 42 breaths/minute, and his temperature was 39.2 C . His pulse oximetry measurement was 95%. Upon chest examination, he had decreased bronchial breath sounds in the left lung field. His initial laboratory tests showed the following: white cell count

$8.32 \times 10^9/\text{L}$, hemoglobin 11.1 g/dL , platelet count $412 \times 10^9/\text{L}$, and CRP 22 mg/L . His chest radiography showed left lower lobe consolidation with effusion. MP-specific immunoglobulin M was positive. He received intravenous azithromycin for the MP infection and methylprednisolone for inflammation. He had chest pain and was short of breath four days prior to admission to our hospital. He received intravenous cefuroxime and gamma globulin. Two days prior to admission to our hospital his chest pain and cough were relieved. However he had hemoptysis the day before so he was transferred to our hospital. D-dimer levels were elevated to 9 mg/L . A CTA showed pulmonary emboli in the distal branches of the left lower pulmonary artery (**Figure 1B**). He had Wolff Parkinson White syndrome and a small amount of pericardial effusion. His pleural effusion had resolved. He had a second course of intravenous azithromycin. On day 2 of admission to our hospital, his temperature decreased to a normal temperature. He was given intravenous heparin, which was later replaced by oral warfarin for 3 months. The CTA showed that the thrombus resolved, and the range of lung consolidation was reduced three months later. The two cases had no significant family history, specifically anything suggesting thromboembolic disease, or tuberculosis contact. Other causes of thrombophilia such as protein C deficiency, anti-thrombin deficiency, elevated level of factor VIII clotting activity, dysfibrinogenemia, and hyperhomocysteinemia were excluded.

Literature review and discussion

By searching the China Hospital Knowledge Database on the China National Knowledge

Pulmonary embolism related to mycoplasma pneumoniae infections

Table 1. The clinical features of the laboratory results and therapy of nine cases PE

Patient	Age/sex	Symptoms			Pleural effusion	D-dimor (mg/L)	Anti-phospholipid antibodies	Protein C/S acitivity	Imagology	Time of PE	Other embolism	Therapy	Reference
		Short of breath	Chest pain	Hemoptysis									
1	Six/M	+ (at the third week)	-	-	As mall amount of pleural effusion	Unknown	Anti-cardiolipin antibody and lupus anticoagulant positive	C decreased	CTA: a small thrombus in the right pulmonary artery	The third week	The superficial femoral vein	Heparin and orally anti-coagulated	2007, the United Kingdom [2]
2	Thirteen/M	+	-	-	Uncomplicated effusion	>55.8	Anti-cardiolipin antibody and lupus anticoagulant positive	C normal, S decreased to 20%	CTA: pulmonary emboli in the main and distal branches of the right pulmonary artery	The third week	Theleft popliteal vein	Warfarin for 7 months	2009, America [3]
3	Six/M	+	+	-	Bloody effusion	14.81	Anti-cardiolipin antibody positive	C decreased to 60%	CTA: the branch of left lower bronchial artery partially obstructed	The third week	-	Warfarin for 5months	2012, China [4]
4	Twelve/F	Fever gone with paradoxical tachypnea	+	-	Pleurisy	44.9	Anti-cardiolipin antibody positive	Undetected	lung ventilation perfusion imaging: segmental perfusion defect in the left lung	The second week	Two separated thrombi in deep veins	Warfarin for six months	2013, China [5]
5	Six/M	+	+	-	-	5.25	Positive	C decreased to 55%	CTA: the right pulmonary artery and the branch of left lower bronchial artery partially obstructed	The third week	Left lateral iliac artery, femoral vein and great saphenous vein	Warfarin for seven months	2014, China [6]
6	Nine/M	Fever gone with paradoxical tachypnea	+	+	Small amount	8.9	Anti-cardiolipin and β2GI antibody positive	C normal	CTA: thrombus in the right pulmonary artery	The fourth week	-	Warfarin for three months	2015, China [7]
7	Seven/M	+	-	-	Small amount	4.38	Anti-cardiolipin β2GI antibody and lupus anticoagulant positive	C normal	CTA: thrombus in double lower pulmonary arteries	The second week	-	Warfarin for 3 months	2015, China [8]
8	Nine/F	+	-	+	Bloody effusion	9.96	Undetected	Undetected	CTA: thrombus in the right lower pulmonary artery	The fourth week	-	Warfarin for 3 months	2016, China
9	Seven/M	+	+	+	Small amount	9.20	Undetected	Undetected	CTA: thrombus in distal branches of the left lower pulmonary artery	The third week	-	Warfarin for 3 months	2016, China

Notes: + representative positive, - representative negative, M representative male, F representative female, β2GIanti representative β2 glycoprotein I, CTA representative CT pulmonary angiography.

Pulmonary embolism related to mycoplasma pneumoniae infections

Table 2. Positive clinical features and examination results of nine cases MP

Short of breath	Chest pain	Hemoptysis	Bloody effusion	D-dimer increased	Anti-phospholipid antibodies positive	Protein C/S activity decreased	Other embolism
100% (9/9)	56% (5/9)	33% (3/9)	22% (2/9)	100% (9/9)	100% (7/7)	67% (4/6)	44% (4/9)

Infrastructure Web (CNKI-CHKD) and PubMed between 2002 and 2017, we found 7 case reports of MP infection with PE. We retrospectively analyzed symptoms, signs, laboratory results, CTA results, and follow-up examinations of the nine patients (**Table 1**). The male to female ratio was 7:2. The age of these patients ranged from six to thirteen years, with an average of 8.3 years. All the patients had fever, cough and shortness of breath. Five patients had chest pain, three with hemoptysis, and two had bloody pleural effusions. Four patients had emboli in the veins of their lower limbs. The D-dimer levels were increased significantly in all children. Anti-cardiolipin antibodies of seven cases were positive, three cases had low protein C activity, and one case had low protein S activity (**Table 2**).

MP has been known to cause a wide variety of extra-pulmonary diseases with unknown pathomechanisms. They can be classified according to the three possible pathomechanisms: (1) a direct type (2) an indirect type (3) a vascular occlusion type. The incidence of PE due to MP infection is very low. We only found 7 case reports of MP infection with PE in the medical literature. Some patients may have been misdiagnosed because of their vague or subtle symptoms that mimic other pulmonary diseases. Paul G reported that the prevalence of PE among pediatric patients may be higher than previously reported with increased use of advanced imaging studies such as pulmonary CT angiography [1]. Kritsaneepaiboon and Victoria reported PE prevalence in children who underwent CTA for clinically suspected PE ranged from 14% to 15.5% in recent articles [9].

The incidence of PE is higher in boys than in girls. All the patients had refractory MP pneumonia. They are primary and middle school students. Classically, PE in children presents with pleuritic chest pain, hemoptysis, and tachypnea. Of note, tachypnea is an important indicator of PE in all pediatric patients. Those patients with paradoxical tachypnea should be suspected of PE with fever gone. If a patient had bloody pleural effusion or hemoptysis, CTA should be detected as soon as possible.

MP can lead to systemic hypercoagulable state, which is a consequence of immune modulation through the function of chemical mediators such as activated complements and fibrin D-dimer [10, 11]. The level of D-dimer was increased significantly for the nine patients. D-dimer is a sensitive but non-specific test for PE because many infectious, neoplastic, and inflammatory causes can also result in its elevation.

MP infection can cause thrombosis in many parts of the body including the lower limb veins, internal carotid artery, cerebral artery, cardiac artery, splenic artery, pulmonary artery, etc. The mechanism by which mycoplasma infections can cause thrombosis may be multifactorial including the development of autoantibodies. Antiphospholipid antibodies (aPL), including anti-cardiolipin, anti- β 2-glycoprotein I antibody and lupus anticoagulant, are produced in several types of infections. Anti-cardiolipin antibody is thought to be a kind of autoantibody, targeting for the structure of cardiolipin on the surface of platelet and vessel endothelial cells. Once injured, endothelial cells would express pro-coagulant and anti-fibrinolytic components, such as vWF, TXA3, P-selectin, and PAI-1 [5]. Anti-cardiolipin antibody was increased significantly more in patients with MP infection compared to patients with other infections [12]. aPL were positive particularly in patients with severe MP infection and in patients with a high titer of cold hemagglutinins [13]. Among patients who had lupus anticoagulant and/or anti- β 2-glycoprotein I antibodies, thrombosis was more common in those with IgG than in those with IgM antibodies and more common in those with high-titer antibodies [14]. However, aPL was not necessary for thrombotic events following MP infection. Kalicki B reported that a 14-year-old boy, with absence of the inferior vena cava, had a deep venous thrombosis with MP serum antibodies and negative anti-cardiolipin serum antibodies [15].

Anti-phospholipid antibodies can inhibit endogenous anticoagulants including protein C, protein S, anti-thrombin, and annexin A5 [16]. Recent studies showed that protein C resistance was associated with lupus anticoagu-

Pulmonary embolism related to mycoplasma pneumoniae infections

lants and β 2GPI [17]. Lecompte concluded that decreased sensitivity of thrombin activity to activated protein C, taking into account its modulation by the genuine anticoagulant effect of aPL, was associated with an increased risk of thrombosis in aPL-positive patients [18].

Treatment options for pediatric PE include anti-coagulation therapy, thrombolysis, and surgical or interventional thrombectomy. For a patient in hemodynamically stable condition, anticoagulation therapy should be instituted to prevent thrombus extension and late development of complications [1]. All patients were treated with oral anti-coagulants such as warfarin for three to seven months. The thrombus was dissolved and the prognosis was well.

Conclusion

We should be aware of the risk of PE for those children with lobar pneumonia caused by MP, particularly in those with the following characteristics: 1) A condition showing no improvement or clinical worsening with standard therapy, 2) Presence of paradoxical tachypnea in the absence of fever, or 3) Presence of bloody effusion or hemoptysis. We should examine the D-dimer, the activity of protein C/S, and the titer for anti-cardiolipin antibody. If suspicious of a PE, a CTA should be obtained as soon as possible.

Acknowledgements

The paper is supported by the National Natural Science Foundation of China, NO: 81200022.

Disclosure of conflict of interest

None.

Address correspondence to: Dr. Zhimin Chen, Department of Pulmonology, Children's Hospital, Zhejiang University School of Medicine, 3333 Bingsheng Road, Hangzhou 310003, P. R. China. Tel: (+86-571)-87061007; Fax: (+86-571)-87033296; E-mail: zmchen@zju.edu.cn

References

- [1] Zaidi AU, Hutchins KK and Rajpurkar M. Pulmonary embolism in children. *Paediatr Respir Rev* 2012; 13: 112-122.
- [2] Brown SM, Padley S, Bush A, Cummins D, Davidson S and Buchdahl R. Mycoplasma pneu-

monia and pulmonary embolism in a child due to acquired prothrombotic factors. *Pediatr Pulmonol* 2008; 43: 200-202.

- [3] Grawpanzer KD, Verma S, Rao S, Miller ST and Lee H. Venous thrombosis and pulmonary embolism in a child with pneumonia due to *Mycoplasma pneumoniae*. *J Natl Med Assoc* 2009; 101: 956-958.
- [4] Su HY, Jin WJ, Zhang HL and Li CC. [Clinical analysis of pulmonary embolism in a child with mycoplasma pneumoniae pneumonia]. *Zhonghua Er Ke Za Zhi* 2012; 50: 151.
- [5] Chen Y, Huang P, Chen Q, Lin Z and Tian W. Two separated thrombi in deep veins associated with pulmonary embolism after mycoplasma pneumoniae infection: a case in adolescent female. *Transl Pediatr* 2013; 2: 198-201.
- [6] Yan L, Xiaoli Y and Aimei G. Clinical analysis of one case of mycoplasma pneumonia and pulmonary embolism, venous thrombosis of lower extremity. *Journal of Shanxi Medical University* 2014; 45: 541-543.
- [7] Hongling W, Yanmei C and Shan L. A case report of pulmonary embolism associated with mycoplasma pneumoniae pneumonia. *Zhonghua Er Ke Za Zhi* 2015; 53: 143-144.
- [8] Xin Y, Yu L, Gao X, Wang W and Li A. Acute pulmonary embolism due to mycoplasma pneumoniae in children: a case report and review of the literature. *J Chinese Journal of Clinicians (Electronic Edition)* 2015; 1364-1367.
- [9] Thacker PG and Lee EY. Advances in multi-detector CT diagnosis of pediatric pulmonary thromboembolism. *Korean J Radiol* 2016; 17: 198-208.
- [10] Narita M. Classification of extrapulmonary manifestations due to mycoplasma pneumoniae infection on the basis of possible pathogenesis. *Front Microbiol* 2016; 7: 23.
- [11] Narita M. Pathogenesis of neurologic manifestations of mycoplasma pneumoniae infection. *Pediatr Neurol* 2009; 41: 159.
- [12] Ascer E, Marques M and Gidlund M. M pneumoniae infection, pulmonary thromboembolism and antiphospholipid antibodies. *BMJ Case Rep* 2011; 2011.
- [13] Avcin T and Toplak N. Antiphospholipid antibodies in response to infection. *Curr Rheumatol Rep* 2007; 9: 212-218.
- [14] Witmer CM, Steenhoff AP, Shah SS and Raffini LJ. Mycoplasma pneumoniae, splenic infarct, and transient antiphospholipid antibodies: a new association? *Pediatrics* 2007; 119: e292-5.
- [15] Kalicki B, Sadecka M, Wawrzyniak A, Kozinski P, Dziekiewicz M and Jung A. Absence of inferior vena cava in 14-year old boy associated with deep venous thrombosis and positive My-

Pulmonary embolism related to mycoplasma pneumoniae infections

- coplasma pneumoniae serum antibodies—a case report. *BMC Pediatr* 2015; 15: 1-4.
- [16] Nayer A and Ortega LM. Catastrophic antiphospholipid syndrome: a clinical review. *J Nephrologist* 2014; 3: 9-17.
- [17] Wahl D, Membre A, Perret-Guillaume C, Regnault V and Lecompte T. Mechanisms of antiphospholipid-induced thrombosis: effects on the protein C system. *Curr Rheumatol Rep* 2009; 11: 77.
- [18] Lecompte T, Wahl D, Perret-Guillaume C, Hemker HC, Lacombe P and Regnault V. Hypercoagulability resulting from opposite effects of lupus anticoagulants is predictive of thrombotic risk. *Haematologica* 2007; 92: 714-715.