Original Article The predictive value of HRMRI and MRI in the diagnosis of atherosclerotic plaques in middle cerebral artery of patients

Jianlin Wei^{1*}, Shuya Yuan^{1*}, Kexue Deng¹, Peng Wang¹, Qian Ma², Muyangyang Duan¹, Lijun Dong¹

¹Department of Radiology, The First Affiliated Hospital of USTC, Division of Life Sciences and Medicine, University of Science and Technology of China, Hefei 230036, Anhui Provincial, China; ²Internal Medicine, Anhui Second People's Hospital, Hefei 230000, Anhui Provincial, China. ^{*}Equal contributors and co-first authors.

Received June 29, 2020; Accepted September 10, 2020; Epub December 15, 2020; Published December 30, 2020

Abstract: Objective: To study the predictive value of high resolution magnetic resonance imaging (HRMRI) and magnetic resonance imaging (MRI) in the diagnosis of atherosclerotic plaques in middle cerebral artery (MCA) of patients. Methods: A total of 62 patients admitted to our hospital from December 2017 to May 2019 who were diagnosed with atherosclerosis and located in the brain artery were selected, among whom 32 patients were in group A with HRMRI, and the other 30 patients were in group B with MRI. The detection rate, misdiagnosis rate and missed diagnosis rate, postoperative neurological function and limb recovery SSS (Scandinavian stroke scale) score, Fugl-Meyer assessment (FMA) score, postoperative quality of life (QL-index), expression levels of hs-cTnT, hs-CRP and HCY, and total effective rate of the two groups were detected and compared. The postoperative predictors of patients were analyzed. Results: Compared with group B, group A had higher detection rate, lower misdiagnosis rate and missed diagnosis rate, lower SSS and FMA scores, higher QL-INDEX score, lower expression levels of hs-cTnT, hs-CRP and HCY, and higher total effective rate. Detection rate and expression levels of hs-cTnT, hs-CRP and HCY were the postoperative predictors of patients. Conclusion: HRMRI is more accurate than MRI in predicting the diagnosis of atherosclerotic plaques in MCA of patients, and the accurate diagnostic effect is more helpful to the postoperative effect and recovery of patients. Detection rate and expression levels of hs-cTnT, hs-CRP and HCY can be used as prognostic factors.

Keywords: High resolution magnetic resonance imaging, magnetic resonance imaging, atherosclerosis, Scandinavian stroke scale, Fugl-Meyer assessment

Introduction

The middle cerebral artery (MCA) is the larger terminal branch of the internal carotid artery (ICA) [1]. Compared with anterior cerebral artery (ACA) and posterior cerebral artery (PCA), its distribution range is larger [2]. Intracerebral atherosclerosis is the main cause of ischemic stroke, and its patients have a high risk of stroke [3]. MCA is one of the most common sites where atherosclerosis occurs. Atherosclerosis will lead to vascular stenosis, which further increases the stroke risk of symptomatic patients [4, 5]. Mechanisms related to this disease include arterial-arterial embolism, hypoperfusion, branch occlusive diseases, and combinations of the foregoing [6, 7]. The treatment of atherosclerosis is important, and the detection of atherosclerotic plaques is the top priority.

The accumulation of lipids and inflammatory cells in large arteries, from pathological intimal thickening to fibrous atherosclerosis, and to thin fibrous atherosclerosis, eventually, the plaque ruptures, causing coronary artery obstruction, making the disease change unpredictable [8-11]. Therefore, plaque should be diagnosed and treated before it causes harm. Color Doppler imaging and contrast-enhanced ultrasound are all great methods for diagnosing atherosclerotic plaques [12, 13]. In this study, we will study the diagnosis of atherosclerotic plaques by high resolution magnetic resonance

imaging (HRMRI) and magnetic resonance imaging (MRI). Among many studies on atherosclerotic plaques, MRI has become an ideal imaging method for studying and analyzing the morphological and compositional characteristics of atherosclerotic plaques. With the development of HRMRI technology, it can well display the characteristics of intracranial arterial plaque, especially can reflect the inflammatory response of plaque through the degree of plaque enhancement. Therefore, in the detection and treatment of many cardiovascular and cerebrovascular diseases at home and abroad, such technologies are often used, which improves the detection rate of atherosclerosis in patients [14-16]. However, there are few studies on the prognostic factors. The purpose of this study was to investigate the predictive value of HRMRI and MRI in the diagnosis of atherosclerotic plagues in the brain.

Materials and methods

General data

A total of 62 patients admitted to our hospital from December 2017 to May 2019 who were diagnosed with atherosclerosis and located in the brain artery were selected, among whom 32 patients were in group A with HRMRI, and the other 30 patients were in group B with MRI. Patients and their families were informed of the study and signed a consent form. The ethics committee of our hospital approved the study.

Inclusion and exclusion criteria

Inclusion criteria: patients had moderate-tosevere stenosis (stenosis \geq 50%) of the proximal middle cerebral artery confirmed by CTA or MRA and were offending vessels, patients had no contraindications related to MRI, patients were mentally normal, patients had no major impairment in communication and were able to express physical discomfort relatively accurately, patients had a first episode, patients' symptoms were stable within the last month and no new strokes had occurred. Exclusion criteria: patients with neurological disorders such as cerebral hemorrhage, trauma, and intracranial space-occupying lesion, non-atherosclerotic cerebrovascular diseases such as moyamoya disease and arteritis, patients were unable to care for themselves, patients with MRI-related contraindications, patients with respiratory failure, patients with relatively severe mental illnesses such as anxiety, depression, and suicidal tendencies.

Methods and detection indicators

HRMRI was used to diagnose the plaques of patients in group A. Blood lipid, blood glucose, blood pressure and other indicators should be tested before the test. HRMRI nuclear magnetic resonance scanner provided by our hospital was used to perform the examination to locate the patient's stenotic vessels, collect the patient's vascular state, and measure the diameter of the patient's lumen. GE Discovery 750W 3.0T superconducting magnetic resonance machine was used to scan all patients. 16-channel head and neck coil was used for HRMRI scanning of plaque. The sequence and parameters were as follows: firstly, T1-weighted three-dimensional isotropic fast spin echo sequence (T1W-CUBE) at transverse position was used: TR 800 ms, TE 20 ms, FOV 230 mm×230 mm, NEX for once, with the layer thickness of 0.6 mm. Followed by the T2-weighted black blood sequence at the transverse position: TR 2500 ms, TE 326 ms, FOV 230 mm×230 mm, NEX for 2 times, with the layer thickness of 0.6 mm. Finally, the sagittal view of T1W-CUBE: TR 800 ms, TE 20 ms, FOV 230 mm×230 mm, NEX for once, with layer thickness of 0.6 mm. It was performed at the transection position T1W-CUBE sequence, the dose was 0.2 ml/kg body weight, and enhanced scanning was performed after intravenous injection of Gd-diethylenetriamine pentaacetic acid (Gd-DTPA). The patient's image was analyzed. All 30 patients in group B were diagnosed with MRI. In this study, GE Discovery 750W 3.0T superconducting nuclear magnetic resonance imaging system was applied, and neck coil and head coil were prepared. Medical staff used CE-MRA technology to acquire images by injecting contrast agent Gd-DTPA, and set fl3d -cor sequence scanning parameters as TR 3.78 ms, TE 1.37 ms, flip angle 30, visual field 300 mm×300 mm, layer thickness 0.7 mm, and total acquisition time TA23s for a single sequence to analyze the images of patients. After that, interventional therapy was carried out in a unified way: routine local anesthesia and disinfection were conducted, followed by femoral artery puncture. During the treatment process, saline and urokinase were pumped into the patient along the catheter at a speed of 1 mL/min with a micro guide wire and a path diagram, and then the stent was inserted into the site of arterial stenosis or embolism. All patients received thrombolytic drugs for a period of 6 months.

Observation indicators: (1) Detection rate: the number of negative and positive columns in the two groups was counted to calculate the detection rate (detection rate = number of positive columns/total cases). (2) misdiagnosis rate and missed diagnosis rate: the misdiagnosis rate and missed diagnosis rate of intracranial atherosclerosis patients in the two groups were detected. (3) Postoperative neurological function and limb recovery: Scandinavian stroke scale (SSS) [17] was used to evaluate the neurological function recovery of the two groups. The better the patient's neurological function recovered, the lower the score was. The Fugl-Meyer assessment (FMA) score [18] was used to evaluate the limb recovery of patients. The higher the score was, the better the recovery of limb effect. (4) Quality of life after treatment: quality of life index QL-index [19] was used for assessment. The questionnaire included 6 items, including activities, daily life, health, overall index, recent support and overall mental. The higher the total score was, the better the quality of life of the patient was. (5) Detection of HS-CTNT, hs-CRP and HCY: the fasting venous blood of the two groups was drawn in the morning after diagnosis. The serum was immediately separated and placed in a refrigerator at -20 for examination. Serum high-sensitivity troponin T (hs-cTnT), high-sensitivity Creactive protein (hs-CRP) and homocysteine (HCY) were measured within one week. Hs-cTnT was determined by electrochemical luminescence immunoassay instrument of Rochey. Hs-CRP was detected by immune fluorescence method, and the instrument was an i-CHROMA immunofluorescence analyzer made in Korea. HCY test was conducted by ELISA, and the kit was provided by Kanu Shanghai Biological Technology Co., Ltd. All the tests were operated by the same inspector, and the steps were carried out in strict accordance with the operating instructions for quality control. (6) Total effective rate: therapeutic effect criteria were as follows: markedly effective: the improvement rate of neurological function was over 46%, and the ability of daily life was basically restored. Effective: the improvement rate of nerve function was 18%-45%, and the ability of daily life restored to some extent. Ineffective: the improvement rate of neurological function was less than 18%, and the ability of daily life did not restore. Total effective rate = markedly effective rate + effective rate.

Statistical methods

SPSS 19.0 (Asia Analytics Formerly SPSS China) was used for statistical analysis of comprehensive data. X^2 test was used for counting data. Measurement data were represented by (X±S), and t test was adopted. When P<0.05, the difference was obvious and statistically significant.

Results

General data

There was no remarkable difference between the two groups in terms of general data of gender, age, BMI, smoking history, drinking history, and obesity (P>0.05), as shown in **Table 1**.

Detection rate

Group A had 4 negative cases and 28 positive cases, with a detection rate of 87.50%. Group B had 18 negative cases and 32 effective cases, with a detection rate of 60.00%. The detection rate of patients in group A was significantly higher than that in group B (P<0.05). More details were shown in **Table 2**.

Misdiagnosis rate and missed diagnosis rate

In group A, 4 cases were misdiagnosed (misdiagnosis rate: 3.13%) and 1 case was missed (missed diagnosis rate: 3.13%). In group B, there were 6 cases of misdiagnosis (20.00%) and 7 cases of missed diagnosis (23.33%). The misdiagnosis rate and missed diagnosis rate of group A were evidently lower than that of group B (P<0.05). More details were shown in Table 3.

Postoperative neurological function and limb recovery

SSS score of group A was (24.11 ± 2.76) before nursing and (12.51 ± 0.97) one month after nursing, and the score of group B was (24.45 ± 2.94) before nursing and (19.34 ± 0.86) one month after nursing. SSS score decreased in both groups one month after nursing, and the score of group A one month after nursing was notably lower than that of group B (P<0.05).

Classification	Group A (n=32)	Group B (n=30)	t/X ²	Р
Gender			0.30	0.585
Male	17 (53.13)	18 (60.00)		
Female	15 (46.87)	12 (40.00)		
Age (years)	64.21±5.44	63.82±5.79	0.27	0.785
BMI (kg/m²)	24.23±0.87	23.93±1.08	1.21	0.232
Smoking			0.39	0.533
Yes	20 (62.50)	21 (51.25)		
No	12 (37.50)	9 (48.75)		
Drinking			0.20	0.652
Yes	22 (68.75)	19 (63.33)		
No	10 (31.25)	11 (36.67)		
Hyperlipidemia			2.39	0.122
With	24 (77.50)	27 (78.75)		
Without	8 (22.50)	3 (21.25)		
Hypertension			0.59	0.443
With	27 (84.38)	23 (76.67)		
Without	5 (15.62)	7 (23.33)		
Diabetes			0.06	0.858
With	15 (62.50)	15 (50.00)		
Without	17 (37.50)	15 (50.00)		

 Table 1. General data of the two groups

Table 2.	Total	detection	rate o	of the	two	groups
	10.001	00000000	10100 0			Broapo

Group A (n=32)	Group B (n=30)	X ²	Р			
4 (12.50)	12 (40.00)	-	-			
28 (87.50)	18 (60.00)	-	-			
28 (87.50)	18 (60.00)	6.12	0.013			
	Group A (n=32) 4 (12.50) 28 (87.50)	Group A (n=32) Group B (n=30) 4 (12.50) 12 (40.00) 28 (87.50) 18 (60.00)	Group A (n=32) Group B (n=30) X ² 4 (12.50) 12 (40.00) - 28 (87.50) 18 (60.00) -			

Table 3. Misdiagnosis	rate and missed	diagnosis rate	e of the two groups
Indiana China and China an	Tate and modea	alugiloolo lutt	

Classification	Group A (n=32)	Group B (n=30)	X ²	Р
Misdiagnosis	1 (3.13)	6 (20.00)	4.40	0.036
Missed diagnosis	1 (3.13)	7 (23.33)	5.63	0.018

FMA score of group A was (48.65 ± 6.22) before treatment and (89.31 ± 6.15) one month after treatment, and the same score of group B was (49.12 ± 6.05) before treatment and (80.34 ± 5.78) one month after treatment. The FMA score improved in both groups one month after treatment, and the score was remarkably higher in group A than that of group B one month after treatment (P<0.05). As shown in **Figure 1**.

Quality of life after treatment

The QL-index score of postoperative quality of life between the two groups was compared. Gr-

oup A had significantly higher activity, daily life, health, recent support, overall mental and even overall index than group B (P<0.05). As shown in **Figure 2**.

Detection of expression levels of hs-cTnT, hs-CRP and HCY

There was no remarkable difference in the expression levels of hs-cTnT, hs-CRP and HCY between the two groups before operation. The relative expression levels of hs-cTnT, hs-CRP and HCY in group A were notably lower than those in group B (P<0.05). As shown in **Figure 3**.

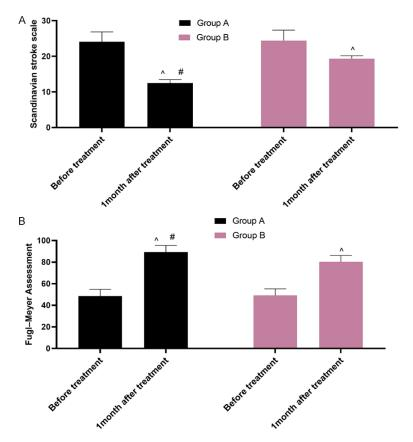

Figure 1. Postoperative neurological function and limb recovery of the two groups. A. SSS score: SSS score decreased in both groups one month after nursing, and SSS score of group A was remarkably lower than that of group B one month after nursing (P<0.05). B. FMA score: FMA score improved in both groups one month after treatment, and the FMA score of group A was remarkably higher than that of group B one month after treatment (P<0.05). Notes: ^ means comparison with before treatment, P<0.05. # means comparison with group B, P<0.05.

Total effective rate

There were 60 markedly effective cases, 54 effective cases and 6 ineffective cases in group A, with a total effective rate of 95.00%. There were 29 markedly effective cases, 32 effective cases and 19 ineffective cases in group B, with a total effective rate of 76.25%. The total effective rate of group A was considerably higher than that of the group B (P<0.05). More details were shown in **Table 4**.

Risk factors

Multivariate logistic regression analysis showed that the detection rate and the expression levels of hs-cTnT, hs-CRP and HCY could be used as risk prognostic factors for MCA atherosclerosis. More details were shown in **Tables 5** and **6**.

Discussion

Although HRMRI and MRI are widely used in the diagnosis of multiple atherosclerotic plaques, there are few studies on their clinical and predictive values, and these are the objectives of this study.

Vulnerability of intracranial arterial plaque and cerebral hypoperfusion at distal stenosis sites are highly correlated with stroke events and recurrence [20, 21]. The structure of blood vessels and the ef fect of plagues on blood vessels can be explored using HRMRI and MRI, two common imaging methods [22, 23]. MRI has the advantages of no exposure to ionizing radiation, better tissue contrast, and no need to force the use of contrast agent. If administered, the volume of contrast agent is much smaller. and cell-specific contrast agent of the scanned site can be used [24]. HRMRI has a higher resolution and evaluation rate than MRI, and is

more promising. It can better distinguish various pathological features that may be the cause of intracranial arterial stenosis, such as atherosclerosis, and can also analyze the composition of plaque [25]. For this reason, the detection rate of HRMRI is significantly higher than MRI. The results of this study showed that the detection rate of group A using HRMRI was notably higher than that of group B using MRI, which just proves the point above. Since HRMRI can better distinguish the location of plaque than MRI, it not only improves the detection rate, but also reduces the probability of misdiagnosis and missed diagnosis. This may also be the reason why the probability of misdiagnosis and missed diagnosis was also lower than that of group B. Therefore, the detection rate can also be used as an important prognos-

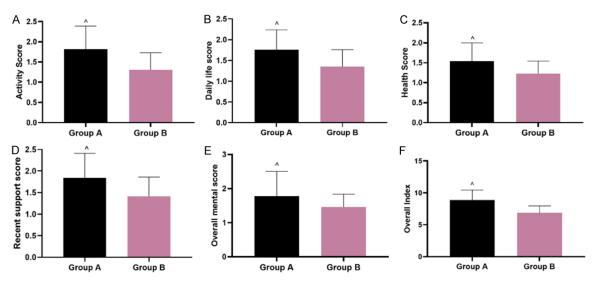

Figure 2. QL-index score of the two groups. A. Activity: group A scored significantly higher than group B (P<0.05). B. Daily life: group A scored significantly higher than group B (P<0.05). C. Health: group A scored significantly higher than group B (P<0.05). D. Recent support: group A scored significantly higher than group B (P<0.05). E. Overall mental: group A scored significantly higher than group B (P<0.05). F. Overall index: group A scored significantly higher than group B (P<0.05). Note: ^ means comparison with before treatment, P<0.05.

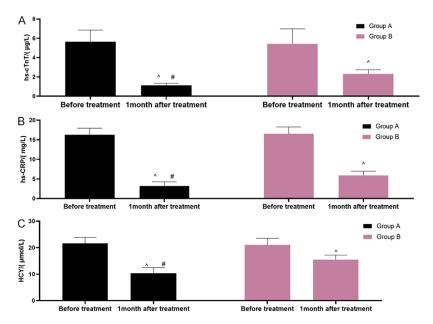

Figure 3. Expression levels of hs-cTnT, hs-CRP and HCY in the two groups. A. Expression level of hs-cTnT: the expression level of hs-cTnT decreased in both groups, and its relative expression level in group A was remarkably lower than that in group B after operation (P<0.05). B. Expression level of hs-CRP: the expression level of hs-CRP decreased in both groups, and its relative expression level of hs-CRP decreased in both groups, and its relative expression level of HCY: the expression level of HCY decreased in both groups, and its relative expression level of HCY: the expression level of HCY decreased in both groups, and its relative expression level in group B (P<0.05). Notes: ^ means comparison with before treatment, P<0.05. # means comparison with group B, P<0.05.

tic indicator for patients. A similar study on atherosclerosis also reveals that HRMRI plaque

imaging is more detailed to explore the atherosclerotic plaques, which is more helpful to patients [26]. Meanwhile, the research of Shu et al. on carotid atherosclerosis also demonstrated that HRM-RI carotid atherosclerosis can detect more plates in details [27]. All these above are similar to this article.

Our research not only studied the diagnosis of HRMRI, but also studied the role of HRMRI diagnosis in the treatment of atherosclerotic plagues in MCA. Among some other brain diseases, HRMRI is beneficial in clinical treatment, which can provide structural information of brain. For example, in resection of a brain tumor. it can locate the area of the brain tumor, so that the brain tumor can be

removed well [28]. However, there is little research on whether the diagnostic value of

Table 4.	Total effective	rate of the two	groups (n=50)

		, , , ,		
Classification	Group A (n=32)	Group B (n=30)	Х2	Р
Markedly effective	18 (56.25)	13 (43.33)	-	-
Effective	12 (37.50)	9 (30.00)	-	-
Ineffective	2 (6.25)	8 (26.67)	-	-
Total effective rate %	30 (93.75)	22 (73.33)	4.77	0.029

Table 5. Logistic regression analysis assignment

Factors	Variable	Assignment
Gender	X1	Male = 1 , female = 0
Detection rate	X2	II, III = 1, IV = 0
hs-cTnT	X3	Continuous variable
hs-CRP	X4	Continuous variable
HCY	X5	Continuous variable
hs-CRP	X4	Continuous variable

Table 6. Risk prognostic factors affecting middle cerebral atherosclero-
sis

Risk factors	β value	SE value	Wald value	р	OR	95% CI
Gender	-2.213	0.071	12.358	0.231	0.007	0.013-0.025
Detection rate	1.571	0.201	25.334	0.004	2.665	2.221-3.047
hs-cTnT	1.875	0.624	2.671	0.023	1.451	1.007-2.256
hs-CRP	1.239	0.439	5.392	0.044	1.154	0.623-3.145
HCY	3.477	2.454	1.782	0.019	2.318	1.572-3.575

HRMRI will affect the clinical therapeutic effect of patients with cerebral atherosclerosis. According to the results of this experiment, the total effective rate of group A using HRMRI was higher indicating efficient treatment of this group of patients. At the same time, from the perspectives of postoperative neurological function, limb function and quality of life recovery, patients in group A had great recovery effects. Interventional therapy was used in this experiment, and some other studies indicate that interventional therapy needs to be guided by imaging scans of patients [29, 30]. Because of the guidance, after using HRMRI, the patient could have better treatment efficacy and faster recovery. In addition, we found that the relative expression levels of hs-cTnT, hs-CRP and HCY in group A were lower after operation. Hs-cTnT. hs-CRP and HCY are important markers in cardiovascular diseases and are positively correlated with the severeless of disease. The decrease of hs-cTnT, hs-CRP and HCY in group A indicated that HRMRI has a better effect on the therapeutic effect of patients, which also proves that hs-cTnT, hs-CRP and HCY can be used as a predictor and a good prognostic factor in cere-

bral atherosclerosis. Taken together, our results demonstrate that HRMRI has a better diagnostic effect than MRI, and thus has a better effect on the treatment of atherosclerosis in patients. In future studies, patients can be divided into three groups to compare the advantages and disadvantages of HRMRI, MRI and other men able to investigate the satisfaction degree of patients after operation. In the future research, we will improve the deficiencies of this study and make patients more satisfied while continuously improving the clinical treatment plan.

In conclusion, HRMRI is more accurate than MRI in predicting the diagnosis of atherosclerotic plaques in MCA of patients,

and the accurate diagnostic effect is more helpful to the postoperative curative effect and recovery of patients. The detection rate and the expression levels of hs-cTnT, hs-CRP and HCY can be used as prognostic factors.

Disclosure of conflict of interest

None.

Address correspondence to: Kexue Deng, Department of Radiology, The First Affiliated Hospital of USTC, Division of Life Sciences and Medicine, University of Science and Technology of China, No. 1 Swan Lake Road, Hefei 230036, Anhui Provincial, China. Tel: +86-13705516480; E-mail: dengkexue6480@163.com

References

- [1] Verbree J, Bronzwaer A, van Buchem MA, Daemen M, van Lieshout JJ and van Osch M. Middle cerebral artery diameter changes during rhythmic handgrip exercise in humans. J Cereb Blood Flow Metab 2017; 37: 2921-2927.
- [2] Gunnal SA, Farooqui MS and Wabale RN. Study of middle cerebral artery in human cadav-

eric brain. Ann Indian Acad Neurol 2019; 22: 187-194.

- [3] Gonzalez NR, Liou R, Kurth F, Jiang H and Saver J. Antiangiogenesis and medical therapy failure in intracranial atherosclerosis. Angiogenesis 2018; 21: 23-35.
- [4] Dieleman N, Yang W, Abrigo JM, Chu WC, van der Kolk AG, Siero JC, Wong KS, Hendrikse J and Chen XY. Magnetic resonance imaging of plaque morphology, burden, and distribution in patients with symptomatic middle cerebral artery stenosis. Stroke 2016; 47: 1797-1802.
- [5] Tian L, Yue X, Xi G, Wang Y, Li Z, Zhou Y and Fan X. Multiple intracranial arterial stenosis influences the long-term prognosis of symptomatic middle cerebral artery occlusion. BMC Neurol 2015; 15: 68.
- [6] Lopez-Cancio E, Matheus MG, Romano JG, Liebeskind DS, Prabhakaran S, Turan TN, Cotsonis GA, Lynn MJ, Rumboldt Z and Chimowitz MI. Infarct patterns, collaterals and likely causative mechanisms of stroke in symptomatic intracranial atherosclerosis. Cerebrovasc Dis 2014; 37: 417-422.
- [7] Puyal J, Ginet V and Clarke PG. Multiple interacting cell death mechanisms in the mediation of excitotoxicity and ischemic brain damage: a challenge for neuroprotection. Prog Neurobiol 2013; 105: 24-48.
- [8] Yla-Herttuala S, Bentzon JF, Daemen M, Falk E, Garcia-Garcia HM, Herrmann J, Hoefer I, Jukema JW, Krams R, Kwak BR, Marx N, Naruszewicz M, Newby A, Pasterkamp G, Serruys PW, Waltenberger J, Weber C and Tokgozoglu L. Stabilisation of atherosclerotic plaques. Position paper of the european society of cardiology (esc) working group on atherosclerosis and vascular biology. Thromb Haemost 2011; 106: 1-19.
- [9] Ding Y, Zhang M, Zhang W, Lu Q, Cai Z, Song P, Okon IS, Xiao L and Zou MH. AMP-activated protein kinase Alpha 2 Deletion Induces VSMC phenotypic switching and reduces features of atherosclerotic plaque stability. Circ Res 2016; 119: 718-730.
- [10] Vendrov AE, Stevenson MD, Alahari S, Pan H, Wickline SA, Madamanchi NR and Runge MS. Attenuated superoxide dismutase 2 activity induces atherosclerotic plaque instability during aging in hyperlipidemic mice. J Am Heart Assoc 2017; 6: e006775.
- [11] Misra A, Feng Z, Chandran RR, Kabir I, Rotllan N, Aryal B, Sheikh AQ, Ding L, Qin L, Fernandez-Hernando C, Tellides G and Greif DM. Integrin beta3 regulates clonality and fate of smooth muscle-derived atherosclerotic plaque cells. Nat Commun 2018; 9: 2073.
- [12] Rafailidis V, Chryssogonidis I, Xerras C, Nikolaou I, Tegos T, Kouskouras K, Rafailidis D

and Charitanti-Kouridou A. A comparative study of color Doppler imaging and contrastenhanced ultrasound for the detection of ulceration in patients with carotid atherosclerotic disease. Eur Radiol 2019; 29: 2137-2145.

- [13] Schinkel AF, Kaspar M and Staub D. Contrastenhanced ultrasound: clinical applications in patients with atherosclerosis. Int J Cardiovasc Imaging 2016; 32: 35-48.
- [14] Jiao S, Song Y, Zhou C, Huang J, Zhang C and Wei LI. Correlation between characteristics of middle cerebral artery atherosclerotic plaque and infarction pattern. Chinese Journal of Medical Imaging 2017; 25: 344-348.
- [15] Qi C, Deng L, Li D, Wu W, Gong L, Li Y, Zhang Q, Zhang T, Zhang C and Zhang Y. Identifying vulnerable atherosclerotic plaque in rabbits using DMSA-USPIO enhanced magnetic resonance imaging to investigate the effect of atorvastatin. PLoS One 2015; 10: e0125677.
- [16] Zhou D, Li J, Liu D, Ji LY, Wang NQ, Deng J, Wang JC, Ye M and Zhao XH. Irregular surface of carotid atherosclerotic plaque is associated with ischemic stroke: a magnetic resonance imaging study. J Geriatr Cardiol 2019; 16: 872-879.
- [17] Askim T, Bernhardt J, Churilov L and Indredavik B. The Scandinavian stroke scale is equally as good as The National Institutes of Health Stroke Scale in identifying 3-month outcome. J Rehabil Med 2016; 48: 909-912.
- [18] Kim WS, Cho S, Baek D, Bang H and Paik NJ. Upper extremity functional evaluation by Fugl-Meyer assessment scoring using depth-sensing camera in hemiplegic stroke patients. PLoS One 2016; 11: e0158640.
- [19] Liu L, Shen X and Zhu J. Efficacy, Safety, and Overall quality of life of endoscopic submucosal dissection for early colorectal cancer in elderly patients. Gastroenterol Res Pract 2017; 2017: 2386291.
- [20] Lou X, Ma N, Ma L and Jiang WJ. Contrastenhanced 3T high-resolution MR imaging in symptomatic atherosclerotic basilar artery stenosis. AJNR Am J Neuroradiol 2013; 34: 513-517.
- [21] Amin-Hanjani S, Pandey DK, Rose-Finnell L, Du X, Richardson D, Thulborn KR, Elkind MS, Zipfel GJ, Liebeskind DS, Silver FL, Kasner SE, Aletich VA, Caplan LR, Derdeyn CP, Gorelick PB and Charbel FT; Vertebrobasilar Flow Evaluation and Risk of Transient Ischemic Attack and Stroke Study Group. Effect of hemodynamics on stroke risk in symptomatic atherosclerotic vertebrobasilar occlusive disease. JAMA Neurol 2016; 73: 178-185.
- [22] Xu Z, Li M, Hou Z, Lyu J, Zhang N, Lou X, Miao Z and Ma N. Association between basilar artery configuration and Vessel Wall features: a pro-

spective high-resolution magnetic resonance imaging study. BMC Med Imaging 2019; 19: 99.

- [23] Tocchio S, Kline-Fath B, Kanal E, Schmithorst VJ and Panigrahy A. MRI evaluation and safety in the developing brain. Semin Perinatol 2015; 39: 73-104.
- [24] Wang YXJ, Wang X, Wu P, Wang Y, Chen W, Chen H and Li J. Topics on quantitative liver magnetic resonance imaging. Quant Imaging Med Surg 2019; 9: 1840-1890.
- [25] Chueh JY, van der Marel K, Gounis MJ, LeMatty T, Brown TR, Ansari SA, Carroll TJ, Buck AK, Zhou XJ, Chatterjee AR, King RM, Mao H, Zheng S, Brooks OW, Rappleye JW, Swartz RH, Feldmann E and Turan TN. Development of a high resolution MRI intracranial atherosclerosis imaging phantom. J Neurointerv Surg 2018; 10: 143-149.
- [26] Teng Z, Peng W, Zhan Q, Zhang X, Liu Q, Chen S, Tian X, Chen L, Brown AJ, Graves MJ, Gillard JH and Lu J. An assessment on the incremental value of high-resolution magnetic resonance imaging to identify culprit plaques in atherosclerotic disease of the middle cerebral artery. Eur Radiol 2016; 26: 2206-2214.

- [27] Shu JE, Ying ML, Chen XR, Hua JJ, Fu JT, Xia XM, Pan YH and Jiang Y. Prognostic value of high-resolution magnetic resonance imaging in evaluating carotid atherosclerotic plaque in patients with ischemic stroke. Medicine (Baltimore) 2017; 96: e8515.
- [28] Ya J, Zhou D, Ding J, Ding Y, Ji X, Yang Q and Meng R. High-resolution combined arterial spin labeling MR for identifying cerebral arterial stenosis induced by moyamoya disease or atherosclerosis. Ann Transl Med 2020; 8: 87.
- [29] Liu Z, Peng J, Wang S, Jiang T, Zhang W, Zhang C, Chen Y, Meng K and Lin J. Percutaneous coronary intervention for a Chinese familial hypercholesterolemia homozygous under the guidance of optical coherence tomography. Atheroscler Suppl 2019; 36: 19-23.
- [30] Hao Y, Qi Z, Ding Y, Yu X, Pang L and Zhao T. Effect of interventional therapy on IL-1beta, IL-6, and Neutrophil-Lymphocyte Ratio (NLR) levels and outcomes in patients with ischemic cerebrovascular disease. Med Sci Monit 2019; 25: 610-617.