Original Article Ultrasonographic characteristics and BI-RADS-US classification of BRCA1 mutation-associated breast cancer in Guangxi, China

Cheng Li*, Junjie Liu*, Sida Wang, Yuanyuan Chen, Zhigang Yuan, Jian Zeng, Zhixian Li

Department of Diagnostic Ultrasound, First Affiliated Hospital of Guangxi Medical University, Nanning, Guangxi, China. *Equal contributors.

Received September 28, 2014; Accepted January 8, 2015; Epub February 15, 2015; Published February 28, 2015

Abstract: Objective: To retrospectively analyze and compare the ultrasonographic characteristics and BI-RADS-US classification between patients with BRCA1 mutation-associated breast cancer and those without BRCA1 gene mutation in Guangxi, China. Methods: The study was performed in 36 lesions from 34 BRCA1 mutation-associated breast cancer patients. A total of 422 lesions from 422 breast cancer patients without BRCA1 mutations served as control group. The comparison of the ultrasonographic features and BI-RADS-US classification between two the groups were reviewed. Results: More complex inner echo was disclosed in BRCA1 mutation-associated breast cancer patients ($x^2 = 4.741$, P = 0.029). The BI-RADS classification of BRCA1 mutation-associated breast cancer was lower (U = 6094.0, P = 0.022). Conclusions: BRCA1 mutation-associated breast cancer frequently displays as microlobulated margin and complex echo. It also shows more benign characteristics in morphology, and the BI-RADS classification is prone to be underestimated.

Keywords: Breast cancer, ultrasonography, elastography, BRCA1 gene, mutations

Introduction

Breast cancer is the first female malignant tumor incidence in the developed countries [1-3]. As one of the important means for early diagnosis of breast cancer, ultrasound can be performed real-time, dynamic, multiple planes scanning, and can clearly display levels of mammary gland structure.

American college of radiology (ACR) presented Breast Imaging Reporting and Data System (BI-RADS) [4] to standardize and normalize the imaging features description and diagnosis classification of breast lesions. Although ACR put forward that class 4 lesions should be subdivided into 4A, 4B and 4C, but specific segmentation criterion has not been put forward [5]. Thus, it is necessary to investigate the main ultrasound signs for the diagnosis of breast cancer and improve the classification evaluation accuracy of BI-RADS-US for breast lumps.

Ultrasound Elastography (UE) was first applied in breast examination in 1991 by Ophir [6]. UE has been widely used in the differential diagnosis of benign and malignant breast tumors, and it has higher sensitivity and negative predictive value [7, 8].

Therefore, the aim of this study was to investigate the reliability of ultrasonic imaging characteristics and BI-RADS classification.

Materials and methods

Subjects

All participants were given written informed consent with details of the study. Ethical approval was granted from ethics committee of Guangxi Medical University. A total of 987 patients with breast lumps were hospitalized in the gastrointestinal and gland surgery in the first affiliated hospital of Guangxi medical university before surgery or biopsy between May 2010 and December 2012. All patients accepted bilateral breast and axillary ultrasound examination by Dr. Zhixian Li (PhD, a professional ultrasonic diagnose doctor with 30 years

Ultrasonographic characteristics of BRCA1 mutation breast cancer

	Gro			
Ultrasound features	BRCA1 mutation* (n = 36)	Without BRCA1 mutation (n = 422)	X ²	Р
Form				
Oval	6 (16.7)	33 (7.8)	2.294ª	0.130
Irregular	30 (83.3)	389 (92.2)		
Margin				
Microlobulated	18 (50.0)	137 (32.5)	4.671	0.097
Burr or crab-liked	12 (33.3)	177 (41.9)		
Others	6 (16.7)	108 (25.6)		
Internal echo				
Low echo-level	28 (77.8)	383 (90.8)	4.741ª	0.029 ^t
Mixed echo	8 (22.2)	39 (9.2)		
The rear echo				
Attenuation	13 (36.1)	203 (48.1)	1.915	0.166
Constant, enhance or mixed echo	23 (63.9)	219 (51.9)		
Direction				
Parallel to the skin	34 (94.4)	397 (94.1)	0.000ª	1.000 ^t
Unparallel to the skin	2 (5.6)	25 (5.9)		
Calcification				
Microcalcification	18 (50.0)	257 (60.9)	1.643	0.200
No calcification or big calcification	18 (40.0)	165 (39.1)		
Mass inside blood flow				
O to I	8 (22.2)	67 (15.9)	0.975	0.323
II to III	28 (77.8)	355 (84.1)		
Elastic score				
1 to 3	4 (11.1)	30 (7.1)	0.300ª	0.584 ^t
4 to 5	32 (88.9)	392 (92.9)		

Table 4. Illians and a important	ale available of DE		hunnet severe
Table 1. Ultrasonic imaging	characteristics of BR	CAL MULALION-ASSOCIALED	breast cancer

Footnotes: *: 7 cases of BRCA1 gene same-sense mutation were eliminated; ^a: chi-square value correction; ^b: *P* value correction.

Table 2. BI-RADS classification of BRCA1 mutations related
breast cancer

BRCA1 mutation	Number	Original BI-RADS				Mann-	P	
		3	4A	4B	4C	5	Whitney U	Р
Yes	36	3	4	5	6	18	6094.0	0.022
No	422	3	11	65	70	273		

of experiences), and they had complete clinical and pathological data and did not receive surgery or biopsy and accepted radiotherapy or chemotherapy before surgery.

After confirmation by postoperative pathological results and DNA detection, a total of 36 lesions from 34 BRCA1 mutation-associated breast cancer patients (7 cases of same-sense mutation were excluded) were included. The control group was consisted of 422 lesions from 422 breast cancer patients without BRCA1 mutations for the same period.

We retrospectively analyze and compare the differences of the ultrasonographic characteristics and BI-RADS classification between lesions in BRCA1 mutation-

associated breast cancer group and group without BRCA1 mutation.

Ultrasound

One week preoperatively, GE LOGIQ E9 color ultrasonic diagnostic instrument and frequency 6~15 MHz probes were used to conduct examinations. All ultrasonic characteristics of the lesions and with or without axillary enlarged lymph nodes, etc, were recorded and analyzed

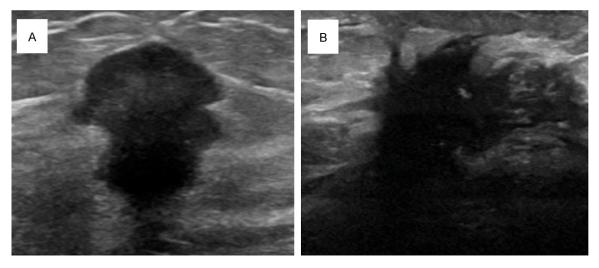

Figure 1. A: BRCA1 mutation-associated breast cancer tends to be benign lumps in the performance of form, the most common feature is microlobulated; B: Breast cancer without BRCA1 mutation is the more common as Burr or crab-liked.

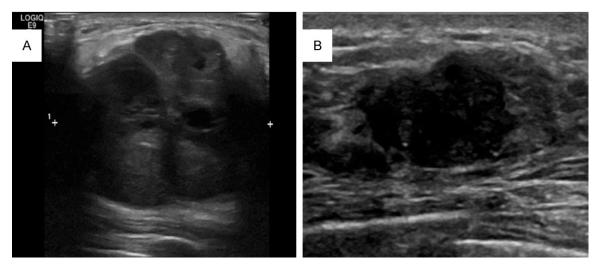

Figure 2. A: The inside ultrasonic performances of the BRCA1 mutation-associated lesions tend to appear with liquefaction necrosis, and preform as mixed echo; B: The inside ultrasonic performances of the breast cancer without BRCA1 mutation tend to appear with hypoechoic or no liquefaction necrosis.

according to the BI-RADS standard. Internal and peripheral blood supply of the lumps were observed by CDFI [9]. UE model was applied to detect hardness characteristics of the lumps.

Statistical analysis

Statistical program for social sciences (SPSS) software package version 18.0 (Chicago, IL, USA) was used to perform all the statistical analyses.

The mean \pm standard deviation ($\overline{x} \pm S$) was used for representing measurement data, and in comparison between groups, two indepen-

dent sample t tests were applied. Enumeration data was expressed as cases or percentage. Chi-square test was used in comparison between groups. The group comparison between ranked data was applied by Mann-Whitney U test; the difference was statistically significant was represented by P < 0.05.

Results

Ultrasonic imaging characteristics of BRCA1 gene mutation-associated breast cancer

For 36 lesions of 34 BRCA1 mutation-associated breast cancer patients (excepted for 7 cases

of same-sense mutation), 16.7% (6/36) had forms of oval; 50.0% (18/36) had microlobulated margin; 22.2% (8/36) had liquefaction inside the tumors, and characterized by mixed echo; 36.1% (13/36) had posterior echo attenuation of the tumors; 5.6% (2/36) did not parallel to the skin; 50.0% (18/36) had microcalcification inside the tumors; 77.8% (28/36) had grade II to III blood flow inside the tumors; 88.9% (32/36) had UE scored 4 to 5 points of the tumors (**Table 1**). Compared with breast cancer without BRCA1 mutation, BRCA1 mutation-associated breast cancer appeared more of mixed echo inside the tumors ($x^2 = 4.741$, P = 0.029).

For the 36 cases of BRCA1 mutations related breast cancer lesions, BI-RADS 3, 4a, 4b, 4c and 5 classes were 8.3% (3/36), 11.1% (4/36), 13.9% (5/36), 16.7% (6/36), and 50.0% (18/36), respectively; for the 422 cases without BRCA1 mutation lesions BI-RADS 3, 4a, 4b, 4c and 5 classes were 0.7% (3/422), 2.6% (11/422), 15.4% (65/422), 16.6% (70/422), and 64.7% (273/422), respectively. BI-RADS classification of BRCA1 mutation-associated patients was statistically lower than those without BRCA1 mutation (U = 6094.0, P = 0.022) (Table 2).

Discussion

The imaging characteristics of BRCA1 mutations-associated breast cancer

Shape and edge characteristics of BRCA1 mutations-associated breast cancer lumps: in 36 cases of BRCA1 mutations-associated breast lumps, 16.7% (6/36) tumors had forms for oval, while 7.8% (33/422) shaped oval in the group without BRCA1 mutation. The trend of presenting form performances as benign breast lumps in BRCA1 mutations-associated breast cancer lumps could be seen. It is worth noticing that in 36 cases of BRCA1 mutationassociated breast cancer lumps, and the most common edge was microlobulated, 50.0% (18/36) (Figure 1), followed by burr or crab-like, 33.3% (12/36): While the most common breast lumps edge was burr or crab-like, 41.9% (177/422), followed by microlobulated, 32.5% (137/422) in group without BRCA1 mutation. It might be associated with BRCA1 mutations in breast cancer biological characteristics. Due to some benign tumors such as fibroadenoma and lobulated edge, there were certain difficulties in differential diagnosis.

Ultrasonic characteristics inside the lesions and rear echo of BRCA1 mutation-associated breast cancer: The inside ultrasonic performances of the BRCA1 mutation-associated lesions tend to appear with liquefaction necrosis, and preform as mixed echo (Figure 2). At the same time, the BRCA1 mutation rate was 17.0% (8/47) in breast cancer lumps with mixed echo inside them, which was much higher than lumps with low echo-level or without liquefaction necrosis inside. The mechanism of BRCA1 mutations-associated breast lesions tending to appear with liquefaction necrosis remained to be further studied, but it also prompted us to suggest that breast cancer patients with liquefaction necrosis inside the lumps should conduct BRCA1 gene mutation detection.

The rear echo characteristics of the mass was closely related to the mass internal composition [9]. In this study, 63.9% (23/36) BRCA1 mutations breast lumps were presented with enhancement, unchanged or mixed rear echo (**Figure 3**); while in group without BRCA1 mutation cases, 51.9% (219/422) lumps were presented with enhanced, unchanged or mixed rear echo, and the former was higher than the latter, but there was no significantly statistical differences.

Internal calcification features of BRCA1 mutation-associated breast cancer: Kass et al [10] found that compared to group without BRCA1 mutation, fewer BRCA1 mutation-associated lumps appeared with internal microcalcification. 50.0% (18/36) cases appeared with internal microcalcification in the BRCA1 mutationassociated breast cancer lumps; and 60.9% (257/422) cases appeared with internal microcalcification in the group without BRCA1 mutation lumps; the former calcification detection rate was slightly lower than the latter.

The growth direction, CDFI and UE features of BRCA1 mutation-associated breast cancer lumps: the statistical difference between ultrasonographic features of the growth direction, CDFI and UE in BRCA1 mutation-associated breast cancer and those in group without BRCA1 mutation was not significant.

BI-RADS classification of BRCA1 mutationsassociated breast cancer: Mesurolle et al. [11] founded that compared with BRCA1 mutationassociated breast cancer and group without BRCA1/2 mutation, the BRCA1 mutation-asso-

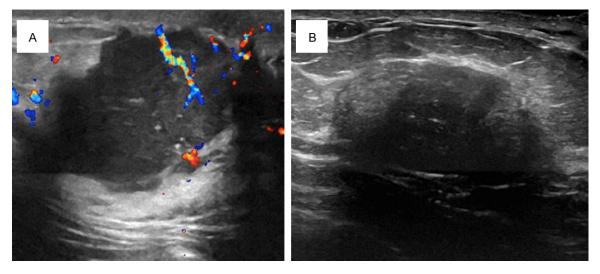

Figure 3. A: BRCA1 mutation-associated breast cancers are more likely to present with enhancement, unchanged or mixed rear echo; B: Breast cancer without BRCA1 mutation are more likely to present with enhanced, unchanged or mixed rear echo.

ciated breast cancer lumps appeared to have less malignant signs, and mostly diagnosed as BI-RADS class 4 lesions, but fewer BRCA1 mutation-associated breast cancer lump were diagnosed as BI-RADS class 3 lesions. In this study, the BI-RADS classification of 36 cases of BRCA1 mutation patients were obvious lower than patients without BRCA1 mutation (U = 6094.0, P = 0.022); In BRCA1 mutation patients, BI-RADS class 5 lesions were the most, accounted for 50.0% (18/36), followed by the BI-RADS class 4 lesions, 41.7% (15/36), among them class 4A, 4B, 4B were 4, 5 and 6 cases respectively; BI-RADS class 3 lesions only accounted for 8.3% (3/36).

Some researches [12] showed that the molybdenum target inspection results were not ideal for high-risk breast cancer female to take once half a year. Although breast MRI has high sensitivity and accuracy, but it was more expensive. Ultrasound is economic, simple, and beyond radioactive injury, which is more acceptable for patient, especially that UE has important application value in the early diagnosis of small breast cancer. Therefore, for BRCA1 mutation carriers, we suggest applying ultrasound examination, which can improve the detection rate of early stage of breast cancer.

In conclusion, BRCA1 mutations-associated breast cancer shows different ultrasonographic features between groups with or without BRCA1 mutations: the former usually appears to be microlobulated rather than burr or crab-like edges, and liquefaction necrosis usually appears inside the lump and performs to be mixed internal echo; and the BI-RADS classification is obvious lower than the latter group.

Acknowledgements

This study was supported by Chinese National Natural Science Foundation (No. 81160280). The authors declare no conflict of interest.

Disclosure of conflict of interest

None.

Address correspondence to: Zhixian Li, Department of Diagnostic Ultrasound, First Affiliated Hospital of Guangxi Medical University, No. 22 Shuangyong Road, Nanning 530021, Guangxi, China. Tel: +86-771-5356706; E-mail: lizhixiandoc@163.com

References

- DeSantis C, Siegel R, Bandi P, Jemal A. Breast cancer statistics, 2011. CA Cancer J Clin 2011; 61: 409-418.
- [2] Jemal A, Bray F, Center MM, Ferlay J, Ward E, Forman D. Global cancer statistics. CA Cancer J Clin 2011; 61: 69-90.
- [3] Siegel R ND, Jemal A. Cancer statistics, 2012. CA Cancer J Clin 2012; 62: 10-29.
- [4] Radiology ACo. ACR BI-RADS: Ultrasound[M]// ACR. Breast Imaging Reporting and Data System Breast Imaging Atlas. Reston, VA: American College of Radiology; 2003.

- [5] Costantini M, Belli P, Lombardi R, Franceschini G, Mule A and Bonomo L. Characterization of solid breast masses: use of the sonographic breast imaging reporting and data system lexicon. J Ultrasound Med 2006; 25: 649-659; quiz 661.
- [6] Ophir J, Cespedes I, Ponnekanti H, Yazdi Y and Li X. Elastography: a quantitative method for imaging the elasticity of biological tissues. Ultrason Imaging 1991; 13: 111-134.
- [7] Barr RG, Destounis S, Lackey LB 2nd, Svensson WE, Balleyguier C and Smith C. Evaluation of breast lesions using sonographic elasticity imaging: a multicenter trial. J Ultrasound Med 2012; 31: 281-287.
- [8] Bartolotta TV, lenzi R, Cirino A, Genova C, lenzi F, Pitarresi D, Safina E and Midiri M. Characterisation of indeterminate focal breast lesions on grey-scale ultrasound: role of ultrasound elastography. Radiol Med 2011; 116: 1027-1038.
- [9] Hamilton LJ, Evans AJ, Wilson AR, Scott N, Cornford EJ, Pinder SE, Khan HN and Macmillan RD. Breast imaging findings in women with BRCA1- and BRCA2-associated breast carcinoma. Clin Radiol 2004; 59: 895-902.

- [10] Kaas R, Kroger R, Peterse JL, Hart AA and Muller SH. The correlation of mammographicand histologic patterns of breast cancers in BRCA1 gene mutation carriers, compared to age-matched sporadic controls. Eur Radiol 2006; 16: 2842-2848.
- [11] Mesurolle B, Kadoch L, El-Khoury M, Lisbona A, Dendukuri N and Foulkes WD. Sonographic features of breast carcinoma presenting as masses in BRCA gene mutation carriers. J Ultrasound Med 2007; 26: 817-824.
- [12] Causer PA, Jong RA, Warner E, Hill K, Wong JW, Curpen BN and Plewes DB. Breast cancers detected with imaging screening in the BRCA population: emphasis on MR imaging with histopathologic correlation. Radiographics 2007; 27 Suppl 1: S165-182.