Original Article High mobility group protein B1 (HMGB1) increased in kidney tissues of patients with lupus nephritis

Zhen Jian Xu¹, Jun Lv¹, Sha Fu¹, Jun Zhe Chen¹, Hui Yang¹, Xiao Mei Li¹, Ying Tang¹, Charles Qian Wang², An Ping Xu¹

¹Department of Nephrology, Sun Yat-sen Memorial Hospital, Sun Yat-sen University, Guangzhou, China; ²Prince of Wales Hospital, University of New South Wales, Randwick, Sydney, New South Wales, Australia

Received October 14, 2015; Accepted April 13, 2017; Epub June 1, 2017; Published June 15, 2017

Abstract: High mobility group protein B1 (HMGB1) is both a nuclear and cytosolic protein that is increasingly recognized as an important pro-inflammatory mediator, actively secreted from monocytes and macrophages, and passively released from necrotic cells. Systemic lupus erythematosus (SLE) is a chronic inflammatory autoimmune disease, characterized by in the appearance of varying circulating autoantibodies, immune complex deposition, and multisystem involvement. Lupus nephritis (LN) is considered one of the most serious manifestations of systemic lupus erythematosus. The aim of this study was to investigate the expression of high mobility group protein B1 (HMGB1) in the kidney tissue of patients with lupus nephritis. The study population consisted of 40 SLE patients. Among the renal biopsies of these patients, 3 showed Class III, 20 showed Class IV, 17 showed Class V LN. We carried out immunohistochemistry with HMGB1 antibodies and analyzed the expression and distribution of HMGB1 in all 40 renal biopsies. Clinical parameters were assessed according to routine procedure. We found that the expression of HMGB1 in Class III + IV and Class V LN groups in glomerular, tubular-interstitial biopsies was significantly higher than in the control group. In contrast to the normal control group, the positive expression of HMGB1 was not only within the nucleus, but also cytoplasmic and extracellular; the expression of HMGB1 in LN was positively correlated with SLE disease activity score (SLEDAI) and the activity index of kidney tissue. The expression of HMGB1 was significantly increased in the kidney tissue of patients with lupus nephritis and positively related to disease activity and renal pathological damage.

Keywords: High mobility group protein B1 (HMGB1), lupus nephritis (LN)

Introduction

Systemic lupus erythematosus (SLE) is a chronic inflammatory autoimmune disease, characterized by a variety of circulating autoantibodies, immune complex deposition, and multisystem involvement [1]. Lupus nephritis (LN) is considered one of the most serious organ manifestations of systemic lupus erythematosus. Although the pathogenesis of LN has been well researched and with improved treatment programs implemented, LN is still one of the leading causes of death for patients with SLE [2].

High mobility group protein B1 (HMGB1) is ubiquitous in eukaryotes, which, primarily in combination with DNA in cells, is involved in DNA replication, transcription, translation and regulating several vital metabolic activities [3-6]; The molecular weight of human HMGB1 is approximately 30 kD, with genes of the protein located on chromosome 13q12 [7-12]. HMGB1 is released extracellularly both actively and passively. Following immune activation such as through monocyte/macrophage, dendritic and epithelial cell pathways, intracellular HMGB1 can be actively secreted into the extracellular space [13, 14]; whereas in the necrotic or damaged cells, cell membrane integrity has been disrupted, which leads to chromosome acetylation, HMGB1 segregation from the chromosome, and its passive release into the extracellular space [15, 16]. Extracellular HMGB1 is involved in various metabolic activities, such as cellular proliferation, differentiation, tumorneogenesis, angiogenesis, sepsis and the like. Currently, it has come our attention that HMGB, as a late inflammation mediator, participates in

Table 1. Scoring criteria of renal tissue activity index					
	1 Point	2 Points	3 Points		
Glomerular					
Cell quantity (cells/gcs)	120-150	151-230	>230		
Leukocyte infiltration (cells/gcs)	<2	2-5	>5		
Nuclear fragmentation (%)	<25	25-50	>50		
Loop necrosis (%)*	<25	25-50	>50		
Platinum ears (%)	<25	25-50	>50		
Transparent thrombosis (%)	<25	25-50	>50		
Cellular crescents (%)*	<25	25-50	>50		
Interstitial cell infiltration	small	medium	large		
Arterial necrosis or cell infiltration	If yes, 2 points				

Note: *Points ×2.

the response of heavy inflammation, and as a cytokine is involved in intracellular signal transduction [17-24].

Previous studies have confirmed that HMGB1 is involved in the pathogenesis of several autoimmune diseases including rheumatoid arthritis [25, 26], ANCA associated vasculitis [27], systemic lupus erythematosus [28-32] and other autoimmune diseases [33, 34]. Nevertheless, there is limited research with regards to high mobility group protein B1 (HMGB1) in lupus nephritis, particularly in kidney tissue expression of patients with untreated lupus nephritis. and the relationships between HMGB1 and LN. Thus, this study researched the expression of high mobility group protein B1 (HMGB1) in the kidney tissue of patients with lupus nephritis, and aimed to explore its significance in LN.

Materials and methods

Subjects

Experimental group: kidney tissue biopsy specimens were obtained from 40 cases of patients with LN in Sun Yat-sen Memorial Hospital between January 2007 and February 2013, All the patients fulfilled the classification criteria for SLE revised by ACR in 1997, and kidney damage was confirmed by biopsy or proteinuria (24 h), exceeding 0.5 g Renal biopsy by the ISN/ RPS (International society of Nephrology/Renal Pathology Society) lupus nephritis classification criteria of 2003 [35], with 23 cases of Class III + IV group (3 cases of Class III, 20 cases of Class IV), 17 cases of Class V group. Of the patients, there were 4 males and 36

females, aged 13-61 years (mean 27.15 ± 11.31). The patients were not treated with glucocorticoids and (or) an immunosuppressant before admission.

Control group: 10 cases of normal kidney tissue, obtained distal to the tumor site during kidney tumor resection at this hospital.

This study was approved and monitored by the Ethics Committee of Sun Yat-sen Memorial Hospital.

Methods

Patient's laboratory data was collected: 24hour urinary protein, BUN, creatinine, erythrocyte sedimentation rate (ESR), C-reactive protein (CRP), complement C3, C4 and the SLE disease activity scores (SLEDAI) [36] according to patient history, combined with physical examination and laboratory test results.

Immunohistochemistry experiments on renal tissue HMGB1: Immunohistochemistry was performed on 4-µm sectioned paraffin-embedded renal biopsy specimens. After deparaffining with xylene and rehydrating with graded ethanol, sections were incubated with 3% hydrogen peroxide for 10 min to block endogenous peroxidase activity. After microwave antigen retrieval in a boiled water bath for 8 minutes in 1 mmol/L EDTA (pH = 8.0), the sections were incubated with rabbit anti-HMGB1 monoclonal antibody (1:200) (cell signaling technology, USA) for 16 hours at 4°C, After rinsing in PBS, according to the instructions, adding goat anti-rabbit IgG after horseradish peroxidase (HRP) link and incubated at room temperature for 30 min, and finally observed under a microscope with freshly prepared DAB color. The color of positive products showed brown.

Quantify: When the nucleus and (or) clear brown granules appear in the cytoplasm during immunohistochemical staining, it means they are positive cells. For quantifying positive expression, the expression of HMGB1 was assessed by counting the number of HMGB1 positive cells, respectively, in at least 10 glomerular profiles and 10 high-power (×400) fields of tubulointerstitium randomly chosen for each

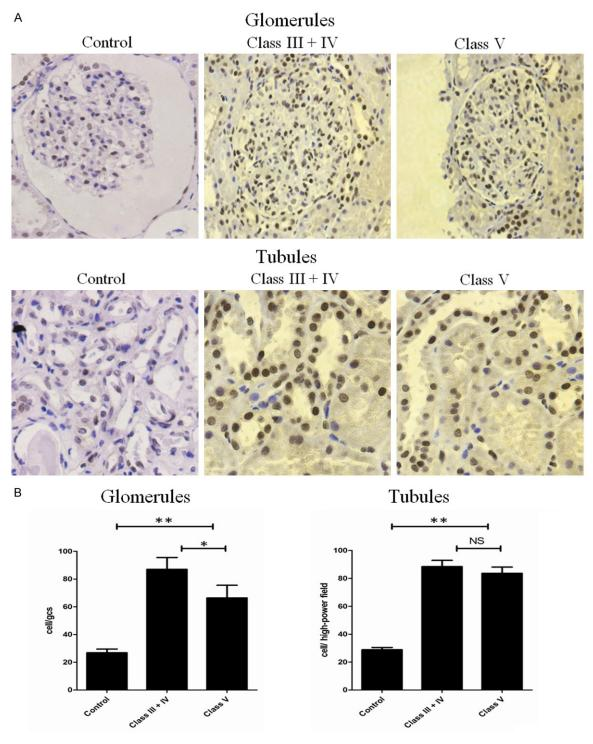

Figure 1. The expression of HMGB1 was significantly increased in the kidney tissue of patients with lupus nephritis. (A) The expressions of HMGB1 in Class III + IV and Class V LN group were significantly higher than that within the control group (P<0.01) in glomeruli and tubularinterstitial areas. (B) Compared with Class V LN group, the expression of HMGB1 in Class III + IV group's glomeruli areas was statistically significant increase (P<0.05). There is no statistical difference between the expression of HMGB1 in tubularinterstitial areas of Class III + IV group and Class V LN group.

kidney. The mean number of positive cells in one glomerulus and per high-power area of tubulointerstitium was calculated. The extent of proliferation of glomerular cells have also been classified: Semi-quantitative classifications to assess the degree of prolifer-

Int J Clin Exp Pathol 2017;10(6):6875-6881

Table 2. Clinica	I data of control	I and LN patients
------------------	-------------------	-------------------

	Control (n = 10)	Class III + IV (n = 23)	Class IV (n = 17)
BUN ((mmol/L))	3.83 ± 1.04	9.89 ± 6.22	7.78 ± 5.22
Serum creatinine ((umol/L))	99.00 ± 19.44	166.61 ± 66.1	128.06 ± 58.99
24-hour urinary protein (g)	-	2.79 ± 2.37	2.47 ± 1.95
ESR ((mm/h))	-	82.92 ± 8.77	61.50 ± 10.25
CRP (mg/L)	-	7.37 ± 3.74	4.68 ± 2.13
Complement C3 (mg/L)	-	550.67 ± 92.09	738.88 ± 112.70
Complement C4 (mg/L)	-	92.83 ± 20.46	121.94 ± 27.93
SLEDAI	-	15.17 ± 1.17	13.69 ± 1.20

The HMGB1 positive cells in glomeruli and tubularinterstitial areas were positively correlated with disease activity

The clinical laboratory data of patients (**Table 2**), among which the HMGB1 positive cells in glomeruli ($r^2 = 0.602$, P<0.01) and tubuloint-erstitial ($r^2 = 0.713$, P<

ation of renal glomerular tissue cells was conducted [37].

Renal tissue activity index of LN patients (active index, AI) [38]: Indicators of renal tissue activity index (**Table 1**) include:

Statistical analysis

Computer-based statistical analysis was performed by using SPSS 13.0 software. All data is presented as means \pm SD. Differences between groups was evaluated by one-way ANOVA, Correlation analysis was assessed by Pearson or Spearman rank correlations. Statistical significance was defined as P<0.05.

Results

The expression of HMGB1 was significantly increased in the kidney tissue of patients with lupus nephritis

In normal kidney tissue, a small amount of HMGB1-positive cells may be observed, distributed in glomerular mesangial cells, podocytes and tubular epithelial cell nuclei. The expressions of HMGB1 in Class III + IV and Class V LN group were significantly higher than that within the control group (P<0.01) in glomeruli and tubularinterstitial areas, the HMGB1 positive signals of LN group was distributed not only in the nucleus, but also within the cytoplasm and outside of cells (Figure 1A). Compared with Class V LN group, the expression of HMGB1 in Class III + IV group's glomeruli areas was statistically significant increase (P<0.05). There is no statistical difference between the expression of HMGB1 in tubularinterstitial areas of Class III + IV group and Class V LN group (Figure 1B).

0.01) were positively correlated with SLEDAI. However, the amount of HMGB1 positive cells in the glomeruli or tubulointerstitial areas were not positively correlated with 24-hour urinary protein excretion, blood urea nitrogen, creatinine, erythrocyte sedimentation rate (ESR), C -reactive protein (CRP), or complement C3, C4 (**Figure 2**).

HMGB1 positive cells in glomeruli was positively correlated with renal pathological damage

In this study, we found the HMGB1 positive cells in glomeruli was positively correlated with the degree of proliferation of glomerular cells and the renal tissue activity index ($r^2 = 0.556$, P<0.05) (Figure 3).

Discussion

SLE (systemic lupus erythematosus) is an autoimmune connective tissue disease, of which lupus nephritis (LN) is one of the most common serious complications and the main causes of death. Dysregulation of the immune system plays a dominant role in the pathogenesis of SLE and LN, especially the role of cytokines concerned in the process of lesions and progression. HMGB1, as a late mediator and a novel cytokine, plays a dominant role in the autoimmune disease. Previous studies have confirmed that HMGB1 is associated with the pathogenesis of rheumatoid arthritis, ANCA associated vasculitis, Sjogren's syndrome, systemic lupus erythematosus and other autoimmune diseases.

In this present study, we focused on the expressions of HMGB1 in kidney tissues of patients with lupus nephritis by using immunohistochemical staining to detect HMGB1's localization and expression. Results show that in the

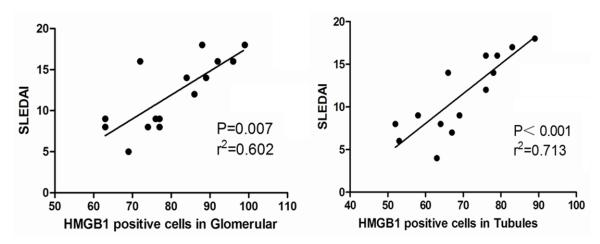

Figure 2. The HMGB1 positive cells in glomeruli and tubularinterstitial areas were positively correlated with disease activity. The HMGB1 positive cells in glomeruli ($r^2 = 0.602$, P<0.01) and tubulointerstitial ($r^2 = 0.713$, P<0.01) were positively correlated with SLEDAI.

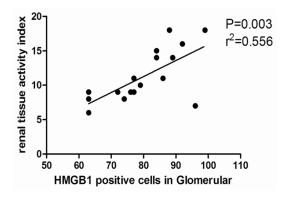

Figure 3. HMGB1 positive cells in glomeruli was positively correlated with renal pathological damage. The HMGB1 positive cells in glomeruli was positively correlated with the degree of proliferation of glomerular cells and the renal tissue activity index ($r^2 = 0.556$, P<0.05).

normal control group, there is only a small amount HMGB1 expression in glomerular and tubulointerstitial epithelial cells, which indicates that in renal tissue under normal physiological conditions, HMGB1 is a typical chromosome-binding protein, combined with DNA molecules non-specificity, participating in DNA replication, transcription, translation, DNA repair and a series of important metabolic activities. HMGB1 protein expression in kidney tissues of patients with lupus nephritis is significantly higher than that in the control group, and is expressed not only in the nucleus of glomerular and tubular cells, but also in the cytoplasm and outside of the cell, indicating that the pathogenesis of lupus nephritis is associated with increased HMGB1 expression. HMGB1 is likely to play a role of inflammatory mediators and (or) cytokines, participating in the high inflammatory response.

We have found that HMGB1-positive cells in glomeruli and tubular endoplasm was positively correlates with SLE disease activity score (SLEDAI), consistent with the results of Li's research on serum HMGB1 levels and disease activity of patients with SLE [30]. We have also detected HMGB1 expression is strongly positive in the glomeruli with significant cell proliferation, the amount of HMGB1-positive cells in glomeruli is positively correlated with renal tissue activity index, indicating that the increased expression of HMGB1 may be involved in glomerular cell proliferation, inflammatory cell infiltration, etc. It is unclear yet whether the highly expressed HMGB1 in glomeruli is released by the peripheral immune cells or immune cells infiltrated in renal tissue synthesis, or whether it is synthesized and shifted by mesangial cells and endothelial cells. However, what we are clear on is that the HMGB1 expression levels in renal tissue of LN patients have positive correlations with clinical laboratory data and with renal pathology, which indicates that HMGB1 is closely related to the disease activity of lupus nephritis.

HMGB1 needs to combine with its' respective receptors when it plays a role in lupus nephritis. Receptor for advanced glycoslyation end products (RAGE) is the most important receptor of HMGB1 [39]. Yamamoto and others transferred

human's RAGE genes into mice, forcing expression of RAGE, and found that renal damage expanded, glomerular cells proliferated, and proteinuria increased in the transgenic mice [40]. RAGE combined with HMGB1 can be expressed on the cell surfaces of monocytes/ macrophages, vascular smooth muscle cells, neurons, endothelial cells, and mesangial cells of glomeruli, etc. The combination of HMGB1 and RAGE can activate a variety of intracellular signal transduction mechanisms, and stimulate inflammation. Currently, there are two signaling pathways, named mitogen-activated protein kinase (MAPK) and the shift-mediated inflammatory responses for nuclear factor NFkB. The members of Toll-like family of receptors (TLRs) are also involved in signal transduction of HMGB1, regulating transcription factor NFkB. Thus NF-kB plays a role in stimulating the maturation of immune cells and biological secretion of cytokines [41]. The effect of HMGB1 on lupus nephritis may be achieved by binding to its receptor RAGE or TLR2, TLR4, TLR9, etc, and activating these signals.

In conclusion, the expression of HMGB1 was significantly increased in the kidney tissue of patients with lupus nephritis and positively related to disease activity and renal pathological damage, which may play an important role in the pathogenesis of LN.

Disclosure of conflict of interest

None.

Address correspondence to: An Ping Xu, Department of Nephrology, Sun Yat-sen Memorial Hospital, Sun Yat-sen University, Guangzhou 510120, China. Tel: (86)20-81332487; E-mail: anpxu@163.com

References

- [1] Cervera R, Khamashta MA, Font J, Sebastiani GD, Gil A, Lavilla P, Mejía JC, Aydintug AO, Chwalinska-Sadowska H, de Ramón E, Fernández-Nebro A, Galeazzi M, Valen M, Mathieu A, Houssiau F, Caro N, Alba P, Ramos-Casals M, Ingelmo M, Hughes GR; European Working Party on Systemic Lupus Erythematosus. Morbidity and mortality in systemic lupus erythematosus during a 10-year period: a comparison of early and late manifestations in a cohort of 1,000 patients. Medicine (Baltimore) 2003; 82: 299-308.
- [2] Rahman A, Isenberg DA. Systemic lupus erythematosus. N Engl J Med 2008; 358: 929-939.

- [3] Muller S, Ronfani L, Bianchi ME. Regulated expression and subcelluar localization of HMGB1, a chromatin protein with cytokine function. J Intern Med 2004; 255: 323-343.
- [4] Voll RE, Urbonaviciute V, Furnrohr B, Herrmann M, Kalden JR. The role of high-mobility group box 1 protein in the pathogenesis of autoimmune diseases. Curr Rheumatol Rep 2008; 10: 341-342.
- [5] Pisetsky DS, Erlandsson-Harris H, Andersson U. High-mobility group box protein 1 (HMGB1): an alarmin mediating the pathogenesis of rheumati disease. Arthritis Res Ther 2008; 10: 209.
- [6] Bianchi ME, Beltrame M, Paonessa G. Specific recognition of cruciform DNA by nuclear protein HMGB1. Science 1999; 243: 1056-1059.
- [7] Yang H, Wang H, Czura CJ, Tracey KJ. The cytokine activity of HMGB1. J Leukoc Biol 2005; 78: 1-8.
- [8] Calogero S, Grassi F, Aguzzi A. The lack of chromosomal protein Hmg1 does not disrupt cell growth but causes lethal hypoglycaemia in newborn mice. Nat Genet 1999; 22: 276-80.
- [9] Bonaldi T, Längst G, Strohner R. The DNA chaperone HMGB1 facilitates ACF/CHRAC-dependent nucleosome sliding. EMBO J 2002; 21: 6865-73.
- [10] Lange SS, Reddy MC, Vasquez KM. Human HMGB1 directly facilitates interactions between nucleotide excision repair proteins on triplex-directed psoralen interstrand crosslinks. DNA Repair (Amst) 2009; 8: 865-72.
- [11] Yuan F, Gu L, Guo S, Wang C, Li GM. Evidence for involvement of HMGB1 protein in human DNA mismatch repair. J Biol Chem 2004; 279: 20935-40.
- [12] Andersson U, Erlandsson-Harris H, Yang H, Tracey KJ. HMGB1 as a DNA-binding cytokine. J Leukoc Biol 2002; 72: 1084-1091.
- [13] Wang H, Yang H, Tracey KJ. Extracellular role of HMGB1 in inflammation and sepsis. J Intern Med 2004; 255: 320-331.
- [14] Scaffidi P, Misteli T, Bianchi ME. Release of chromatin protein HMGB1 by necrotic cells triggers inflammation. Nature 2002; 418: 191-195.
- [15] Bell CW, Jiang W, Reich CF III, Pisetsky DS. The extracellular release of HMGB1 during apoptotic cell death. Am J Physiol Cell Physiol 2006; 291: C1318-C1325.
- [16] Gardella S, Andrei C, Ferrera D. The nuclear protein HMGB1 is secreted by monocytes via a non-classical, vesicle-mediated secretory pathway. EMBO Rep 2002; 3: 995-1001.
- [17] Fiuza C, Bustin M, Talwar S, Tropea M, Gerstenberger E, Shelhamer JH, Suffredini AF. Inflammation-promoting activity of HMGB1 on human microvascular endothelial cells. Blood 2003; 101: 2652-2660.

- [18] Hreggvidsdottir HS, Ostberg T, Wahamaa H. The alarmin HMGB1 acts in synergy with endogenous and exogenous danger signals to promote inflammation. J Leukoc Biol 2009; 86: 655-662.
- [19] Wahamaa H, Vallerskog T, Qin S, Lunderius C, LaRosa G, Andersson U, Harris HE. HMGB1secreting capacity of multiple cell lineages revealed by novel HMGB1 ELISPOT assay. J Leukoc Biol 2007; 81: 129-136.
- [20] Rouhiain en A, Tumova S, Valmu L. Pivotal advance: an alysis of proinflammatory activity of highly purified eukaryotic recombinant HMGB1 (amphoterin). J Leukoc Biol 2007; 81: 49-58.
- [21] Yang D, Chen Q, Yang H. High mobility group box -1 protein induces the migration and activation of human dendritic cells and acts as an alarmin. J Leukoc Biol 2007; 81: 59-66.
- [22] Treutiger CJ, Mullins GE, Johansson AS. High mobility group 1 B-box mediates activation of human endothelium. J Intern Med 2003; 254: 375-385.
- [23] Kokkola R, Andersson A, Mullins G. RAGE is the major receptor for the proinflammatory activity of HMGB1 in rodent macrophages. Scand J Immunol 2005; 61: 1-9.
- [24] Yang H, Hreggvidsdottir HS, Palmblad K. A critical cysteine is required for HMGB1 inding to Toll-like receptor 4 and activation of macrophage cytokine release. Proc Natl Acad Sci U S A 2010; 107: 11942-11947.
- [25] Kokkola R, Sundberg E. High mobility group box chromosomal protein 1: a novel proinflammatory mediator in synovitis. Arthritis Rheum 2002; 46: 2598-2603.
- [26] Goldstein RS, Bruchfeld A. Cholinergic anti-inflammatory pathway activity and high mobility group box-1 (HMGB1) serum levels in patients with rheumatoid arthritis. Mol Med 2007; 13: 210-215.
- [27] Bruchfeld A, Wendt M. High-mobility group box-1 protein (HMGB1) is increased in antineutrophilic cytoplasmatic antibody (ANCA)-associated vasculitis with renal manifestations. Mol Med 2011; 17: 29-35.
- [28] Urbonaviciute V, Furnrohr BG, Weber C. Factors masking HMGB1 in human serum and plasma. J Leukoc Biol 2007; 81: 67-74.
- [29] Jiang W, Pisetsky DS. Expression of high mobility group protein 1 in the sera of patients and mice with systemic lupus erythematosus. Ann Rheum Dis 2008; 67: 727-728.
- [30] Li J, Xie H, Wen T, Liu H, Zhu W, Chen X. Expression of high mobility group box chromosomal protein 1 and its modulating effects on downstream cytokines in systemic lupus erythematosus. J Rheumatol 2010; 37: 766-775.

- [31] Barkauskaite V, Ek M, Popovic K. Translocation of the novel cytokine HMGB1 to the cytoplasm and extracellular space coincides with the peak of clinical activity in experimentally UVinduced lesions of cutaneous lupus erythematosus. Lupus 2007; 16: 794-802.
- [32] Zickert A, Palmblad K, Sundelin B, Chavan S, Tracey KJ, Bruchfeld A, Gunnarsson I. Renal expression and serum levels of high mobility group box 1 protein in lupus nephritis. Arthritis Res Ther 2012; 14: R36.
- [33] Watanabe T, Keino H, Sato Y. High mobility group box protein - 1 in experimental autoimmune uveoret initis. Invest Ophthalmol Vis Sci 2009; 50: 2283-2290.
- [34] Popovic K, Harris HE. Increased extracellular levels of the novel proinflammatory cytokine high mobil group box chromosomal protein 1 in minor salivary glands of patien with Sjogren's syndrome. Arthritis Rheum 2006; 54: 2289-2294.
- [35] Markowits GS, D'Agati VD. The ISN/RPS 2003 classification of lupus nepritis: an assessment at 3 years. Kidney Int 2007; 71: 491-495.
- [36] Ehrenstein MR. Antinuclear antibodies and lupus: causes and consequences. Rheumatology (Oxford) 1999; 38: 691-693.
- [37] Hay EM, Bacon PA, Gordon C, Isenberg DA, Maddison P, Snaith ML, Symmons DP, Viner N, Zoma A. The BILAG index: a reliable and valid instrument for measuring clinical disease activity in systemic lupus erythematosus. Q J Med 1993; 86: 447-458.
- [38] Weening JJ, D'Agati VD, Schwartz MM. The classification of glomerulonephritis in systemic lupus erythematosus revisited. Kidney Int 2004; 65: 521-530.
- [39] Han LH, Sun WS, Ma CH. Detection of soluble TRAIL in HBV infected patients and its clinical implications. World J Gastroenterol 2002; 8: 1077-1080.
- [40] Palumbo R, Galvez BG, Pusteria T. Cells migrating to sites of tissue damage in response to the danger sign al HMGB1 require NF-kappa B activation. J Cell Biol 2007; 179: 33-40.
- [41] Liu Y, Wang Y, Yamankuchi M. Upregulation of Tol-I like recept or 2 dene expression in macrophage response to peptidoglycan and high concentration of lipopolysaccharide is involved in NF-kB activation. Infection Immun 2001; 69: 2788-2796.