Case Report

Alveolar soft part sarcoma of the uterine corpus with pelvic lymph node metastasis: case report and literature review

Lei-lei Zhang¹, Qian Tang², Zhen Wang³, Xiang-sheng Zhang⁴

¹Department of Gynecology and Obstetrics, Binzhou Medical College Affiliated Hospital, Binzhou, Shandong 256603, P. R. China; ²Department of Pathology, University of Arizona, Tucson, AZ, USA; ³Department of Molecular Pathology, Cleveland Clinic, Cleveland, OH 44195, USA; ⁴Department of Pathology, Binzhou Medical College, Binzhou, Shandong 256603, P. R. China

Received June 12, 2012; Accepted July 29, 2012; Epub September 5, 2012; Published September 15, 2012

Abstract: Alveolar soft part sarcoma (ASPS) is a rare malignant soft tissue tumor, mainly localized in the extremities, occurring principally in adolescents and young adults. ASPS is uncommon in the female genital tract, and only 37 cases have been reported so far, including 9 cases in the uterine corpus and 17 cases in the uterine cervix. We here reported a case of ASPS occurring in the lower uterine segment. The case showed typical histological and immunohistochemical features. The patient had pelvic and para-aortic lymph node metastasis. To the best of our knowledge, it is the first such case described.

Keywords: Alveolar soft part sarcoma of the uterine corpus, uterine, female genital tract

Report of case

Clinical presentation

A 57-year-old postmenoposal woman, gravida 2, para 2, with anemic for 2 years, was hospitalized because of abnormal uterine bleeding for 3 months. Ultrasonic examination and computed tomography (CT) examination revealed a mass lesion, 2.4cm in diameter, mainly located in the endometrium of lower uterine segment. Magnetic resonance imaging (MRI) and CT showed no lesions in the chest, abdomen, or extremities. Cervical Pap test showed atypical cells suggestive of malignancy. Subsequent endometrial biopsy indicated a lower-grade malignant tumor with uncertain histological type. Total hysterectomy and bilateral salpingo-oophorectomy with dissection of pelvic and para-aortic lymph nodes were performed. During the procedure enlarged paraaortic lymph nodes were noted, but no other peritoneal lesions were found. Intraoperative pelvic washing cytology was negative for malignant cells.

The patient was readmitted for further examination one month after the surgery. No abnormalities were found in both physical examination and imagine studies. No adjuvant chemotherapy was given. The patient was free of disease 9 months after the surgery.

Pathological findings

Gross examination revealed an exophytic tumor, measuring 2.4×2.0x1.8cm, located mainly in the lower uterine segment. The tumor was sharply demarcated mass and had a smooth and homogeneous, yellow-whitish surface.

The tumor was grayish, solid, with a slightly irregular border (**Figure 1**). The perimetrium, uterine cervix, and bilateral adnexas were unremarkable. Para-aortic lymph nodes were 1.2cm in aggregate.

Histologically, the tumor was composed of large, round, and polygonal neoplastic cells with distinct cell borders and abundant granular eosinophilic and vacuolated cytoplasm.

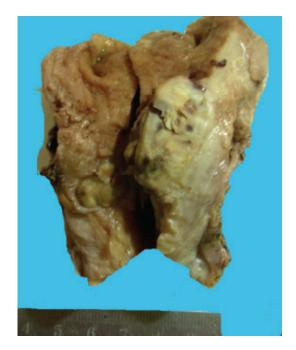

Figure 1. Tumor located mainly beneath the endometrium of lower uterine segment, measuring 2.4×2.0 cm.

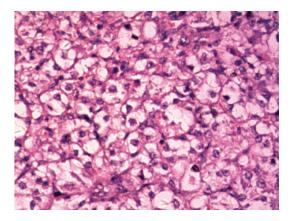

Figure 2. Tumor cells had vesicular nuclei with prominent nucleoli.

Most of the tumor cells had vesicular nuclei with prominent nucleoli (Figure 2). The tumor grew in a nest-like or organoid pattern separated by delicate fibrovascular septa (Figure 3, 4) Mitotic figures were not identified. The mass was relatively well circumscribed, except for a peripheral group of tumor cells infiltrating the surrounding fibromuscular tissue. The tumor was confined to the subendometrium of the lower uterine segment, with no involvement of the mucosa of the endocervix, or paracervical

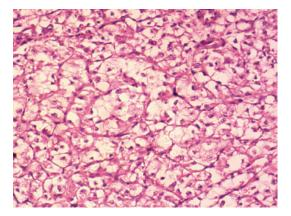

Figure 3. Tumor cells arranged in a nest-like or organoid pattern separated by delicate fibrovascular septa.

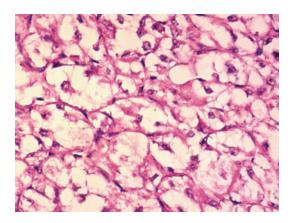

Figure 4. Figure 2 amplification.

soft tissue. The remainder of the uterus showed no evidence of tumor.

Periodic acid-Schiff (PAS) stain revealed intracellular diastase-resistant granules. PASpositive rod-like or rhomboid crystals of Some cells were identified after diastase digestion (**Figure 5**). The cytomorphological features of the metastatic tumor in para-aortic lymph nodes were the same as the tumor in the lower uterine segment (**Figure 6**).

Immunohistochemical stains were negative for AE1/AE3, EMA, SMA, desmin, S-100, HMB45, CD10, Syn, and chromogranin, CD34, VIM, 34β E12. Ki-67 was positive in 5% tumor cells. However, the tumor cell nuclei was strongly and diffusely positive for TFE3 (**Figure 7**), with a polyclonal anti-TFE antibody using the avidin-

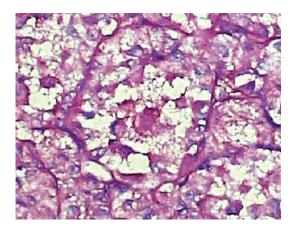

Figure 5. PAS-positive diastase-resistant intracyto-plasmic crystals.

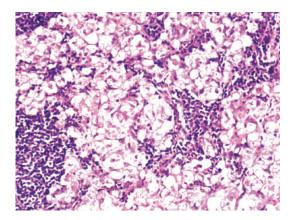

Figure 6. The metastatic carcinoma of paraaortic lymph nodes was the same as beneath the endometrium carcinoma of lower uterine segment.

biotin method. Because of the fresh tissue unavailable, the chromosomal translocation, t(X;17)(p11;q25) involving the TFE3 gene could not detected by reverse transcriptase-polymerase chain reaction.

Discussion

The first case of ASPS arising in the female genital tract was reported in 1976 by Tobon et al [1]. who described ASPS involving in the vagina in 57 year old women. Since then, 35 other cases have been reported [2-31]. Flint et al. [5] reported the first case of ASPS involving the uterine cervix and Grey [13] reported the first case of ASPS involving the uterine fondues. The largest series of ASPS involving the female genital tract (9 cases) was reported by Nielsen et al. in 1995 [19].

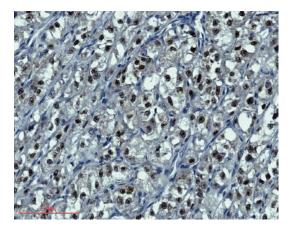

Figure 7. Tumor cells show diffuse nuclear positivity with TEF3.

Of the 38 cases reported to date (including our case), the tumors involved the vulva (1 case), vagina (6 cases), cervix (17 cases), lower uterine segment/upper cervix (3 cases), uterine corpus (9 cases, including 5 in the myometrium and 4 in the endometrium), and broad ligament (1 case). One of the tumors was described as arising in the uterus, but an exact location was not established [17].

PAS stain was performed in all but two cases [3, 20]; 24 of 36 (66.7%) had PAS + diastaseresistant crystals. PAS + diastase resistant granules were identified in the 12 remaining cases(includingourcase).Immunohistochemical staining was performed in the reported cases with variable results. The antibodies included CK, Vimentin, Desmin, SMA, HHF-35, SMKA, Myoglobin, MyoD1, S-100 HMB-45, NSE, NK1-C3, Chromo, Lu-5 and TFE3. The results were not specifically for diagnosis, but usually in an attempt to rule out other tumors in the differential diagnosis. Our case was negative for all the markers tested including AE1/AE3, EMA,SMA, desmin, S-100, HMB 45, CD10, synaptophysin, and chromogranin, except a strong nuclear expression for TFE3.

Argani et al. [31] reported strong nuclear immunoreactivity for TFE3 in tumors characterized by a chromosomal translocation involving the TFE3 gene. All 19 ASPSs and 20 of 21 pediatric renal cell carcinomas with Xp11.2 translocations stained for TFE3. Among 1,476 other tumors from 16 different organ sites, only 6 were positive (sensitivity 97.5%, specificity 99.6%). In our case, the tumor cells were

strongly positive for TFE3. The result was same as the case reported by Roma [24]. To the best of our knowledge, this is the second female genital tract ASPS reported with positive immunoreactivity for TFE3.

Among 38 cases in GYN, only 3 of cases had TFE stains, all cases were positive. Among the ASPS cases with the involvement of female genital tract, ASPSs in the uterine corpus and cervix have an apparently good prognosis compared that in the female genital tract other than uterus. Majority cases (0/9) of ASPS involving the uterine corpus were not associated with recurrence. The case during the procedure enlarged para-aortic lymph nodes were noted. Of the 20 cases involving the cervix/lower uterine segment, only one patient showed tumor metastasis [5], one recurred twice after the patient was treated with cryotherapy prior to the correct diagnosis was rendered [8], and 1 case recurred 4 years after an excisional biopsy [17]. All patients with uterine ASPS with follow-up were alive and well at the time of last follow-up. In contrast, one of six patients with vaginal ASPS died as a result of the tumor. This patient had a recurrence 4 months after local excision and external radiation therapy for a 3-cm, right vaginal wall mass. The patient died of the disease with pulmonary metastases 25 months later [4, 6]. Another patient had a recurrent 1.5-cm mass found 4 months after the initial diagnosis [10]. We here report the case involving the lower uterine segment with paraortic lymph node metastasis. To the best of our knowledge, this is the first case that patient had such presentation.

The relatively favorable prognosis of ASPS in the female genital tract (in contrast to other sites) might be related to the relatively small tumor size (<5 cm) of the tumors in almost all the cases. Roma reported a case with a total abdominal hysterectomy for uterine leiomyomas. a ASPS tumor with small size was identified accidently. The abnormal uterine bleeding may be the most symptom for the patients with ASPS in low female genital tract. Of the 20 cases arising in the cervix or lower uterine segment previously reported in the literature, 16 (80%) patients had abnormal uterine bleeding. Of the four remaining cases, two patients had a cervical nodule identified preoperatively and the other two had severe menstrual cramping. In our case, the patient had severe dysmenorrhea before the imaging examination revealed a tumor involving the lower uterine segment and upper endocervix. The patient was well without any evidence of recurrence for 9 months after the surgery. Larger number of cases with longer follow up will help to understand the nature of these unusual cases.

Address correspondence to: Dr. Xiang-Sheng Zhang, Department of Gynecology and Obstetrics, Binzhou Medical College Affiliated Hospital, Binzhou, Shandong 256603, P. R. China. Phone: +86-543-325 6329; E-mail: byxshzhang@yeah.net

Reference

- [1] Tobon H, Amortegui AJ and Murphy Al. Alveolar soft part sarcoma of the vagina. Pa Med 1976; 79: 55-57.
- [2] Kasai K, Yoshida Y and Okumura M. Alveolar soft part sarcoma in the vagina: clinical features and morphology. Gynecol Oncol 1980; 9: 227-236
- [3] Shen JT, D'Ablaing G and Morrow CP. Alveolar soft part sarcoma of the vulva: report of first case and review of literature. Gynecol Oncol 1982; 13: 120-128.
- [4] Chapman GW, Benda J and Williams T. Alveolar soft-part sarcoma of the vagina. Gynecol Oncol 1984; 18: 125-129.
- [5] Flint A, Gikas PW and Roberts JA. Alveolar soft part sarcoma of the uterine cervix. Gynecol Oncol 1985; 22: 263-267.
- [6] Zaleski S, Setum C and Benda J. Cytologic presentation of alveolar soft-part sarcoma of the vagina. A case report. Acta Cytol 1986; 30: 665-670.
- [7] Kopolovic J, Weiss DB, Dolberg L, Brezinsky A, Ne'eman Z and Anteby SO. Alveolar soft-part sarcoma of the female genital tract. Case report with ultrastructural findings. Arch Gynecol 1987; 240: 125-129.
- [8] Abeler V and Nesland JM. Alveolar soft-part sarcoma in the uterine cervix. Arch Pathol Lab Med 1989; 113: 1179-1183.
- [9] Carinelli SG, Giudici MN, Brioschi D and Cefis F. Alveolar soft part sarcoma of the vagina. Tumori 1990; 76: 77-80.
- [10] Chang HC, Hsueh S, Ho YS, Chang MY and Soong YK. Alveolar soft part sarcoma of the vagina. A case report. J Reprod Med 1994; 39: 121-125.
- [11] Burch DJ, Hitchcock A and Masson GM. Alveolar soft part sarcoma of the uterus. case report and review of the literature. Gynecol Oncol 1994; 54: 91-94.
- [12] Foschini MP, Eusebi V and Tison V. Alveolar soft part sarcoma of the cervix uteri. A case

ASPS of the uterine corpus

- report. Pathol Res Pract 1989; 184: 354-358; discussion 359-360.
- [13] Gray GF Jr, Glick AD, Kurtin PJ and Jones HW, 3rd. Alveolar soft part sarcoma of the uterus. Hum Pathol 1986: 17: 297-300.
- [14] Sahin AA, Silva EG and Ordonez NG. Alveolar soft part sarcoma of the uterine cervix. Mod Pathol 1989; 2: 676-680.
- [15] Nolan NP and Gaffney EF. Alveolar soft part sarcoma of the uterus. Histopathology 1990; 16: 97-99.
- [16] Guillou L, Lamoureux E, Masse S and Costa J. Alveolar soft-part sarcoma of the uterine corpus: histological, immunocytochemical and ultrastructural study of a case. Virchows Arch A Pathol Anat Histopathol 1991; 418: 467-471.
- [17] Heimann P, Devalck C, Debusscher C, Sariban E and Vamos E. Alveolar soft-part sarcoma: further evidence by FISH for the involvement of chromosome band 17q25. Genes Chromosomes Cancer 1998; 23: 194-197.
- [18] Morimitsu Y, Tanaka H, Iwanaga S and Kojiro M. Alveolar soft part sarcoma of the uterine cervix. Acta Pathol Jpn 1993; 43: 204-208.
- [19] Nielsen GP, Oliva E, Young RH, Rosenberg AE, Dickersin GR and Scully RE. Alveolar soft-part sarcoma of the female genital tract: a report of nine cases and review of the literature. Int J Gynecol Pathol 1995; 14: 283-292.
- [20] Wang NP, Bacchi CE, Jiang JJ, McNutt MA and Gown AM. Does alveolar soft-part sarcoma exhibit skeletal muscle differentiation? An immunocytochemical and biochemical study of myogenic regulatory protein expression. Mod Pathol 1996; 9: 496-506.
- [21] Radig K, Buhtz P and Roessner A. Alveolar soft part sarcoma of the uterine corpus. Report of two cases and review of the literature. Pathol Res Pract 1998; 194: 59-63.
- [22] Zhang JK, Yan GH, Yang YB. Alveolar soft part sarcoma of the uterine cervix: a case report. J Hebei Med Coll Cont Educ (Chin) 2001; 18: 4-5
- [23] Wang M, Tian YX. Alveolar soft part sarcoma of the uterine cervix: a case report. Henan J Oncol (Chin) 2002; 15: 91-92.
- [24] Roma AA, Yang B, Senior ME and Goldblum JR. TFE3 immunoreactivity in alveolar soft part

- sarcoma of the uterine cervix: case report. Int J Gynecol Pathol 2005; 24: 131-135.
- [25] Fadare O. Uncommon sarcomas of the uterine cervix: a review of selected entities. Diagn Pathol 2006; 1: 30.
- [26] Kasashima S, Minato H, Kobayashi M, Ueda Y, Oda Y, Hashimoto S and Inoue M. Alveolar soft part sarcoma of the endometrium with expression of CD10 and hormone receptors. APMIS 2007; 115: 861-865.
- [27] Gitau GM, Shepherd JH, Hughes G, Oriolowo A and Yiannakis D. Alveolar soft part sarcoma of the uterine cervix. Int J Gynecol Cancer 2008; 18: 853-856.
- [28] Guntupalli S, Anderson ML and Bodurka DC. Alveolar soft part sarcoma of the cervix: case report and literature review. Arch Gynecol Obstet 2009; 279: 263-265.
- [29] Petersson F and Michal M. Minute alveolar soft part sarcoma of the endocervix: the smallest ever published case. Appl Immunohistochem Mol Morphol 2009; 17: 553-556.
- [30] Mu YL, Liu M, Shi M, Zhao XB, Yin FB, Tang CS and Yelian FD. Clinical analysis of alveolar softtissue sarcoma of the uterine cervix: a case report. Chin Med J (Engl) 2010; 123: 1612-1614.
- [31] Argani P, Lal P, Hutchinson B, Lui MY, Reuter VE and Ladanyi M. Aberrant nuclear immunoreactivity for TFE3 in neoplasms with TFE3 gene fusions: a sensitive and specific immunohistochemical assay. Am J Surg Pathol 2003; 27: 750-761.