Original Article Hepatorenal syndrome: insights into the mechanisms of intra-abdominal hypertension

Yizhong Chang^{1*}, Xiaolong Qi^{1*}, Zhiwei Li^{2*}, Fei Wang¹, Shenglan Wang¹, Zhaojie Zhang¹, Chaohui Xiao², Tongling Ding², Changqing Yang¹

¹Division of Gastroenterology and Hepatology, Tongji Hospital, Tongji University School of Medicine, Shanghai 200065, China; ²Division of Hepatobiliary Surgery, 302 Hospital of Chinese People's Liberation Army, Beijing 100039, China. ^{*}Equal contributors.

Received August 15, 2013; Accepted September 17, 2013; Epub October 15, 2013; Published November 1, 2013

Abstract: Objective: Hepatorenal syndrome is one of the serious complications of cirrhosis and closely associated with the increasing intra-abdominal pressure (IAP). The study aims to explore the potential mechanism of intra-abdominal hypertension in the development of hepatorenal syndrome in mouse models. Methods: Eighty male mice were randomly divided into model group (subcutaneous injection of carbon tetrachloride) and control group (subcutaneous injection of olive oil). After 12 weeks, parts of the mice were sacrificed and liver histopathology was detected. Then, albumin (30 g/L) and normal saline were separately injected into the peritoneal cavity of mice to induce the different IAP levels (0, 5, 10 and 20cmH₂O). Blood urea nitrogen, serum creatinine and renal histopathology were examined 24 hours later. Results: Blood urea nitrogen and serum creatinine levels were statistically significant high in the group of IAP= 10 and 20cmH₂O as compared with the IAP= 0cmH_2O . From results of renal histopathology, the constrictive renal tubular lumen and inflammatory infiltration in the interstitial were observed in group of IAP= 5 and 10cmH_2O . Besides, the formed casts and hyperemia in the renal interstitial could be detected in group of IAP= 20cmH_2O . The cellular swelling and edema of renal tubular epithelial cells were found in model group simultaneously. Conclusions: Our study suggested that intra-abdominal hypertension was a significant pathological mechanism and a potential independent risk factor of hepatorenal syndrome.

Keywords: Intra-abdominal hypertension, hepatorenal syndrome, abdominal compartment syndrome, cirrhosis

Introduction

Hepatorenal syndrome (HRS) is one of the serious complications in the end-stage liver disease [1-3]. The peripheral vasodilatation is regarded as the classic pathological mechanism in the development of HRS, which is associated with the increasing intra-abdominal pressure (IAP) [4, 5]. In clinical practice, IAP could be elevated with the accumulation of ascites in cirrhotic patients. Besides, oliguria would suddenly appear and the increased blood urea nitrogen (BUN) and serum creatinine (SCr) could be detected [6-8]. However, the specific role of IAP in the HRS and its relationship with cirrhosis remains unknown. The aim of this study is to investigate the correlation between intra-abdominal hypertension (IAH) and HRS in mouse models. In addition, we attempt to elaborate the specific effect of IAH in the development of HRS.

Materials and methods

Animals

The study was carried out in strict accordance with the institution's guidelines for experimental animals. The protocol was approved by the Animal Experimental Ethics Committee of Tongji Hospital, Tongji University. Male ICR mice, weighing 3035 g (n=80), were housed under standard conditions at constant room temperature, humidity and regular 12 h/12 h light/dark cycles. The mice had free access to water and were fed with standard diet.

Animal model of cirrhosis

Eighty male ICR mice were randomly divided into two groups: model group (subcutaneous injection of carbon tetrachloride, 0.3 ml/100g, 3 times/week) and control group (subcutane-

Mechanisms of IAH in HRS

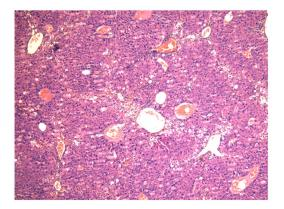

Figure 1. Liver pathologic changes of model group (hematoxylin-eosin stain), ×40.

ous injection of olive oil, 0.3 ml/100g, 3 times/ week). Parts of the mice in the model group were sacrificed 12 weeks later and the liver histopathology was examined to ensure a cirrhotic model.

Animal model of IAP

The mice in model and control group were separately randomly divided into 4 sub-groups (7 mice per sub-group). Different volume of albumin (30 g/L) and normal saline were injected into the peritoneal cavity of mice to model the different IAP (0, 5, 10 and $20 \text{cmH}_2\text{O}$). Abdominal circumference and body weight of each mouse were monitored during the modeling. Albumin and normal saline and were added separately to retain the certain IAP as the circumference or weight decreased by 10%. All the mice were sacrificed 24 hours later.

IAP measurement

A midline incision was performed and a percutaneous peripheral intravenous catheter was introduced into the peritoneal cavity. The IAP was recorded continuously with this catheter connected to a pressure transducer from a monitor system (Petas, KMA 275, Ankara, Turkey).

BUN and SCr determination

Blood samples of all the mice were collected and stored at -20 °C until examination. BUN and SCr were measured using an enzymatic method in the Central Laboratory of Clinical Chemistry in Tongji Hospital, Tongji University.

Histopathology

After the sacrifices of each mouse, specimens of liver and kidney were surgically removed and fixed in neutral buffered formalin. The samples were then sectioned in the coronal plane (5 μ m slice thickness) and prepared with hematoxylin and eosin staining for routine light microscopy. Histopathological assessment was performed by two experienced pathologists.

Statistical analysis

Categorical variables were presented as frequencies and percentages, with continuous variables as mean \pm SD. The difference between the control and model group were analyzed by Student's *t* test. All the data were calculated by SPSS14.0 (SPSS, Inc., Chicago, IL, USA). *P*< 0.05 was considered as statistical significance.

Results

Cirrhotic mouse models

Compared with the normal in control group, the shape of liver in model group was rough and small nodules could be seen. According to pathological examination, hepatocytes arranged disorderly and the regenerated nodules were detected (**Figure 1**).

BUN and SCr levels

BUN levels in control group of IAP= 0 cmH_20 was 9.1±0.8 mmol/L. It was significant elevated in group of IAP= 10 cmH_20 (11.6±1.0 mmol/L, *P*< 0.05) and IAP= 20 cmH_20 (13.5±2.0 mmol/L, *P*< 0.01). In model group, the baseline of BUN levels was 9.2±0.6 mmol/L. A significant increase could also be observed in the IAP= 10 cmH_20 (11.3±1.6 mmol/L, *P*< 0.01) and IAP= 20 cmH_20 (14.8±1.9 mmol/L, *P*< 0.01) (Table 1).

The similar change of SCr levels was detected. The baseline levels were 94.4 \pm 6.9 µmol/L in control and 94.3 \pm 6.6 µmol/L in model group, respectively. It increased greatly in control group of IAP= 10cmH₂O (114.4 \pm 8.4 µmol/L, *P*< 0.01) and IAP= 20cmH₂O (130.5 \pm 9.8, *P*< 0.01). For the model group, it significant elevated to the IAP= 10cmH₂O (128.3 \pm 10.9 µmol/L, *P*< 0.01) and IAP= 20cmH₂O (140.5 \pm 13.9, *P*<

	Table 1	. BUN and	SCr levels	with	different IAP
--	---------	-----------	------------	------	---------------

	Control Group				Model Group			
IAP (cmH ₂ 0)	0	5	10	20	0	5	10	20
BUN (mmol/L)	9.1±0.8	9.3±0.9	$11.6 \pm 1.0^{*}$	13.5±2.0**	9.2±0.6	9.6±0.9	11.3±1.6 [∆]	14.8±1.9 [∆]
SCr (µmol/L)	94.4±6.9	96.9±7.8	114.4±8.4**	130.5±9.8**	94.3±6.6	95.4±6.9	128.3±10.9 [△]	140.5±13.9 [△]

*Compared with the IAP= 0cmH₂O in control group, P< 0.05; **compared with the IAP= 0cmH₂O in control group, P< 0.01; ^Δcompared with the IAP= 0cmH₂O in model group, P< 0.01. BUN, blood urea nitrogen; SCr, serum creatinine; IAP, intra-abdominal pressure.

0.01) (**Table 1**). Interestingly, there were no significant differences of BUN and SCr levels in the groups of the same IAP.

Renal histopathology

According to renal specimen (hematoxylineosin stain, ×200), the renal tubular epithelial cells and lumen were normal in both group of IAP= 0cmH_oO (Figures 2A and 3A). The constrictive renal tubular lumen and a few inflammatory infiltration in the interstitial could be observed in the group of IAP= 5cmH₂O (Figures 2B and 3B). As for the IAP= 10cmH₂O, significant constrictive renal tubular lumen with a lot inflammatory infiltration in the renal interstitial in both group, as well as cellular swelling in model group, were detected (Figures 2C and 3C). Besides, the formed casts and hyperemia in the renal interstitial in two groups and the edema of renal tubular epithelial cells in model group were the characteristics of IAP= 20cmH_oO (Figures 2D and 3D).

Discussion

HRS is one of the most advanced stages of complications in patients with cirrhosis. The hallmark of HRS is intense renal vasoconstriction at the early time point [1-3]. It could be deteriorating with the aggravation of liver disease [2]. The definite mechanism of HRS is still unknown now. Potential pathways involved in the pathology of HRS are as following: 1. the vasodilatation of peripheral arterial with hyperdynamic circulation and subsequent renal vasoconstriction; 2. the activation of the renal sympathetic nervous system; 3. the cardiac dysfunction leading to the renal hypoperfusion; 4. the action of cvtokines and vasoactive mediators on the renal and other vascular beds [3-8].

The increasing resistance of blood flow through the cirrhotic liver and the vasodilation of the spleen circulation lead to the blood accumulation in splenic blood pooling. Vasodilator factors are further induced due to the decreased circulating volume [4, 5]. Then, the low effective circulating volume unloads the pressure baroreceptors in the carotid body and aortic arch with subsequent compensatory activation of sympathetic nervous system, rennin angiotensin aldosterone system and non-osmotic release of vasopressin. It results in a hyperdynamic circulation with increased cardiac output, decreased systemic vascular resistance, hypotension, and renal vasoconstriction. Further splanchnic vasodilation will occur with the progress of cirrhosis [1-3]. Although this hypothesis provides a rational explanation of the hemodynamic changes in cirrhosis and HRS, it has not been validated in human studies. Besides, factors, such as the vasoactive agents affecting both the systemic and renal circulation, are operative in HRS and involve in the regulation of intrarenal hemodynamics and glomerular filtration rate [6-8].

In clinical practice, IAP could be raised due to the increasing ascites in patients with cirrhosis. To a certain extent, oliguria would suddenly appear and the elevated BUN and SCr could be detected. In our study, BUN and SCr levels were raised both in the control and model group of IAP= 10 and 20cmH₂O with statistical significance. However, there were no significant differences of BUN and SCr with the same IAP in both groups. Accordingly, we concluded that IAH was the significant pathological mechanism and an independent risk factor in the occurrence and development of HRS.

IAH occurs over a wide range of persistent IAP with large variability in the manner of clinical manifestation, the lack of standardized definitions has hampered efforts to study this problem. In 2006, the world society for Abdominal Compartment Syndrome (ACS) published consensus definitions of IAH/ACS based on the current evidence and expert opinions. Accordingly, IAH was defined as sustained or repeated

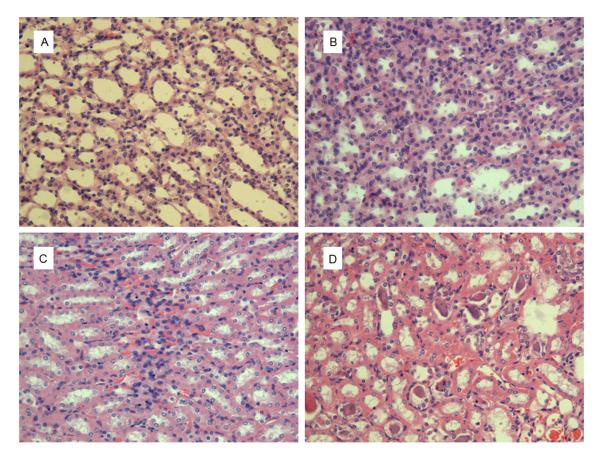

Figure 2. Renal pathologic changes of control group, (hematoxylin-eosin stain), $\times 200$. A: IAP= 0cmH₂O, the normal renal tubular epithelial cells and lumen; B: IAP= 5cmH₂O, the constrictive renal tubular lumen with a few inflammatory infiltration in the renal interstitial; C: IAP= 10cmH₂O, the constrictive renal tubular lumen with a lot inflammatory infiltration in the renal interstitial; D: IAP= 20cmH₂O, the constrictive renal tubular lumen, the formed casts and hyperemia in the interstitial.

pathologic elevation of IAP≥ 12mmHg. Sustained elevation of IAP> 20mmHg accompanying new organ dysfunction, such as cardiovascular, respiratory and renal systems, was defined as ACS [9-12].

In recent years, both IAH and ACS are increasingly associated with morbidity and mortality in critical patients [13, 14]. Therefore, elevated IAP plays a more significant role in the development of multiple system organ failure and is regarded as an independent predictor of mortality [15, 16]. Several mechanisms were proposed as the etiologies of renal dysfunction or failure induced by IAH/ACS. Renal blood flow was demonstrated to preferentially diminish in comparison to that of celiac or superior mesenteric artery when IAP persistently increases [17]. Moreover, renal vein pressure and renal vascular resistance are significantly elevated. All of these changes shunt blood away from the

renal cortex and functional glomeruli, which leads to impaired glomerular and tubular function and significant urinary output reduction [18, 19]. Recent studies suggested that the compression of renal vein was vital in the development of renal dysfunction [19, 20]. Parenchymal compression and "renal compartment syndrome" may result in renal ischemia and subsequent failure [21, 22]. In addition, factors, such as reduction of cardiac output and elevated levels of catecholamines, renin, angiotensin and inflammatory cytokines, may lead to further renal dysfunction as IAP approaches the range of ACS [23]. Diuretics, albumin or other treatments are often insensitive or ineffective to the recovery of renal function in the cirrhotic patients with ascites. However, it could be improved after the extraction of ascites. Early abdominal decompression, rather than late, is gaining more popularity with better outcomes. From the results of our

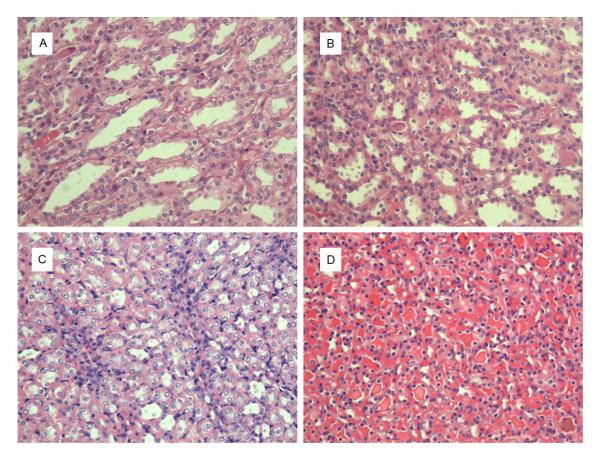

Figure 3. Renal pathologic changes of model group, (hematoxylin-eosin stain), $\times 200$. A: IAP= 0cmH₂O, the normal renal tubular epithelial cells and lumen; B: IAP= 5cmH₂O, the constrictive renal tubular lumen with a few inflammatory infiltration in the renal interstitial; C: IAP= 10cmH₂O, the renal cellular swelling, significant constrictive renal tubular lumen with a lot inflammatory infiltration in the renal interstitial; D: IAP= 20cmH₂O, the edema of renal tubular epithelial cells, the constrictive renal tubular lumen, the formed casts and hyperemia in the interstitial.

study, we can also conclude that IAH is a significant pathological mechanism and an independent risk factor of HRS.

Acknowledgements

This study was supported by the National Natural Science Foundation of China (81070343); National Natural Science Foundation of China (81370559); Shanghai Science and Technology Innovation Action Plan (12431901002).

Disclosure of conflict of interest

None.

Abbreviations

ACS, abdominal compartment syndrome; BUN, blood urea nitrogen; HRS, hepatorenal syndrome; IAH, intra-abdominal hypertension; IAP, intra-abdominal pressure; SCr, serum creatinine.

Address correspondence to: Dr. Changqing Yang, Division of Gastroenterology and Hepatology, Tongji Hospital, Tongji University School of Medicine, Shanghai 200065, China. Tel: +86-21-66111076; Fax: +86-21-66111604; E-mail: cqyang@tongji.edu. cn

References

- [1] Schrier RW, Arroyo V, Bernardi M, Epstein M, Henriksen JH and Rodés J. Peripheral arterial vasodilation hypothesis: a proposal for the initiation of renal sodium and water retention in cirrosis. Hepatology 1988; 8: 1151-1157.
- [2] Platt JF, Illis JH, Rubin JM, Merion RM and Lucey MR. Renal duplex Doppler ultrasonography: A noninvasive predictor of kidney dysfunction and hepatorenal failure in liver disease. Hepatology 1994; 20: 362-369.

- [3] Wadei HM, Mai ML, Ahsan N and Gonwa TA. Hepatorenal syndrome: pathophysiology and management. Clin J Am Soc Nephrol 2006; 1: 1066-1079.
- [4] Flint A. Clinical report on hydro-peritoneum, based on analysis of forty-six cases. Am J Med Sci 1963; 45: 306-339.
- [5] Hecker R and Sherlock S. Electrolyte and circulatory changes in terminal liver failure. Lancet 1956; 271: 1121-1125.
- [6] Ring-Larsen H. Renal blood flow in cirrhosis: Relaion to systemic and portal haemodynamics and liver function. Scand J Clin Lab Invest 1977; 37: 635-642.
- [7] Dagher L and Moore K. The hepatorenal syndrome. Gut 2001; 49: 739-737.
- [8] Moore K. Endothelin and vascular function in liver disease. Gut 2004; 53: 159-161.
- [9] Malbrain ML, Cheatham ML, Kirkpatrick A, Sugrue M, Parr M, De Waele J, Balogh Z, Leppäniemi A, Olvera C, Ivatury R, D'Amours S, Wendon J, Hillman K, Johansson K, Kolkman K and Wilmer A. Results from the International Conference of Experts on Intra-abdominal Hypertension and Abdominal Compartment Syndrome. I. Definitions. Intensive Care Med 2006; 32: 1722-1732.
- [10] Burch JM, Moore EE, moore FA and Franciose R. The abdominal compartment syndrome. Surg Clin N Amer 1996; 76: 833-842.
- [11] Nathens AB, Brenneman FD and Boulanger BR. The abdominal compartment syndrome. Can J Surg 1997; 40: 254-258.
- [12] Latenser BA, Kowal-Vern A, Kimball D, Chakrin A and Dujovny N. A pilot study comparing percutaneous decompression with decompressive laparotomy for acute abdominal compartment syndrome in thermal injury. J Burn Care Rehabil 2002; 23: 190-195.
- [13] Ball CG, Kirkpatrick AW and Mcbeth P. The secondary abdominal compartment syndrome: it is time. Can J Surg 2008; 51: 399-405.
- [14] Daugherty EL, Hongyan L, Taichman D, Hansen-Flaschen J and Fuchs BD. Abdominal compartment syndrome is common in medical intensive care unit patients receiving largevolume resuscitation. J Intensive Care Med 2007; 22: 294-299.

- [15] Ivatury RR, Porter JM, Simon RJ, Islam S, John R and Stahl WM. Intra-abdominal hypertension after life-threatening penetrating abdominal trauma: prophylaxis, incidence, and clinical relevance to gastric mucosal pH and abdominal compartment syndrome. J Trauma 1998; 44: 1016-1021.
- [16] Schein M and Ivatury R. Intra-abdominal hypertension and the abdominal compartment syndrome. Br J Surg 1998; 85: 1027-1028.
- [17] Barnes GE, Laine GA, Giam PY, Smith EE and Granger HJ. Cardiovascular responses to elevation of intra-abdominal hydrostatic pressure. Am J Physiol 1985; 248: R208-R213.
- [18] Harman PK, Kron IL, Mclachlan HD, Freedlender AE and Nolan SP. Elevated intraabdominal pressure and renal function. Ann Surg 1982; 196: 594-597.
- [19] Bloomfield GL, Blocher CR, Fakhry IF, Sica DA and Sugerman HJ. Elevated intra-abdominal pressure increases plasma rennin activity and aldosterone levels. J Trauma 1997; 42: 997-1004.
- [20] Richards WO, Scovill W, Shin B and Reed W. Acute renal failure associated with increased intra-abdominal pressure. Ann Surg 1983; 197: 183-187.
- [21] Watson RA and Howdieshell TR. Abdominal compartment syndrome. South Med J 1988; 91: 326-332.
- [22] Stone HH and Fulenwider JT. Renal decapsulation in the prevention of post-ischemic oliguria. Ann Surg 1977; 186: 343-355.
- [23] Mikami O, Fujise K, Matsumoto S, Shingu K, Ashida M and Matsuda T. High intra-abdominal pressure increases plasma catecholamine concentrations during pneumoperitoneum for laparoscopic procedures. Arch Surg 1998; 133: 39-43.